A Growing Conjunctival Pigmentation – Videodermoscopy of Conjunctival Melanoma

Lorenzo Maltoni^{1,2}, Carlotta Baraldi^{1,2}, Matilde Roda³, Arianna Grendele^{1,3}, Emi Dika^{1,2}, Sabina Vaccari^{1,2}

- 1 Oncologic Dermatology Unit, IRCCS Azienda Ospedaliero Universitaria di Bologna, Bologna, Italy
- 2 Department of Medical and Surgical Sciences, Alma Mater, University of Bologna, Bologna, Italy
- 3 Ophthalmolgy Unit, S.Orsola-Malpighi University Hospital, University of Bologna, Bologna, Italy

Citation: Maltoni L, Baraldi C, Roda M, Grendele A, Dika E, Vaccari S. A Growing Conjunctival Pigmentation – Videodermoscopy of Conjunctival Melanoma. *Dermatol Pract Concept.* 2024;14(1):e2024091. DOI: https://doi.org/10.5826/dpc.1401a91

Accepted: August 31, 2023; Published: January 2024

Copyright: ©2024 Maltoni et al. This is an open-access article distributed under the terms of the Creative Commons Attribution-NonCommercial License (BY-NC-4.0), https://creativecommons.org/licenses/by-nc/4.0/, which permits unrestricted noncommercial use, distribution, and reproduction in any medium, provided the original authors and source are credited.

Funding: None.

Competing Interests: None.

Authorship: All authors have contributed significantly to this publication.

Corresponding Author: Lorenzo Maltoni, MD, Dermatology, Sant'Orsola-Malpighi Hospital, Via Massarenti 1, 40138 Bologna, Italy. Phone: +39-0512144838 E-mail: lorenzo.maltoni2@studio.unibo.it

Case Presentation

A 60-year-old man was referred to our clinic with a history of a progressively enlarging pigmented lesion on the conjunctiva of the left eye for over 8 years. The pigmentation was unevenly distributed and affected both the paralimbal and the temporal bulbar conjunctiva (Figure 1A). The lesion was completely asymptomatic, and it did not impact the visual capacity. The patient had no significant past medical history and denied any localized trauma or infection. We decided to perform a videodermoscopy of the lesion which findings reveals a predominantly dark brown structureless pattern with a touch of grayish-white veil, peripheral spots, and intralesional vessels exhibiting heteromorphic features (Figure 1, B and C).

The lesion was successfully excised by removal of the affected conjunctiva and reconstruction using amniotic

membrane flaps, followed by adjuvant therapy with cycles of topical mitomycin. Histological examination confirmed the diagnosis of conjunctival melanoma infiltrating the subepithelial connective tissue with radial extension of intraconjunctival proliferation, 1.45 mm thick (pT1b). The patient visual function was fully preserved.

Teaching Point

Conjunctival melanoma is a rare but extremely life-threatening malignancy neoplasm with associated mortality of up to 30% [1]. Mandatory is the recognition and evaluation of pigmented conjunctival lesions, especially in patients with a history of progressive growth. Videodermoscopy can aid in identifying characteristic features such as a predominantly structureless pattern, grey-white veil, and polymorphic vessels [2].

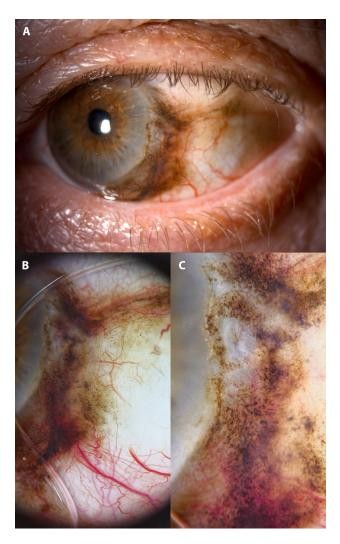

Figure 1. (A) Black-brown pigmentation with uneven distribution involving paralimbal and the temporal bulbar conjunctiva of the left eye. (B,C) Videodermoscopy findings. Predominantly dark brown structureless pattern with a touch of grayish-white veil, peripheral speckling, afferent and intralesional vessels exhibiting heteromorphic features. (B) 20X; (C) 40X.

References

- SKaštelan S, Gverović Antunica A, Beketić Orešković L, Salopek Rabatić J, Kasun B, Bakija I. Conjunctival Melanoma - Epidemiological Trends and Features. *Pathol Oncol Res.* 2018;24(4): 787-796. DOI: 10.1007/s12253-018-0419-3. PMID: 29802540.
- Cinotti E, La Rocca A, Labeille B, et al. Dermoscopy for the Diagnosis of Conjunctival Lesions. *Dermatol Clin.* 2018;36(4): 439-449. DOI: 10.1016/j.det.2018.05.011. PMID: 30201153.