Review

Cephalalgia



Recurrent Painful Ophthalmoplegic Neuropathy: A case report with atypical features and a review of the literature

Cephalalgia 2023, Vol. 43(1) 1–10 © The Author(s) 2023 Article reuse guidelines: sagepub.com/journals-permissions DOI: 10.1177/03331024221133386 journals.sagepub.com/home/cep



Alessandro Furia¹, Rocco Liguori^{1,2} and Vincenzo Donadio¹

Abstract

Introduction: Recurrent Painful Ophthalmoplegic Neuropathy, previously known as Ophthalmoplegic Migraine, is a poorly characterized disorder mainly because there are few cases described. We report a new case of Recurrent Painful Ophthalmoplegic Neuropathy and a review of the literature to contribute to increasing the knowledge of the clinical features of this disorder.

Case report and review of literature: A 45-year-old woman presented with adult-onset recurrent attacks of abducens and oculomotor palsy associated with diplopia followed by headache. Most notably, pain always presented many days after oculomotor impairment, a feature never described in the literature. A diagnosis of possible Recurrent Painful Ophthalmoplegic Neuropathy was made after excluding other possible mimicking disorders. Symptoms usually resolved gradually with corticosteroid therapy, albeit without a clear-cut benefit.

Clinical data collected from 1989 to 2022 showed that adult onset in Recurrent Painful Ophthalmoplegic Neuropathy is not uncommon. While III cranial nerve palsy is typical, VI and IV nerve palsy have also been described.

Pathophysiology and diagnosis: Several hypotheses have been proposed, including nerve compression, ischemia or inflammation/demyelination, but none has been completely accepted.

Diagnosis remains of exclusion; magnetic resonance imaging and blood exams are key in differential diagnosis.

Conclusions: Our case gives us the possibility to expand the clinical features of Recurrent Painful Ophthalmoplegic Neuropathy, also contributing to updating the pathophysiological hypotheses.

Keywords

Recurrent Painful Ophthalmoplegic Neuropathy, ophthalmoplegic migraine, headache, facial pain, migraine

Date received: 18 July 2022; revised: 16 September 2022; accepted: 20 September 2022

Introduction

Recurrent Painful Ophthalmoplegic Neuropathy (RPON), previously known as Ophthalmoplegic Migraine (OM), is a rare disease characterized by unilateral headache attacks associated with ocular cranial nerve palsy.

Since Charcot's first formal description at the end of the 19th century, the advent of MRI provided significant insight into RPON; nonetheless, consensus concerning its pathophysiology, clinical characterization and optimal treatment strategies is still lacking, mainly because of the paucity of cases described.

The description of a new case gives us the opportunity to review the clinical features of RPON described in the scientific literature, which could be relevant to update the current pathophysiological hypotheses, also providing new insight into the appropriate treatment and prognosis of this rare and insufficiently known disease.

¹IRCCS Istituto delle Scienze Neurologiche di Bologna, UOC Clinica Neurologica, Bologna, Italy

²Dipartimento di Scienze Biomediche e Neuromotorie, Università di Bologna, Italia

Corresponding author:

Alessandro Furia, IRCCS Istituto delle Scienze Neurologiche di Bologna, Italy Via Altura 3, 40139, Bologna, Italy. Email: alessandro.furia2@studio.unibo.it

Creative Commons Non Commercial CC BY-NC: This article is distributed under the terms of the Creative Commons Attribution-NonCommercial 4.0 License (http://www.creativecommons.org/licenses/by-nc/4.0/) which permits non-commercial use, reproduction and distribution of the work without further permission provided the original work is attributed as specified on the SAGE and Open Access pages (https://us. sagepub.com/en-us/nam/open-access-at-sage).

Our case

A graphic summary of this case is presented in Figure 1.

Our patient is a 45-year-old Italian woman who presented to our Clinic due to several episodes of diplopia associated with headache, nausea and vomiting.

Review of her medical history revealed gestational diabetes and breast cancer at 42 years of age, treated with quadrantectomy and subsequent radiotherapy; other than that, no chronic illness was found. The patient did not take nor was currently taking any medication chronically. Family history was negative for headache or neurological disorders in general.

She presented with a first episode of diplopia at 41 years of age, in the horizontal left and upward gaze. The patient was treated with prednisone 25 mg/ day, starting seven days from the onset of diplopia, with reported resolution after several weeks.

Two years later, she presented with a new episode of diplopia with the same clinical characteristics, thus she immediately started treatment with prednisone 25 mg/ daily, with benefit. However, 10 days later (upon tapering corticosteroid treatment), she presented with severe left retro-orbital pain, thus leading to corticosteroid reinstitution. The pain presented with a constant, stabbing quality and was associated with nausea and fatigue, partially responding to ibuprofen. No photoor phonophobia were reported.

Angio-MRI and contrast enhancement brain MRI were performed, which were negative.

Pain improved but did not remit. Two months later, due to the reappearance of diplopia in the absence of corticosteroid therapy, the patient was admitted to an internal medicine ward, starting high-dose prednisone (80 mg iv) in the emergency room and 25 mg/day upon admission to the ward. During her stay, a rheumatological evaluation excluded giant cell arteritis, while a neurological one reported mild left abducens and trochlear nerve palsy. A lumbar puncture was then performed and cerebrospinal fluid (CSF) analysis, expanded to include oligoclonal bands, PCR for viruses, and cytological examination were negative. Autoimmune blood test screening showed positivity to ANAs (1:160 with nucleolar pattern). An ophthalmologic evaluation, comprising campimetry, was negative.

Corticosteroid therapy was subsequently tapered, with gradual resolution of both diplopia and headache in several weeks.

At 44 years of age, the patient presented with a new attack of diplopia, during which she came to the attention of our Clinic. Neurological examination confirmed diplopia in the horizontal left gaze. Physical examination was negative for other signs.

She was still treated with a corticosteroid cycle starting with prednisone 25 mg/day, with subsequent headache associated with nausea and fatigue during tapering. Similarly to the other episodes, diplopia reoccurred during tapering, prompting a new cycle with prednisone 25 mg/day which led to diplopia resolution but persistence of pain.

A brain MRI with focus on the cavernous sinus was repeated in order to exclude a diagnosis of Tolosa-Hunt syndrome, turning out negative, after which the patient was evaluated in our Clinic.

Blood exams, comprising full blood count, coagulation panels, glucose, sodium and potassium, liver and

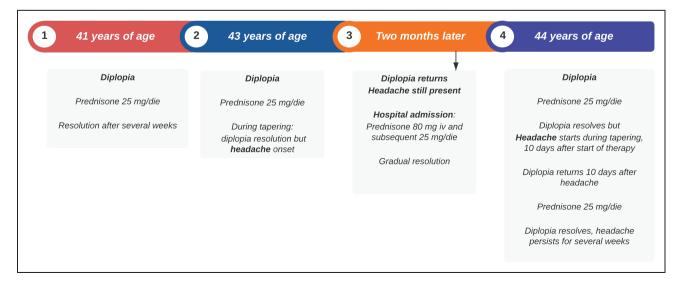

Figure 1. Time course of the symptoms complained of by our patient.

kidney function tests, total proteins, creatine phosphokinase (CPK), anti-ganglioside and onco-neural (anti-NMDAR, LGI1, CASPR2, DPPX, GABAB) antibodies only revealed a minimal positivity to anti-GD1b antibodies. CSF analysis, comprising the same exams as the former one, was repeated, still proving negative.

Pain partially responded to indomethacin; therapy with pregabalin (up to 150 mg/day) was proposed, but the patient refused because she had been free from attacks up to June 2022.

Described cases

Given its rarity, incidence of RPON is problematic to assess. In 1990, Hansen et al. (1) estimated it to be 0.7 cases per million inhabitants in Copenhagen County, but more recent studies to confirm this in other regions of the world have not been attempted.

Several works have tried to delineate a clinical picture of RPON: starting from the findings of two reviews from Gelfand et al. and Liu et al. (2,3), which stand out as the ones comprising the highest number of cases, we expanded the list by including cases described from 2020 to May 2022 (2–75): descriptive statistics and clinical features are provided in Table 1.

From current data, RPON appears to be a childhood or adolescence-onset entity, primarily affecting female patients. Headache shows migrainous qualities in the majority of cases; ophthalmoplegia strikingly affects the third cranial nerve, followed by the sixth; trochlear nerve involvement is seldom found in about half of cases associated with involvement of other nerves. More than half of cases show contrast enhancement consistent with the neuropathy. Corticosteroid therapy appears to be at least beneficial in most cases; persistence of cranial nerve involvement after the headache has subsided is not uncommon, sometimes only affecting pupil function.

In 2009, Lal et al. (76) published a case series of 62 patients, which showed significant differences in clinical presentation when compared to the majority of cases described by other authors. Most patients presented with adult onset and had abducens nerve involvement; most strikingly, neuroimaging was negative in all of them. Corticosteroid therapy was found to be beneficial.

These findings have led to propose that the entity described in this study is either a different disease or a subtype of RPON, as discussed for instance by Chakravarty et al. (58).

On a similar note, in order to explain the difference in contrast-enhancing and non-enhancing cases, Friedman (77) proposed dividing OM in primary or secondary entities according to contrast enhancement, on the hypothesis that absence of enhancement points to migraine while the contrary to neuropathy. This attempt has not been fully accepted as of now (58).

In their review, Liu et al. proposed incorporating contrast enhancement in MRI as a non-mandatory diagnostic criterion, as well as nerve distortion as observed in imaging (3).

Classification history and pathophysiology

During the 19th century, cases of recurrent oculomotor nerve palsy associated with headache were reported and attributed to various causes, such as nerve thickening due to neurosyphilis (2,78,79). A first formal definition was provided by Charcot in his 1890 study (80), referring to the entity as "migraine ophthalmoplegique".

Since these preliminary descriptions, reports focused on providing a possible pathophysiological explanation to OM. While several hypotheses emerged, the common unifying mechanism was compression of the oculomotor nerves due to different mechanisms, including for instance aneurysmatic compression or pituitary edema (81–83).

In 1960, Walsh and O'Doherty postulated a compressive mechanism of disease in their case review, which employed arteriography (84): it was proposed that dilation of the internal carotid, basilar or posterior cerebral arteries compresses the oculomotor nerves during attacks. This hypothesis tried to link the migrainous aspect of OM to the ophthalmoplegic symptomatology. Also, this work attempted to distinguish primary cases from secondary forms due, for example, to lesions affecting cranial nerves, as reflected in the diagnostic criteria proposed by the authors, which would proceed to become the most accepted ones.

The compression hypothesis remained prevalent until 1980, when Vijayan reviewed the existing literature and provided evidence confronting it (85). First, arteriography was not positive in all cases; second, up to 67% of the reviewed patients did not present with significant pupillary abnormalities, which would be expected from extrinsic compression of the oculomotor nerve. Following instead the case of diabetic neuropathy, in which pupils are often spared due to the anatomical arrangement of parasympathetic fibers, the author then proposed an ischemic mechanism for OM, in which migraine-associated arterial swelling leads to delayed nerve ischemia and ophthalmoparesis.

The ischemic hypothesis was further corroborated by the finding of reversible thalamic ischemia ipsilateral to symptomatology in 2 OM patients by Shin et al. (6); nonetheless, it must be noted that the compression hypothesis has not been completely abandoned, as neurovascular conflict was detected in several, even recent, cases (85–86).

Table I. Clinical feature	es of cases fro	Clinical features of cases from references 2–72.	72.					
								Persistence
Study	Number of patients	Sex	Age at onset (years)	Migrainous headache?	Cranial nerve affected	Side	MRI enhancement?	of nerve involvement
Gelfand (2012)	84	53 F, 31 M	ω	26 yes, 12 not, 46 not known	65 III, I IV, 13 VI, 5 multiole	32 left, 36 right, I bilateral, I5 nor known	38/50 III nerve thickening, 39/57 mort	19/84 yes, 16/84 no, 49/84 nor known
							enhancement	
Rocha (2012)	_	Σ	5	Not known	=	Right	Yes	No
Kobayashi (2017)	_	ш	32	Yes	≡	Right	Yes	Yes (pupil)
Wang (2014)	_	Σ	61	Yes	≡	Right	No	No
Doran (2004)	_	ш	6	No	≡	Left	Yes	No
Arasho (2009)	_	Σ	15	Yes	≡	Left	Not known	Yes (pupil)
Stidham (2000)	_	ш	e	No	≡	Right	No	No
Lee (2002)	_	ш	32	Yes	►	Right	Yes	No
van der Dussen (2004)	_	Σ	19	Yes	III, I<	Right	Yes	No
Celebisoy (2005)	_	щ	41	Yes	⊳	Left	No	No
Celebisoy (2005)	_	щ	14	Yes	∠	Right	No	No
O'Sullivan (2006)	_	ш	childhood	No	≡	Right	No	No
Manzouri (2007)	_	щ	36	No	Z	Left	No	No
Manzouri (2007)	_	ш	adulthood	Yes	Z	Right	No	No
Lavin (2009)	_	щ	33	Yes	Z	Left	Yes	Yes
Pareja (2010)	_	щ	35	No	≡	Left	Yes	No
Pareja (2010)	_	ш	28	No	≡	Right	Yes	No
Bek (2009)	_	Σ	8	Yes	≡	Right	Yes	Yes
Miglio (2010)	_	Σ	8	Yes	≡	Right	Yes	Yes
Riadh (2010)	_	ш	0.75	Yes	≡	Left	No	Yes
Tocco (2011)	_	ш	33	Yes	≡	Right	No	No
Lyerly (2011)	_	щ	e	Yes	≡	Right	Yes	Yes
Patro (2011)	_	Σ	14	Yes	≡	Left	Yes	No
Margari (2012)	_	Σ	7	Yes	III, <i< td=""><td>Right</td><td>No</td><td>No</td></i<>	Right	No	No
Margari (2012)	_	Σ	8	Yes	≡	Left	No	Yes
Maggioni (2012)	_	ш	8	Yes	≥	Left	No	No
Sobreira (2013)	_	ш	6	Yes	≡	Right	No	Not known
Sharma (2013)	_	Σ	23	Yes	III, VI	Left	No	No
Pacheva (2013)	_	Σ	6	Yes	≡	Left	No	No
Shetty (2013)	_	щ	25	Yes	≡	Left	No	No
Ghosh (2015)	_	Σ	1.5	Yes	≡	Right	Yes	No
Ramakrishnan (2015)	_	ш	30	Yes	≡	Bilateral	No	No
Takizawa (2016)	_	ш	20	Not known	≡	Right	Yes	No
Huang (2017)	_	ш	19	Yes	<, <	Right	No	No
Okura (2017)	_	Σ	6	Yes	≡	Right	Yes	Yes
								(continued)

	Number of		Δπο 21	Microiocus	Cranical reards		IAM	Persistence of nerve
Study	patients	Sex	Age al onset (years)	ringramous headache?	or allial riter ve affected	Side	enhancement?	or rier ve involvement
Tripathi (2017)	-	<u>ц</u>	33	Yes	>	Left	Yes	Yes
Qureshi (2017)	_	ш	53	Yes	=	Right	Yes	Not known
Hurd (2018)	_	Σ	4	Yes	=	Left	Yes	Yes
Zamproni (2019)	_	ш	21	No	×	Right	٩	No
Sharifi (2019)	_	Σ	15	No	=	Right	Yes	No
Sharifi (2019)	_	Σ	=	Yes	=	Left	Yes	No
Roy (2011)	_	щ	7	Yes	=	Bilateral	No	No
Lulla (2019)	_	Σ	6	Not known	III, I∕	Left	Yes	Yes
Yan (2020)	_	Σ	24	Yes	=	Left	Yes	Yes (pupil)
Takemoto (2020)	_	ш	2	Yes	=	Left	Yes	No (after beta
								blocker)
Yoganathan (2022)	_	Σ	4	Yes	=	Left	Yes	No
Devos (2021)	_	ш	12	Yes	=	Right	Yes	Yes
Devos (2021)	_	ш	26	No	=	Left	Yes	No
Nandana (2021)	_	Σ	40	Yes	=	Right	Yes	No
Kekatpure (2022)	_	Σ	10	Yes	=	Right	Yes	No
Bui (2022)	_	Σ	с	Yes	=	Left	Yes	No
Bui (2022)	_	Σ	7	Not known	=	Left	Yes	No
Liu (2020)	_	ш	13	Yes	=	Right	Yes	No
Liu (2020)	_	Σ	6	Yes	=	Right	٩	No
Liu (2020)	_	Σ	=	Yes	=	Left	No	No
Liu (2020)	_	щ	19	Yes	=	Left	No	No
Liu (2020)	_	ш	20	Yes	×	Left	No	Not known
Total	140	84/140 female		69/90 migrainous	106/140 III,	64/125 R,	70/107	35/88 persistent
					22/140 VI,	58/125 L,		deficits
					2/140 IV, 10/140 multiple	3/125 bilateral		
Percentage		60.00%		77,80%	75.7% III.	51.2% R.	65.47%	39.77%
0900000					IE 7% VI	46.4%		
					17 / 10/ 10/ 10/ 10/ 10/ 10/ 10/ 10/ 10/ 1	7.4% hilateral		
					multiple	2.1/0 DIIALCI AI		
Median (range) Particular cases			14 (0.75–61)					
Kim (2020)	l (multiple attacks)	ш	30	Yes (2/6 attacks)	III R (2/6), VI R, VI L, IV R	R (5/6)	Y (2/6)	z
Chakravarty (2012)	I8 patients	13 F, 5 M	Mean 37 (27–51)	(14 VI, 4 III	Not known	z	2 patients relapsed

In 1988, the First International Classification of Headache Disorders (ICHD-1) was published, comprising OM as part of the migraine spectrum, even though the criteria did not specifically require headache with migrainous qualities (87).

A significant step forward was accomplished with the introduction of MRI, when Mark et al. first described reversible contrast enhancement and thickening of the affected nerves (88). This led to a third pathogenetic hypothesis, supported by the work of Lance and Zagami (15), according to which OM is caused by episodes of nerve demyelination due to different possible causes, such as inflammation or post-viral reaction. However, CSF in OM is typically unaltered and, except for an isolated case report associating cytomegalovirus immunoglobulin G (CMV IgG) to the disease (86), no particular associations with infections were ever demonstrated.

Nonetheless, a paradigm shift was occurring in which OM appeared as a neuropathy rather than a migraine: this was reflected in the second edition of ICHD, in which the disease, while retaining its original name, was moved to the cranial neuralgias and central causes of facial pain section (90). Curiously, criteria now required the headache to be migraine-like.

As already outlined in several reviews (2,89), the current debate focuses on whether RPON should retain an association with migraine or be definitely considered as a neuropathy. While current evidence points more to a neuropathic mechanism, a relationship to migraine cannot be completely excluded in several patients (89), as will be shown below.

In 2018, the third edition of ICHD changed the name of OM to RPON in order to reflect this view (91). Our case is significant as diplopia always preceded headache by a significant number of days, an instance which has never been described in the literature. Nonetheless, formal criteria for the diagnosis of RPON are respected; extensive testing, in particular repeated magnetic resonance imaging, has excluded other mimicking entities such as Tolosa-Hunt Syndrome, which, differently from RPON, strictly requires headache to precede oculomotor paresis in its diagnostic criteria as defined by the ICHD-3 (91).

Furthermore, we believe that the absence of any inflammatory or immune alteration in our case, save for the slight positivity to anti-GD1b antibodies (not deemed to be significant due to scarce specificity), is an element speaking against the inflammatory/demyelinating hypothesis of RPON.

Differential diagnosis

In suspected RPON, the first diagnostic question to address, especially in adult-onset cases, is ruling out a

mimicking lesion. From a review of the literature it emerges that schwannomas are the most commonly implicated masses (92–96), followed by venous angiomas and hamartomas. Concerning the latter, Akimoto et al. proposed in their work that hamartomas may cause RPON through trigeminovascular-mediated vasodilation and subsequent nerve strangulation (97).

Being a rare entity, RPON can be easily mistaken for other, more common causes of painful ophthalmoplegia.

Moving from neoplastic etiologies, disorders causing painful ophthalmoplegia constitute a vast group with different causes, comprising inflammatory, vascular, infectious, and traumatic ones, as highlighted in Gladstone's review (98). Among the various disorders, Tolosa-Hunt syndrome (THS), in which granulomatous inflammation of the cavernous sinus leads to corticosteroid-responsive painful ophthalmoplegia, stands out as a mimicker of RPON (99,100), especially in the rarest cases where MRI does not show typical features of THS.

In summary, diagnosis of RPON requires exclusion of other more common disorders: this can be achieved by laboratory testing on blood and CSF, ruling out inflammatory and infectious diseases, and neuroimaging with MRI excluding lesional, vascular or traumatic causes.

Interestingly, a work by Maggioni et al. suggested that electroencephalographic abnormalities are present during RPON attacks, even resembling patterns compatible with migraine with aura or complicated migraine attacks (44): this would not only be useful for diagnostic purposes but would also constitute evidence in favor of a migrainous nature of the disease.

Treatment and prognosis

Optimal treatment of RPON has not been elucidated: given its possible inflammatory etiopathogenesis, corticosteroids have been the most employed strategy, as outlined in literature reviews (2,3). Such treatment appears to benefit a consistent proportion of patients: however, given the scarcity of cases, blinded trials have not been devised.

Several other lines of treatment have been tried, including indomethacin in two patients (40), pregabalin after corticosteroid failure in one patient (57) and betablockers (67).

Concerning prognosis, ophthalmoplegia is typically reversible; however, persistent neurological signs were found in a small but significant proportion of patients (19,22). Treatment with botulinum toxin has been proposed to correct eye misalignment in these cases (101).

Conclusions

RPON is a disorder whose characterization is far from exhaustive. This is due to the rarity and likely the difficulty of recognizing and reporting cases. Even existing case reviews may sometimes lack details which would help better characterize this entity.

A main point of discussion is whether migraine should be associated with RPON: while accumulating evidence leans toward a neuropathic disorder, the significant percentage of patients presenting with migrainous headache cannot be overlooked. While MRI often shows alterations, the fact that not all patients present with contrast enhancement is another perplexing piece of the puzzle.

It might be possible that RPON might actually be OM, as first thought; still, it cannot be excluded that several different entities with different pathophysiology are mistaken as a single, unified disorder. Clinical characteristics of our case may contribute to expanding the clinical phenotype of this rare disorder suggesting a neuropathic etiopathogenesis.

Clinical implications

- Recurrent Painful Ophthalmoplegic Neuropathy is a poorly understood disorder, whose pathophysiology still remains elusive
- We provide a case report with atypical features (adult onset, diplopia preceding headache) in which diagnosis has been made by exclusion
- More "atypical" cases might have been missed in the past
- While case reports are helpful in rare disorders such as RPON, they are probably not ideal in defining their characteristics.

Acknowledgements

The Authors wish to thank Cecilia Baroncini for her help in revising and providing corrections to the manuscript.

Ethical approval and patient consent

The patient provided written consent for publication of her case report.

Declaration of conflicting interests

The authors declared no potential conflicts of interest with respect to the research, authorship, and/or publication of this article.

ORCID iD

Alessandro Furia D https://orcid.org/0000-0002-7385-2744

References

- Hansen SL, Borelli-Møller L, Strange P, et al. Ophthalmoplegic migraine: diagnostic criteria, incidence of hospitalization and possible etiology. *Acta Neurol Scand* 1990; 81: 54–60.
- Gelfand AA, Gelfand JM, Prabakhar P, et al. Ophthalmoplegic "migraine" or recurrent ophthalmoplegic cranial neuropathy: new cases and a systematic review. *J Child Neurol* 2012; 27: 759–66.
- Liu Y, Wang M, Bian X, et al. Proposed modified diagnostic criteria for recurrent painful ophthalmoplegic neuropathy: Five case reports and literature review. *Cephalalgia* 2020; 40: 1657–1670.
- 4. McMillan HJ, Keene DL, Jacob P, et al. Ophthalmoplegic migraine: inflammatory neuropathy

with secondary migraine? *Can J Neurol Sci* 2007; 34: 349–55.

- Bharucha DX, Campbell TB, Valencia I, et al. MRI findings in pediatric ophthalmoplegic migraine: a case report and literature review. *Pediatr Neurol* 2007; 37: 59–63.
- Shin DJ, Kim JH and Kang SS. Ophthalmoplegic migraine with reversible thalamic ischemia shown by brain SPECT. *Headache* 2002; 42: 132–135.
- Verhagen WI, Prick MJ and van Dijk Azn R. Onset of ophthalmoplegic migraine with abducens palsy at middle age? *Headache* 2003; 43: 798–800.
- Carlow TJ. Oculomotor ophthalmoplegic migraine: is it really migraine? J Neuroophthalmol 2002; 22: 215–221.
- Sommer, M, Nomikos, P and Paulus, W. A case of ophthalmoplegic migraine with recurrent oculomotor nerve palsy. *J Neurol* 2003; 250: II190.
- Ramelli GP, Vella S, Lövblad K, et al. Swelling of the third nerve in a child with transient oculomotor paresis: a possible cause of ophthalmoplegic migraine. *Neuropediatrics* 2000; 31: 145–147.
- O'Hara MA, Anderson RT and Brown D. Magnetic resonance imaging in ophthalmoplegic migraine of children. J AAPOS 2001; 5: 307–310.
- Mucchiut M, Valentinis L, Provenzano A, et al. Adult-onset ophthalmoplegic migraine with recurrent sixth nerve palsy: a case report. *Headache* 2006; 46: 1589–1590.
- Ostergaard JR, Møller HU and Christensen T. Recurrent ophthalmoplegia in childhood: diagnostic and etiologic considerations. *Cephalalgia* 1996; 16: 276–279.
- Lane R and Davies P. Ophthalmoplegic migraine: the case for reclassification. *Cephalalgia* 2010; 30: 655–661.

- 15. Lance JW and Zagami AS. Ophthalmoplegic migraine: a recurrent demyelinating neuropathy? *Cephalalgia* 2001; 21: 84–89.
- Hassin H. Ophthalmoplegic migraine wrongly attributed to measles immunization. *Am J Ophthalmol* 1987; 104: 192–193.
- Zafeiriou DI and Vargiami E. Childhood steroidresponsive painful ophthalmoplegia: clues to ophthalmoplegic migraine. *J Pediatr* 2006; 149: 881.
- Wong V, Wong WC. Enhancement of oculomotor nerve: a diagnostic criterion for ophthalmoplegic migraine? *Pediatr Neurol* 1997; 17: 70–73.
- Weiss AH and Phillips JO. Ophthalmoplegic migraine. *Pediatr Neurol* 2004; 30: 64–66.
- Mark AS, Casselman J, Brown D, et al. Ophthalmoplegic migraine: reversible enhancement and thickening of the cisternal segment of the oculomotor nerve on contrast-enhanced MR images. *AJNR Am J Neuroradiol* 1998; 19: 1887–1891.
- Huang TH, Hsu WC, Yeh JH, et al. A case of ophthalmoplegic migraine mimicking ocular myasthenia gravis. *Eur Neurol* 2005; 53: 215–7.
- De Silva DA and Siow HC. A case report of ophthalmoplegic migraine: a differential diagnosis of third nerve palsy. *Cephalalgia* 2005; 25: 827–830.
- 23. Choi JY, Jang SH, Park MH, et al. Ophthalmoplegic migraine with alternating unilateral and bilateral internal ophthalmoplegia. *Headache* 2007; 47: 726–728.
- Borade A, Prabhu AS, Kumar S, et al. Magnetic resonance imaging findings in ophthalmoplegic migraine. *J Postgrad Med* 2009; 55: 137–138.
- 25. Berbel-Garcia A, Martinez-Salio A, Porta-Etessam J, et al. Venous angioma associated with atypical ophthalmoplegic migraine. *Headache* 2004; 44: 440–442.
- Crevits L, Verschelde H and Casselman J. Ophthalmoplegic migraine: an unresolved problem. *Cephalalgia* 2006; 26: 1255–1259.
- Vieira JP, Castro J, Gomes LB, et al. Ophthalmoplegic migraine and infundibular dilatation of a cerebral artery. *Headache* 2008; 48: 1372–1374.
- Giraud P, Valade D, Lanteri-Minet M, et al. Is migraine with cranial nerve palsy an ophthalmoplegic migraine? *J Headache Pain* 2007; 8: 119–122.
- 29. Rocha AJ, Breinis P and Monteiro ML. Magnetic resonance appearance of recurrent ophthalmoplegic migraine. *Arq Neuropsiquiatr* 2012; 70: 77.
- Miglio L, Feraco P, Tani G, et al. Computed tomography and magnetic resonance imaging findings in ophthalmoplegic migraine. *Pediatr Neurol.* 2010; 42: 434–436.
- Huang C, Amasanti M, Lovell B, et al. Recurrent painful ophthalmoplegic neuropathy. *Pract Neurol* 2017; 17: 318–320.
- 32. Kobayashi Y, Kondo Y, Uchibori K, et al. Recurrent painful ophthalmoplegic neuropathy with residual mydriasis in an adult: should it be classified as ophthalmoplegic migraine? *Intern Med* 2017; 56: 2769–2772.
- 33. Wang Y, Wang XH, Tian MM, et al. Ophthalmoplegia starting with a headache circumscribed in a line-shaped

area: a subtype of ophthalmoplegic migraine? *J Headache Pain* 2014; 15: 19.

- Stidham DB and Butler IJ. Recurrent isolated ptosis in presumed ophthalmoplegic migraine of childhood. *Ophthalmology* 2000; 107: 1476–1478.
- Doran M and Larner AJ. MRI findings in ophthalmoplegic migraine: nosological implications. *J Neurol* 2004; 251: 100–101.
- 36. van der Dussen DH, Bloem BR, Liauw L, et al. Ophthalmoplegic migraine: migrainous or inflammatory? *Cephalalgia* 2004; 24: 312–315.
- Arasho BD. Ophthalmoplegic migraine in a 15-year-old Ethiopian: case report and literature review. *J Headache Pain* 2009; 10: 45–49.
- Ogose T, Manabe T, Abe T, et al. Ophthalmoplegic migraine with a rise in cytomegalovirus-specific IgG antibody. *Pediatr Int* 2009; 51: 143–145.
- Lavin PJ, Aulino JM and Uskavitch D. "Ophthalmoplegic migraine" with reversible MRI enhancement of the cisternal sixth cranial nerve. J Neuroophthalmol 2009; 29: 151–153.
- Pareja JA, Churruca J, de la Casa Fages B, et al. Ophthalmoplegic migraine. Two patients with an absolute response to indomethacin. *Cephalalgia* 2010; 30: 757–760.
- Lyerly MJ, Peterson BW, Lara AK, et al. Ophthalmoplegic migraine. *Headache* 2011; 51: 1167–1168.
- Patro S and Banerjee T. A case of ophthalmoplegic migraine: some observations. *Neuroradiol J* 2011; 24: 862–866.
- Tocco P, Fenzi F, Cerini R, et al. Adult-onset migrainerelated ophthalmoplegia and omolateral fetal-type posterior cerebral artery. *BMJ Case Rep* 2011; 2011: bcr1020114930.
- 44. Maggioni F, Briani C, Margoni M, et al. Ophthalmoplegic migraine: could electroencephalogram still be a useful tool to better understand the pathogenetic mechanism? *Cephalalgia* 2012; 32: 1227–1229.
- 45. Margari L, Legrottaglie AR, Craig F, et al. Ophthalmoplegic migraine: migraine or oculomotor neuropathy? *Cephalalgia* 2012; 32: 1208–1215.
- Sobreira I, Sousa C, Raposo A, et al. Ophthalmoplegic migraine with persistent dilated pupil. *J Child Neurol* 2013; 28: 275–276.
- Pacheva IH and Ivanov IS. Migraine variants-occurrence in pediatric neurology practice. *Clin Neurol Neurosurg* 2013; 115: 1775–1783.
- Sharma B, Sannegowda RB, Kumar S, et al. Ophthalmoplegic migraine with trigeminal nerve involvement. *BMJ Case Rep* 2013; 2013: bcr2013009630.
- 49. Shetty A, Khardenavis S and Deshpande A. Ophthalmoplegic migraine with isolated third cranial nerve palsy in a known case of juvenile myoclonic epilepsy. *BMJ Case Rep* 2013; 2013: bcr2013201718.
- Ghosh PS. Recurrent right-sided ptosis in a child. recurrent painful ophthalmoplegic neuropathy. JAMA Pediatr 2015; 169: 693–694.

- Ramakrishnan S, Kallollimath P, Kulkarni GB, et al. Transient oculomotor synkinesis in a case of ophthalmoplegic migraine. *Neurol India* 2015; 63: 778–780.
- Takizawa T, Shibata M, Fujiwara H, et al. Adult-onset recurrent painful ophthalmoplegic neuropathy displaying atypical oculomotor nerve gadolinium-enhancement pattern in the orbit and cavernous sinus. *Cephalalgia* 2016; 36: 199–200.
- Okura Y, Wakayama A, Yoshizawa C, et al. Recurrent painful ophthalmoplegic neuropathy in a 12-year-old boy. *Pediatr Int* 2017; 59: 1208–1210.
- 54. Qureshi IA, Rodriguez GJ, Cruz-Flores S, et al. Persistent focal enhancement of the cisternal segment of oculomotor nerve in ophthalmoplegic migraine. *Neurol Clin Pract* 2017; 7: 381–383.
- 55. Tripathi R, Tselis A and Bernitsas E. Bilateral cisternal abducens nerve involvement with ophthalmoplegic migraine. *Cephalalgia* 2017; 37: 1211–1212.
- Hurd A and Sabo T. Episodic ophthalmoplegia and headache with cranial nerve III enhancement on MRI. *Headache* 2018; 58: 1685–1686.
- Zamproni LN, Ribeiro RT and Cardeal M. Treatment of recurrent painful ophthalmoplegic neuropathy: a case where pregabalin was successfully employed. *Case Rep Neurol Med* 2019; 2019: 9185603.
- Chakravarty A and Mukherjee A. Ophthalmoplegic migraine: A critical analysis and a new proposal. *Ann Indian Acad Neurol* 2012; 15: S2–6.
- Bek S, Genc G, Demirkaya S, et al. Ophthalmoplegic migraine. *Neurologist* 2009; 15: 147–149.
- Celebisoy N, Sirin H and Gökçay F. Ophthalmoplegic migraine: two patients, one at middle age with abducens palsy. *Cephalalgia* 2005; 25: 151–153.
- 61. Manzouri B, Sainani A, Plant G, et al. The aetiology and management of long-lasting sixth nerve palsy in ophthalmoplegic migraine. *Cephalalgia* 2007; 27: 275–278.
- O'Sullivan SS, O'Regan KN, Tormey P, et al. Late-onset ophthalmoplegic migraine in a patient with previous childhood abdominal migraine. *Cephalalgia* 2006; 26: 1033–1035.
- Riadh H, Mohamed G, Salah Y, et al. Pediatric case of ophthalmoplegic migraine with recurrent oculomotor nerve palsy. *Can J Ophthalmol* 2010; 45: 643.
- Sharifi A, Kayfan S, Clarke RL, et al. Recurrent painful ophthalmoplegic neuropathy: MRI findings in 2 patients. *Radiol Case Rep* 2019; 14: 1039–1042.
- Lulla D, Altinok D and Sivaswamy L. Recurrent painful cranial neuropathy in a child involving multiple cranial nerves. *Headache* 2019; 59: 111–112.
- Yan Y, Zhang B, Lou Z, et al. A case of recurrent painful ophthalmoplegic neuropathy. *Front Neurol* 2020; 11: 440.
- Takemoto D, Ohkubo S, Udagawa S, et al. A case of recurrent painful ophthalmoplegic neuropathy successfully treated with beta-blocker eye drop instillation. *Neuroophthalmology* 2020; 45: 320–323.
- Yoganathan S, Kumar M, Sudhakar S, et al. Recurrent painful ophthalmoplegic neuropathy: a cause of headache. *Indian J Pediatr* 2022; 89: 407–408.

- 69. Devos J, Nysten C, Buyse G, et al. Neuro-image: recurrent painful ophthalmoplegic neuropathy. *Acta Neurol Belg* 2021; 121: 1331–1333.
- Nandana J, Nair SS, Girdhar S, et al. Recurrent painful ophthalmoplegic neuropathy: a cause for recurrent third nerve palsy in a child. *BMJ Case Rep* 2021; 14: e246179.
- Kekatpure MV, Panmand P and Nalubolu S. Neuroimaging of a paediatric ophthalmoplegic migraine. Ann Indian Acad Neurol 2022; 25: 131–132.
- Bui LT, Mainali G, Naik S, et al. Role of neurovascular compression of oculomotor nerve in ophthalmoplegic migraine. *Cureus* 2022; 14: e22919.
- Lee TG, Choi WS and Chung KC. Ophthalmoplegic migraine with reversible enhancement of intraparenchymal abducens nerve on MRI. *Headache* 2002; 42: 140–141.
- Roy M, Ghosh J, Deb S, et al. Childhood steroidresponsive ophthalmoplegic migraine. J Pediatr Neurosci 2011; 6: 69–71.
- 75. Kim JM, Kang YR, Kang KW, et al. Recurrent alternating ophthalmoplegia with ipsilateral headache: unusual but possible manifestation of recurrent painful ophthalmoplegic neuropathy. *Neurol Sci* 2020; 41: 3357–3360.
- Lal V, Sahota P, Singh P, et al. Ophthalmoplegia with migraine in adults: is it ophthalmoplegic migraine? *Headache* 2009; 49: 838–850.
- Friedman DI. The ophthalmoplegic migraines: a proposed classification. *Cephalalgia* 2010; 30: 646–647.
- Gubler M. Des paralysies de la troisieme paire droit, recidivant pour la troisieme fois. *Gaz Hop (Par)* 1860; 33: 65.
- 79. Saundby R. A case of megrim, with paralysis of the third nerve. *Lancet* 1882; 2: 345.
- Charcot JM: Sur un cas de migraine ophthalmoplegique: (paralysie oculo-matrice periodique). *Progr Med* (*Par*) 1890; 1: 83–86.
- Aleksic DZ, Drakulic SM and Ljubisavljevic S. Recurrent painful ophthalmoplegic neuropathy: migraine, neuralgia, or something else? J Oral Facial Pain Headache 2020; 34: 374–378.
- Konstam G. Ophthalmoplegic migraine. Proc R Soc Med 1933; 26: 271.
- 83. Elliot AJ. Ophthalmoplegic Migraine: (With Report of a Case). *Can Med Assoc J* 1940; 43: 242–244.
- Walsh JP and O'Doherty DS. A possible explanation of the mechanism of ophthalmoplegic migraine. *Neurology* 1960; 10: 1079–1084.
- Vijayan N. Ophthalmoplegic migraine: ischemic or compressive neuropathy? *Headache* 1980; 20: 300–304.
- Linn J, Schwarz F, Reinisch V, et al. Ophthalmoplegic migraine with paresis of the sixth nerve: a neurovascular compression syndrome? *Cephalalgia* 2008; 28: 667–670.
- Headache Classification Committee of the International Headache Society. Classification and Diagnostic Criteria for Headache Disorders, Cranial Neuralgias and Facial Pain. *Cephalalgia* 1988; 8: s1–596.
- Mark AS, Blake P, Atlas SW, et al. Gd-DTPA enhancement of the cisternal portion of the oculomotor nerve on

MR imaging. AJNR Am J Neuroradiol 1992; 13: 1463–1470.

- Förderreuther S and Ruscheweyh R. From ophthalmoplegic migraine to cranial neuropathy. *Curr Pain Headache Rep* 2015; 19: 21.
- 90. Headache Classification Subcommittee of the International Headache Society. The International Classification of Headache Disorders: 2nd edition. *Cephalalgia* 2004; 24: 91–5160.
- Headache Classification Committee of the International Headache Society. The International Classification of Headache Disorders: 3rd edition. *Cephalalgia* 2018; 38: 1–211.
- Murakami T, Funatsuka M, Komine M, et al. Oculomotor nerve schwannoma mimicking ophthalmoplegic migraine. *Neuropediatrics* 2005; 36: 395–398.
- 93. Al-Holou SN, DeLuca C, Gatteau RE, et al. Schwannoma masquerading as recurrent painful ophthalmoplegic neuropathy: a diagnostic dilemma. J Pediatr Ophthalmol Strabismus 2020; 57: e68–e70.
- Kawasaki A. Oculomotor nerve schwannoma associated with ophthalmoplegic migraine. *Am J Ophthalmol* 1999; 128: 658–660.

- Bisdorff AR, Wildanger G. Oculomotor nerve schwannoma mimicking ophthalmoplegic migraine. *Cephalalgia*. 2006 Sep; 26(9): 1157–9. doi: 10.1111/j.1468-2982.2006.01167.x.
- Wang QJ, Guo Y, Zhang Y, et al. 3D MRI of oculomotor nerve schwannoma in the prepontine cistern: a case report. *Clin Imaging* 2013; 37: 947–949.
- 97. Akimoto J, Fukami S, Hashimoto R, et al. Neuromuscular hamartoma is a possible primary pathology of oculomotor ophthalmoplegic migraine. *Cephalalgia* 2012; 32: 171–174.
- Gladstone JP. An approach to the patient with painful ophthalmoplegia, with a focus on Tolosa-Hunt syndrome. *Curr Pain Headache Rep* 2007; 11: 317–325.
- 99. Stommel EW, Ward TN and Harris RD. Ophthalmoplegic migraine or Tolosa-Hunt syndrome? *Headache* 1994; 34: 177.
- 100. La Mantia L, Erbetta A and Bussone G. Painful ophthalmoplegia: an unresolved clinical problem. *Neurol Sci* 2005; 26: s79–82.
- 101. Granado L and Guillen G. Treatment options for ophthalmoplegic migraine. *J Postgrad Med* 2009; 55: 231; author reply 231–232.