Therapeutic Advances in Medical Oncology



Neoadjuvant treatment (FOLFOX4 plus hypofractionated tomotherapy) for patients with locally advanced rectal cancer: a multicenter phase II trial

Ther Adv Med Oncol 2020. Vol. 12: 1-10 DOI: 10 1177/ 1758835920977139

© The Author(s), 2020. Article reuse guidelines: sagepub.com/journalspermissions

Alessandro Passardi, Ilario Giovanni Rapposelli . Emanuela Scarpi . Elisa Neri, Elisabetta Parisi, Giulia Ghigi, Giorgio Ercolani, Andrea Avanzolini, Davide Cavaliere, Britt Rudnas, Martina Valgiusti, Domenico Barone, Fabio Ferroni, Giovanni Luca Frassineti and Antonino Romeo

Abstract

Aims: This study aims to evaluate the safety and efficacy of a new neoadjuvant regimen (FOLFOX4 plus hypofractionated tomotherapy) in patients with locally advanced rectal cancer. Methods: Patients with stage II-III rectal cancer were treated with the pre-operative chemoradiotherapy regimen comprising FOLFOX4 (two cycles), TomoTherapy (25 Gy in five consecutive fractions, one fraction per day in 5 days on the clinical target volume at the isodose of 95% of the total dose), FOLFOX4 (two cycles), followed by surgery with total mesorectal excision and adjuvant chemotherapy with FOLFOX4 (eight cycles). The primary endpoint was pathological complete response (pCR).

Results: Fifty-two patients were enrolled and 50 patients were evaluable. A total of 46 (92%) patients completed chemoradiotherapy according to the study protocol and 49 patients underwent surgery. Overall, 12 patients achieved a pCR (24.5%, 95% CI 12.5–36.5). The most common grade 3 or more adverse events were neutropenia and alteration of the alvus. Adverse reactions due to radiotherapy, mainly grade 1-2 dermatitis, tenesmus, urinary dysfunction and pain, were tolerable and fully reversible. The most important surgical complications included infection, anastomotic leakage and fistula, all resolved with conservative treatment.

Conclusion: FOLFOX and hypofractionated TomoTherapy is effective and safe in patients with locally advanced rectal cancer. Long-term efficacy needs to be further evaluated. Trial registration ClinicalTrials.gov identifier: NCT02000050 (registration date: 26 November 2013) https://clinicaltrials.gov/ct2/show/NCT02000050

Keywords: concurrent chemoradiotherapy, neoadjuvant treatment, rectal cancer, tomotherapy

Received: 12 June 2020; revised manuscript accepted: 5 November 2020.

Introduction

Neoadjuvant concurrent fluoropyrimidine-based chemoradiotherapy (CRT) followed by total mesorectal excision (TME) is considered as the standard treatment for patients with locally advanced rectal cancer (LARC), that is, stage II and III operable disease.1 With improvements in surgical techniques and in radiotherapy (RT) delivery, the local recurrence rate has dramatically decreased from 25% to around 5-10%.2 Indeed, the main objective of RT is to reduce the risk of locoregional relapse. These results are achieved both with concomitant CRT (with conventional fractionation) followed by delayed surgery, and

Correspondence to: Emanuela Scarpi Unit of Biostatistics and Clinical Trials, Istituto Scientifico Romagnolo per lo Studio e la Cura dei . Tumori (IRST) IRCCS, Via P. Maroncelli 40. Meldola (FC), 47014, Italy emanuela.scarpi@irst. emr.it

Alessandro Passardi Ilario Giovanni Rapposelli Martina Valgiusti Giovanni Luca Frassineti

Department of Medical Oncology, Istituto Scientifico Romagnolo per lo Studio e la Cura dei Tumori (IRST) IRCCS. Meldola, Italy

Britt Rudnas

Unit of Biostatistics and Clinical Trials, Istituto Scientifico Romagnolo per lo Studio e la Cura dei Tumori (IRST) IRCCS, Meldola, Italy

Elisa Neri Elisabetta Parisi Giulia Ghigi Antonino Romeo

Radiotherapy Unit, Istituto Scientifico Romagnolo per lo Studio e la Cura dei Tumori (IRST) IRCCS. Meldola, Italy

Giorgio Ercolani

General and Oncologic Surgery, Morgagni-Pierantoni Hospital, AUSL Romagna, Forlì, Italy

Department of Medical and Surgical Sciences, University of Bologna, Bologna, Italy

Andrea Avanzolini **Davide Cavaliere**

General and Oncologic Surgery, Morgagni-Pierantoni Hospital, AUSL Romagna, Forlì, Italy

Domenico Barone Fabio Ferroni

Radiology Unit, Istituto Scientifico Romagnolo per lo Studio e la Cura dei Tumori (IRST) IRCCS. Meldola, Italy



hypofractionated ("short-course") RT (SCRT) followed by early or delayed surgery.^{3–5} However, distant metastases remain the leading cause of death in patients with rectal cancer, with a 5-year distant relapse rate of about 30%.2 Research efforts have thus concentrated on improving the efficacy of systemic treatment to reduce the risk of micrometastatic disease and achieve better control of systemic disease. In this context, adjuvant therapy has shown two substantial limitations, that is, a paucity of data, which are largely extrapolated from colon cancer trials or from patients who did not undergo pre-operative CRT, and poor patient compliance, with only 43-74% of patients receiving all planned cycles due to treatment-related toxicity, post-operative morbidity, disease progression, and patient refusal.^{2,6} This suggests that researchers should focus their attention on the neoadjuvant rather than the postoperative setting.

Although promising neoadjuvant strategies combining fluoropyrimidine-based CRT with other agents, such as platinum derivatives,7 irinotecan8 and molecular-targeted agents, 9-11 as well as the use of induction chemotherapy, have resulted in exceptional pathological complete response (pCR) rates, they have failed to improve survival in randomized trials. In particular, the use of platinum derivatives was recently investigated in a meta-analysis of 10 randomized controlled trials on a total of 5599 patients.7 While the combined treatment did not improve overall survival (OS) [hazard ratio (HR) = 0.93, 95% confidence interval (CI) 0.82-1.05, p = 0.23], it led to a significant increase in pCR [odds ratio (OR) = 1.31, 95% CI 1.10–1.55, p = 0.002]. Moreover, a multicenter phase II trial showed that a consolidation chemotherapy (mFOLFOX6) after CRT and before TME resulted in a significantly higher pCR rate. 12

In recent years a growing trend has emerged toward a "total neoadjuvant therapy" (TNT) approach in LARC in which CRT and chemotherapy are administered prior to surgery to facilitate the full-dose delivery of planned systemic therapy, increase the rate of downstaging and pCR, and pave the way for nonoperative treatment strategies aimed at organ preservation. In this context, neoadjuvant chemotherapy followed by SCRT,¹³ and SCRT followed by chemotherapy are currently being investigated.^{14,15}

Under these premises, we evaluated the safety and efficacy of FOLFOX as both induction and consolidation treatment in combination with SCRT in patients with LARC.

Patients and methods

Patient eligibility

Inclusion criteria were: histologically or cytologically confirmed diagnosis of adenocarcinoma of the mid-low rectum (within 12 cm of the anal verge); stage: lowT2N0M0, T2N+M0, T3–4N–/+M0 (N+=≥3 nodes >0.5 cm diameter or ≥1 node >1 cm diameter); age ≥18 and ≤80 years; Eastern Cooperative Oncology Group performance status (ECOG PS) 0–1; normal organ and bone marrow function (leukocytes ≥3000/µL, absolute neutrophil count ≥1500/µL, platelets ≥100,000/µL, total bilirubin ≤1.5× upper limit of normality (ULN), AST (SGOT)/ALT (SGPT) ≤2.5× ULN, creatinine ≤1.5× ULN); written informed consent for participation in the study.

Exclusion criteria were: any chemotherapy or radiotherapy prior to entering the study; acute or sub-acute gastrointestinal occlusion; stage IV disease; participation in another clinical trial with any investigational agent within 30 days prior to study screening; other known malignant neoplastic diseases in the patient's medical history with a disease-free interval of less than 5 years (except for previously treated basal cell carcinoma of the skin, superficial bladder tumor and in situ carcinoma of the uterine cervix); history of allergic reactions attributed to compounds of similar chemical or biological composition to drugs used in the study; active brain or leptomeningeal disease; uncontrolled intercurrent illness including, but not limited to, ongoing or active infection, symptomatic congestive heart failure, unstable angina pectoris, cardiac arrhythmia, or psychiatric illness/social situations that would limit compliance with study requirements.

Procedures and treatment plan

Baseline staging included colonoscopy, contrastenhanced computed tomography (CT) of the chest and abdomen, and contrast-enhanced pelvic magnetic resonance imaging (MRI). Endorectal ultrasound with rigid endoscope was mandatory for patients with a contraindication for MRI.

Patients were treated as follows: two cycles of induction chemotherapy with FOLFOX4 regimen (weeks 1 and 3) were followed by RT (week 5) and

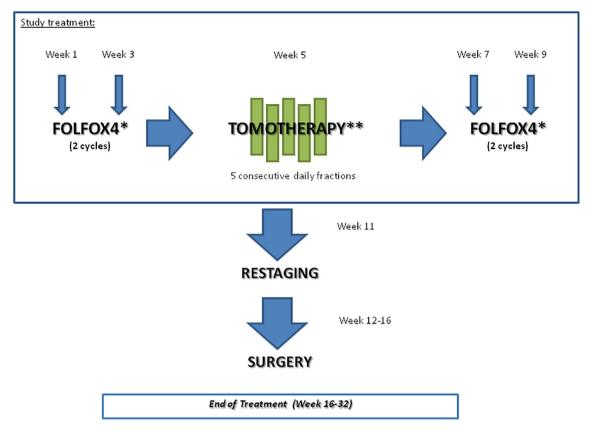

ADJUVANTTHERAPY: FOLFOX4* (8 cycles)

Figure 1. Study treatment. *FOLFOX4: oxaliplatin 85 mg/m² IV: day 1, levofolinate 100 mg/m² IV: day 1–2, 5-fluorouracil 400 mg/m² IV in bolus and 600 mg/m² IV infusion over 22 h: day 1–2; every 2 weeks. **25 Gy in five consecutive fractions, one fraction per day in 5 days, using helical Tomo Therapy or linear accelerator (LINAC) with an intensity modulated RT (IMRT) or a volumetric modulated arc therapy (VMAT) technique.

two cycles of consolidation FOLFOX4 (weeks 7 and 9). Restaging was scheduled at week 11 and surgery between weeks 12 and 16. After surgery, patients received adjuvant therapy with FOLFOX4 for eight cycles; the maximum interval between surgery and start of adjuvant therapy was 8 weeks (Figure 1).

Induction, consolidation and adjuvant FOLFOX4 consisted of intravenous infusion *via* a central venous catheter of oxaliplatin 85 mg/m² on day 1, levofolinate 100 mg/m² on days 1–2, 5-fluorouracil 400 mg/m² in bolus and 600 mg/m² in continuous infusion over 22 h on days 1–2, every 2 weeks.¹⁶

All patients received pelvic RT. Subjects were immobilized with a belly board device in a prone position for CT simulation and treatment. A full bladder at the time of planning and daily treatment were required. The gross tumor volume

encompassing all visible primary tumors and the clinical target volume (CTV), including at least 3 cm of healthy rectum above the tumor, the entire mesorectum and obturator, presacral, and internal iliac lymph nodes (plus external iliac lymph nodes in cT4 patients and patients with positive obturator lymph nodes), was contoured. The identified organs at risk (OARs) were: bilateral femoral head, bladder and peritoneal cavity. Optional OARs were: penile bulb, prostate and uterus. The planning target volume (PTV) was generated with a 3 mm isotropic expansion around the CTV.

RT treatment was delivered using helical TomoTherapy or by linear accelerator (LINAC) with an intensity modulated RT (IMRT) or volumetric modulated arc therapy (VMAT) technique. Daily image-guided RT (IGRT) using cone beam CT (kV or MV) was systematically

applied. The protocol provided the prescription to the PTV of 25 Gy in five consecutive fractions, one fraction per day in 5 days.

Restaging at week 11 included the same procedures used for baseline staging. Surgery was performed according to the principles of TME. Patients who achieved a clinical complete response were recommended to receive TME because of the high risk of recurrence, while local excision and "wait and see" approaches were not recommended in this study.

Post-surgical morbidity was assessed 30–60 days after surgery, before starting adjuvant chemotherapy. Patients were followed up to assess disease status at 6 months and 12 months following surgery, with a CT scan mandated at 12 months. Investigations and follow-up beyond 12 months were done as per institutional standards.

Statistical considerations

This was an open-label, single-arm, multicenter, phase II study to evaluate the safety and the proportion of pCR in patients with LARC treated with an innovative CRT scheme. The study consisted of two steps: Step A to identify the safety of the CRT regimen after two cycles of FOLFOX4, and Step B to identify the pCR rate at the end of the neoadjuvant treatment. Secondary endpoints were pathological downstaging, the rate of R0 resection, the sphincter-saving resection rate, median progression-free survival (PFS) and OS.

The sample size for Step A was calculated assuming that the probability of registering a toxicity involving CRT discontinuation with the new treatment was less than 45%. Six patients were to be evaluated for toxicity: if ≤1 case of toxicity involving CRT discontinuation was observed, the treatment could be considered safe with a probability >90%; if two or more cases of toxicity involving RT discontinuation were observed, the study would be stopped and another kind of CRT schedule would be designed. If the CRT treatment was considered safe, the study would continue to Step B and the patients enrolled in the first step would be also evaluated in this second step.

The sample size of Step B was calculated considering the hypothesis of an increase in the proportion of pCR of at least 15% with the new treatment. Considering P0 as the expected proportion of pCR patients and P1 as the proportion

of pCR patients with the new CRT treatment, 50 patients were considered a sufficient number to show an increase in the proportion of pCR patients from P0=10% to P1=25% (alpha=0.1, one-side test, and power of 90%). The treatment could be considered active if at least seven out of the 50 patients enrolled achieved a pCR.

Efficacy and toxicity analyses were performed on all patients with a baseline assessment of disease who received two cycles of treatment of FOLFOX4 and at least 1 day of RT. Toxicity was assessed as per the National Cancer Institute's Common Terminology Criteria for Adverse Events (CTCAE version 4.0) at the end of each chemotherapy cycle and at the end of SCRT. The pCR was defined as no residual cancer cells found at pathological examination after radical surgery, both at the primary tumor site and at regional lymph nodes. The system used for tumor regression grade assessment was that recommended by the American Joint Committee on Cancer Cancer Staging Manual modified by Ryan et al. 17 The pathological downstaging rate was calculated as the proportion of subjects with an improved histopathological response by one or more grade compared with baseline following rectal surgery with TME. The sphincter-sparing surgery rate was defined as the proportion of subjects in whom sphincter-saving surgery was possible. PFS was counted from the date of registration to the date of disease progression or death from any cause, whichever occurred first, or last tumor evaluation. OS was counted from the date of registration to the date of death from any cause or the last date the patient was known to be alive (censored observation). Descriptive statistics were reported as proportions, median values, ranges and interquartile range (IQR). Kaplan-Meier estimates were used in the analysis of time-to-event variables, and 95% CI were computed using the Greenwood method. Statistical analyses were carried out with SAS Statistical software (version 9.4, SAS Institute, Cary, NC).

The study was performed in accordance with the principles of Good Clinical Practice and the ethical standards laid down in the 1964 Declaration of Helsinki. The protocol was approved by the local Ethics Committee (Comitato Etico Area Vasta Romagna n. 15/424 on 15 September 2010) and written informed consent was obtained from each patient. This trial is registered on ClinicalTrials.gov NCT02000050 (Eudract number 2013-000770-30).

Results

Patient characteristics

From October 2013 to May 2017, 52 patients with stage II–III adenocarcinoma of the mid-low rectum were prospectively enrolled onto the phase II trial in two Italian centers. Two patients were considered unevaluable: one patient was excluded due to eligibility criteria violation (stage IV disease) and one received only one cycle of chemotherapy and no RT. The characteristics of the remaining 50 evaluable patients are shown in Table 1.

Median age at the time of diagnosis was 67 years (range 40–79); 40% of patients were female, and ECOG PS was zero in 46 patients (92%). There were 10 (20%) patients with stage II disease and 40 (80%) with stage III disease. Seven (14%) patients had clinical T4 and 12 (24%) clinical N2 tumors. Distance from anal verge was less than 5 cm in 12 (24%) patients.

Treatment

A total of 196 cycles of induction and consolidation chemotherapy were administered. Forty-six patients received four cycles of chemotherapy (two induction and two consolidation), and all 50 patients underwent full-dose RT. Therefore, 46 (92%) patients completed CRT according to the study protocol. Four (8%) received only three cycles: three patients experienced persistent hematological toxicity after the first cycle of consolidation treatment, while one refused to undergo the last treatment cycle. Median dose intensity of chemotherapy was 96.4%, 95.2% and 95.8% for oxaliplatin, bolus infusion 5-fluorouracil and continuous infusion 5-fluorouracil, respectively. The start of consolidation chemotherapy was significantly delayed in two patients due to toxicity (one case of hospitalization due to intestinal obstruction and one of persistent hematological toxicity).

Forty-nine (98%) patients underwent surgery after completing treatment, whereas one experienced early systemic progression after the end of CRT and died without receiving further therapy. Surgery consisted in anterior resection of the rectum in 42 (85.7%) patients and abdominoperineal resection in 7 (14.3%). The median interval between the end of RT and surgery was 70 days (range 25–114, IQR 63–80). The median interval

between the end of chemotherapy and surgery was 41 days (range 1–78, IQR 36–50).

Of the 49 evaluable patients who underwent surgery, 43 (87.8%) received adjuvant therapy, 36 with FOLFOX4 for eight cycles every 2 weeks (as per protocol), and seven with fluoropyrimidine only (de Gramont schedule or oral capecitabine).

Toxicity

A safety evaluation was performed after the first six patients were enrolled in Step A. No cases of toxicity requiring RT discontinuation were observed, and the study thus continued to Step B. All 50 patients were evaluable for toxicity after neoadjuvant therapy. Treatment was generally well tolerated and the most common adverse events are listed in Table 2. Both hematological and non-hematological toxicities were as expected. There were 20 cases of grade 3-4 neutropenia and one case of febrile neutropenia, but no cases of grade 3-4 anemia or thrombocytopenia. The most frequently reported non-hematological adverse events were grade 1-2 nausea or vomiting, grade 1-3 diarrhea or constipation, and grade 1-3 fever and fatigue. Only one patient experienced grade 3 peripheral neuropathy, which was completely reversible. Adverse reactions due to RT, mainly grade 1-2 dermatitis, tenesmus, urinary dysfunction and pain, were tolerable and fully reversible.

The median duration of hospitalization after surgery was 12 days (range 8–43). Early and delayed post-surgical complications, observed in 22 (44.9%) and six (12.2%) patients, respectively, are reported in Table 2. The main complications included infection and anastomotic leakage and fistula, all managed conservatively.

Efficacy

Overall, 12 patients achieved a pCR (24.5%, 95% CI 12.5–36.5) and pathological downstaging was achieved in 37 (75.5%, 95% CI 63.5–87.6). The rate of R0 resection was 100% as all patients who underwent surgery had negative margins, both distally and circumferentially. The sphincter-saving resection rate was 85.7% (42 patients) (95% CI 75.1–96.3). The median PFS and OS had not been reached after a median follow-up of 48.7 months (range 4.1–62.3). One- and 2-year OS rates were 98% (95% CI 94–100) and 94% (95% CI 86–100), respectively (Figure 2A and B).

Table 1. Baseline patient demographics and clinical characteristics.

	No. (%)		
Age (years): median value (range, IQR)	67 (40–79, 62–74)		
ECOG PS			
0	46 (92.0)		
1	4 (8.0)		
Gender			
Male	30 (60.0)		
Female	20 (40.0)		
Histological type			
Adenocarcinoma	50 (100)		
Other	0		
Clinical tumor classification			
сТ			
T2	7 (14.0)		
T3	36 (72.0)		
T4	7 (14.0)		
cN			
N0	10 (20.0)		
N1	28 (56.0)		
N2	12 (24.0)		
Stage			
Low T2 N0	3 (6.0)		
T2 N+	4 (8.0)		
T3-4 any N	43 (86.0)		
Distance from anal verge			
>10 cm	5 (10.0)		
5–10 cm	33 (66.0)		
	12 (24.0)		

Discussion

The present trial analyzed the safety and efficacy of a new neoadjuvant treatment schedule for patients with LARC based on the administration of SCRT in association with both induction and consolidation FOLFOX. Randomized trials of SCRT *versus* long-course CRT in LARC (T3/T4 or node-positive) have not shown any differences in long-term cancer outcomes,^{3,4} whereas a meta-analysis reported that conventional CRT significantly increased the pCR rate with respect to SCRT.⁵ On the other hand, the high rates of distant recurrence (30%)² and its impact on survival clearly indicate the need to optimize systemic treatment.

Increasing interest is being shown in the TNT strategy, but a longer follow-up is needed to determine whether this approach translates into improved survival. Indeed, the escalation of neoadjuvant (rather than post-operative) therapy has several goals: improved chemotherapy compliance, reduced toxicity, increased pathological response (to allow sphincter-preserving surgery and pave the way for nonoperative management), and treatment of micrometastases to increase survival.² Specifically, two paradigms are emerging: chemotherapy followed by CRT, and CRT followed by chemotherapy,2 that is, induction and consolidation treatment, respectively. Induction chemotherapy is especially attractive for patients with high-risk disease such as node-positive or large bulky tumors. It also permits drug delivery to the primary tumor before its vasculature is disrupted by radiation or surgery.6 Conversely, consolidation therapy aims to counteract the risk of systemic disease progression when there is a longer interval between CRT and surgery and to enhance locoregional tumor regression.¹⁸ A randomized phase II trial (CAO/ARO/AIO-12) comparing the two strategies (induction chemotherapy with three cycles of 5-fluorouracil, leucovorin, and oxaliplatin before fluorouracil/oxaliplatin CRT versus consolidation chemotherapy after CRT) reported a better compliance with CRT and a higher pCR in the consolidation arm (25% versus 17%).19

Among the strategies proposed, one of the most promising is SCRT followed by consolidation chemotherapy. Given that higher downstaging and increased pCR have been obtained with delayed surgery after SCRT compared with immediate surgery, 20,21 some authors advocate a further delay in surgery (12–20 weeks after the start of SCRT) during which time FOLFOX chemotherapy can be administered. In particular, the use of hypofractionated RT followed by consolidation chemotherapy was compared with standard CRT in the Polish 2 trial. 14 No differences were observed in local efficacy, whereas

improved OS and lower acute toxicity favored the $5\times 5\,\mathrm{Gy}$ schedule with consolidation chemotherapy. ¹⁴ Results from the similarly designed and ongoing phase III RAPIDO (NCT01558921) ¹⁵ and STELLAR trials (NCT02533271) are eagerly awaited. ^{22,23}

The COLORE trial met its primary endpoint with a pCR rate of 24.5%. Some studies have reported that patients achieving a pCR after neoadjuvant CRT may have a better prognosis (lower incidence of local and distant recurrence, higher disease-free survival and OS) compared with patients with residual pathological disease. ^{24–26} One- and 2-year OS rates are noteworthy, suggesting the efficacy of treatment (in particular, induction and consolidation chemotherapy) in preventing the development of metastatic disease.

Growing interest in the potential of nonoperative management for rectal cancer is now overshadowing the increase in pCR rates achieved by the addition of induction or consolidation chemotherapy to standard CRT.²⁷ Indeed, TNT potentially increases the number of patients eligible for organ preservation or a watch-and-wait approach,2 as shown in studies administering both induction and consolidation therapy: the addition of three cycles of chemotherapy after CRT (together with an increased RT dose of 54Gy) improved complete clinical response rates from 27% to 57%,²⁸ while induction chemotherapy prior to CRT increased the number of complete responses (including both clinical and pathological) from 21% to 36% with respect to standard treatment (pre-operative CRT and adjuvant chemotherapy).²⁹

In the COLORE trial, toxicity was mild and easily manageable. The majority of patients completed the neoadjuvant treatment as per protocol and underwent surgery within the allotted time. The use of dose modulation techniques for RT permits optimal dose delivery for large tumor volumes or volumes-at-risk of disease involvement, leading to reduced RT-related toxicity and better patient compliance due to a less demanding schedule.

Conclusion

FOLFOX and hypofractionated TomoTherapy is effective and safe in patients with LARC. However, long-term efficacy needs to be further evaluated and our results require validation in a randomized phase III trial to confirm the advantage in survival.

Table 2. Toxicity during neoadjuvant CRT and surgical complications (any adverse event).

	Grade 1	Grade 2	Grade 3	Grade 4
Toxicity during neoadjuvant CRT	No.	No.	No.	No.
Neutropenia	2	2	12	8
Febrile neutropenia	1	0	1	0
Thrombocytopenia	9	3	0	0
Anemia	4	2	0	0
Peripheral neuropathy	13	0	1	0
Nausea	15	8	0	0
Vomiting	2	2	0	0
Diarrhea	12	9	2	0
Constipation	9	8	3	0
Stomatitis	3	0	0	0
Fatigue	14	12	2	0
Fever or infection	9	3	2	0
Weight loss	4	1	0	0
Radiation dermatitis	10	6	0	0
Rectal tenesmus or bleeding	6	8	0	0
Intestinal subocclusion	0	1	1	0
Urinary disfunction	4	2	1	0
Pain	6	14	0	0
Aminotransferase increase	1	2	0	0
Dehydration	0	1	1	0
Thromboembolism	0	6	2	0
Early post-surgical complicati	ons			
Infection	5	5	4	0
Fistula	1	3	1	0
Rectal pain	0	1	0	0
Hemorrhage	1	0	0	0
Urological complications	0	2	0	0
Cardiological complications	0	0	1	0
Other	2	8	1	0
Delayed post-surgical complic	ations			
Surgical site infection	0	0	2	0
Fistula	0	1	2	0
Laparocele	1	0	0	0
Rectal pain	0	1	0	0
CRT, chemoradiotherapy.				

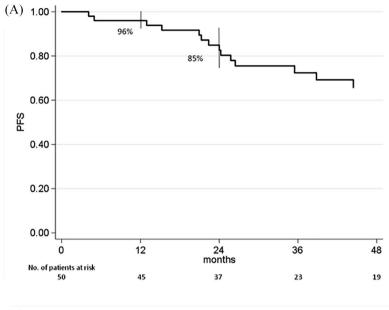

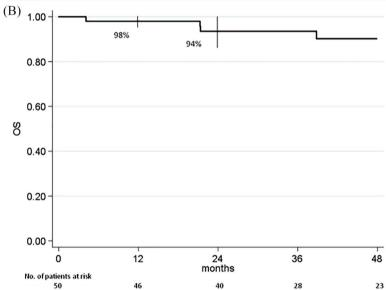

Figure 2. (A) Progression-free survival (PFS) of 50 patients with locally advanced rectal cancer. Vertical bars represent 95% confidence interval of survival probability at 1 and 2 years; and (B) Overall survival (OS) of 50 patients with locally advanced rectal cancer. Vertical bars represent 95% confidence interval of survival probability at 1 and 2 years.

Further research is warranted to determine the best way to integrate chemotherapy and SCRT (induction or consolidation chemotherapy, or both, as in the present trial), to identify the optimal interval between each treatment and timing of surgery, and to study in depth the potential role of nonoperative management. Moreover, consolidation chemotherapy with more aggressive regimens (FOLFOXIRI or XELOX and bevacizumab) or a

longer duration is currently under investigation. A tailored approach to treatment, for example, TNT in high-risk patients, identified through imaging and molecular signatures, could also represent a major breakthrough in this setting. Finally, depending on how the concept of pre-operative management evolves, the role of adjuvant therapy may also need to be reviewed (e.g. in patients with residual disease).

Acknowledgements

The authors thank Massimo Giannini for his important contribution to the design of the clinical trial and Gráinne Tierney and Cristiano Verna for editorial assistance.

Author contributions

A.P. and A.R. conceived the idea for the study. Patient data were collected by A.P., A.R., I.G.R., E.P., E.N., E.P., G.G., G.E., A.A., D.C., B.R., M.V., D.B., and F.F. were responsible for data interpretation. E.S. performed the statistical analyses. G.L.F., A.P., A.R. and E.S. drafted the paper. All of the authors read and approved the final version of the manuscript for submission.

Conflict of interest statement

The authors declare that there is no conflict of interest.

Funding

The authors received no financial support for the research, authorship, and/or publication of this article.

ORCID iDs

Ilario Giovanni Rapposelli https://orcid.org/

Emanuela Scarpi https://orcid.org/0000-0001-7230-9267

Availability of data and material

The datasets generated and/or analyzed during the current study are available from the corresponding author upon reasonable request.

References

1. Sauer R, Becker H, Hohenberger W, et al. Preoperative versus postoperative chemoradiotherapy for rectal cancer. N Engl J Med 2004; 351: 1731–1740.

- Ludmir EB, Palta M, Willett CG, et al. Total neoadjuvant therapy for rectal cancer: an emerging option. Cancer 2017; 123: 1497–1506.
- 3. Bujko K, Nowacki MP, Nasierowska-Guttmejer A, *et al.* Long-term results of a randomized trial comparing preoperative short-course radiotherapy with preoperative conventionally fractionated chemoradiation for rectal cancer. *Br J Surg* 2006; 93: 1215–1223.
- 4. Ngan SY, Burmeister B, Fisher RJ, et al. Randomized trial of short-course radiotherapy versus long-course chemoradiation comparing rates of local recurrence in patients with T3 rectal cancer: trans-Tasman radiation oncology group trial 01.04. J Clin Oncol 2012; 30: 3827–3833.
- 5. Liu SX, Zhou ZR, Chen LX, *et al.* Short-course versus long-course preoperative radiotherapy plus delayed surgery in the treatment of rectal cancer: a meta-analysis. *Asian Pac J Cancer Prev* 2015; 16: 5755–5762.
- Goodman KA. Total neoadjuvant therapy for rectal cancer. *Cancer Radiother* 2018; 22: 459–465.
- Hüttner FJ, Probst P, Kalkum E, et al Addition of platinum derivatives to fluoropyrimidine-based neoadjuvant chemoradiotherapy for stage II/ III rectal cancer: systematic review and metaanalysis. J Natl Cancer Inst 2019; 111: 887–902.
- 8. Sato T, Ozawa H, Hatate K, et al. A phase II trial of neoadjuvant preoperative chemoradiotherapy with S-1 plus irinotecan and radiation in patients with locally advanced rectal cancer: clinical feasibility and response rate. *Int J Radiat Oncol Biol Phys* 2011; 79: 677–683.
- 9. Liang JT, Chen TC, Huang J, *et al.* Treatment outcomes regarding the addition of targeted agents in the therapeutic portfolio for stage II-III rectal cancer undergoing neoadjuvant chemoradiation. *Oncotarget* 2017; 8: 101832–101846.
- Gollins S, West N, Sebag-Montefiore D, et al.
 Preoperative chemoradiation with capecitabine,
 irinotecan and cetuximab in rectal cancer:
 significance of pre-treatment and post-resection
 RAS mutations. Br J Cancer 2017; 117: 1286–1294.
- 11. von Moos R, Koeberle D, Schacher S, et al.
 Neoadjuvant radiotherapy combined with
 capecitabine and sorafenib in patients with
 advanced KRAS-mutated rectal cancer: a phase I/II
 trial (SAKK 41/08). Eur J Cancer 2018; 89: 82–89.
- 12. Garcia-Aguilar J, Chow OS, Smith DD, *et al.* Effect of adding mFOLFOX6 after neoadjuvant chemoradiation in locally advanced rectal cancer: a multicentre, phase 2 trial. *Lancet Oncol* 2015; 16: 957–966.

- 13. Gollins S, West N, Sebag-Montefiore D, et al. A prospective phase II study of pre-operative chemotherapy then short-course radiotherapy for high risk rectal cancer: COPERNICUS. Br J Cancer 2018; 119: 697–706.
- 14. Bujko K, Wyrwicz L, Rutkowski A, et al. Polish Colorectal Study Group. Long-course oxaliplatinbased preoperative chemoradiation versus 5 × 5 Gy and consolidation chemotherapy for cT4 or fixed cT3 rectal cancer: results of a randomized phase III study. Ann Oncol 2016; 27: 834–842.
- Nilsson PJ, van Etten B, Hospers GA, et al. Shortcourse radiotherapy followed by neo-adjuvant chemotherapy in locally advanced rectal cancer the RAPIDO trial. BMC Cancer 2013; 7: 279.
- De Gramont A, Figer A, Seymour M, et al. Leucovorin and fluorouracil with or without oxaliplatin as first-line treatment in advanced colorectal cancer. J Clin Oncol 2000; 18: 2938– 2947.
- 17. Ryan R, Gibbons D, Hyland JM, *et al.*Pathological response following long-course neoadjuvant chemoradiotherapy for locally advanced rectal cancer. *Histopathology* 2005; 47: 141–146.
- Yoo RN and Kim HJ. Total neoadjuvant therapy in locally advanced rectal cancer: role of systemic chemotherapy. *Ann Gastroenterol Surg* 2019; 3: 356–367.
- Fokas E, Allgäuer M, Polat B, et al. Randomized phase II trial of chemoradiotherapy plus induction or consolidation chemotherapy as total neoadjuvant therapy for locally advanced rectal cancer: CAO/ARO/AIO-12. J Clin Oncol 2019; 37: 3212–3222.
- 20. Erlandsson J, Pettersson D, Glimelius B, *et al.* Postoperative complications in relation to overall treatment time after neo-adjuvant radiotherapy in patients with rectal cancer. *Br J Surg* 2019; 106: 1248–1256.
- 21. Radu C, Berglund A, Pahlman L, *et al.* Short-course preoperative radiotherapy with delayed surgery in rectal cancer a retrospective study. *Radiother Oncol* 2008; 87: 343–349.
- 22. Jin J, Jin J, Tang Y, *et al.* The initial results for a phase III study of short-term radiotherapy plus chemotherapy vs long-term chemoradiotherapy in locally advanced rectal cancer (STELLAR trial). *J Clin Oncol* 2016; 34: e15000.
- 23. Jin J, Liu S, Zhu Y, *et al.* The updated results for the phase 3 study of 5×5 Gy followed by chemotherapy in locally advanced rectal cancer (STELLAR trial). *Int J Radiat Oncol Biol Phys* 2017; 99: E157.

- 24. Capirci C, Valentini V, Cionini L, et al. Prognostic value of pathologic complete response after neoadjuvant therapy in locally advanced rectal cancer: long-term analysis of 566 ypCR patients. *Int J Radiat Oncol Biol Phys* 2008; 72: 99–107.
- 25. Maas M, Nelemans PJ, Valentini V, et al. Longterm outcome in patients with a pathological complete response after chemoradiation for rectal cancer: a pooled analysis of individual patient data. Lancet Oncol 2010; 11: 835–844.
- 26. Martin ST, Heneghan HM and Winter DC. Systematic review and meta-analysis of outcomes following pathological complete response to neoadjuvant chemoradiotherapy for rectal cancer. *Br J Surg* 2012; 99: 918–928.
- 27. Petrelli F, Trevisan F, Cabiddu M, et al. Total neoadjuvant therapy in rectal cancer: a systematic review and meta-analysis of treatment outcomes. Ann Surg 2020; 271: 440–448.
- 28. Habr-Gama A, Sabbaga J, Gama-Rodrigues J, *et al.* Watch and wait approach following extended neoadjuvant chemoradiation for distal rectal cancer: are we getting closer to anal cancer management? *Dis Colon Rectum* 2013; 56: 1109–1117.
- Cercek A, Roxburgh CSD, Strombom P, et al. Adoption of total neoadjuvant therapy for locally advanced rectal cancer. JAMA Oncol 2018; 4: e180071.

Visit SAGE journals online journals.sagepub.com/home/tam

\$SAGE journals