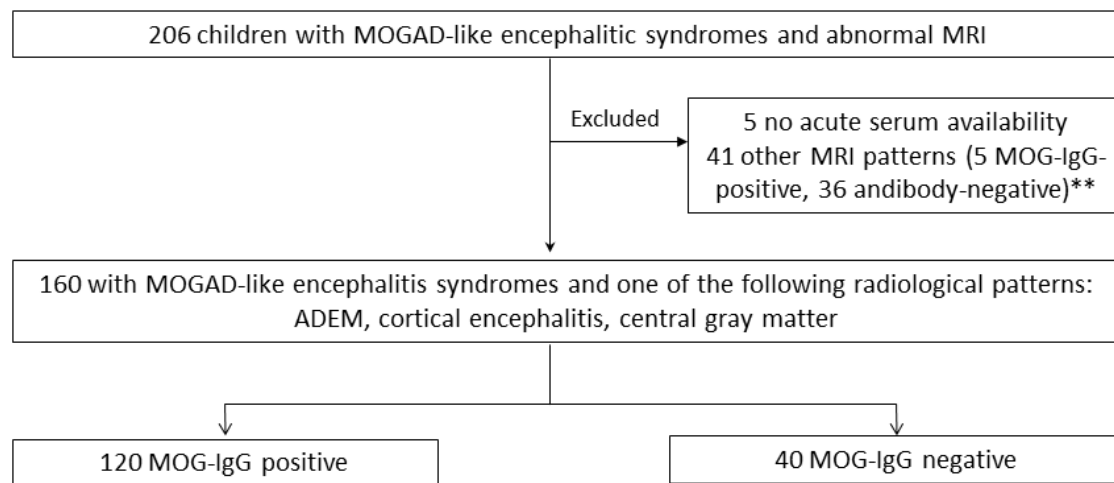




eFigure 1: Flowchart of patient inclusion

*3 most frequent pediatric MOGAD-like encephalitis radiological patterns (ADEM, cortical encephalitis, isolated/predominant central gray matter)²

**Other patterns included: 6 meningeal enhancement only (1 MOG-IgG, 5 antibody-negative); 3 Unifocal lesions (3 MOG-IgG [1 Brainstem, 2 subcortical], 31 antibody-negative [all brainstem or cerebellar]), 1 MOG-IgG with vasculitic-like lesions