Clinical Case Reports

CLINICAL IMAGE

Sudden swelling and redness of the toe

Vera Tengattini 🕞, Michela Magnano, Annalisa Patrizi & Iria Neri

Department of Experimental, Diagnostic and Specialty Medicine, Division of Dermatology, University of Bologna, Bologna, Italy

Key Clinical Message

complications.

Correspondence

Vera Tengattini, Department of Experimental, Diagnostic and Specialty Medicine, Division of Dermatology, University of Bologna, Via Massarenti 1, U.O di Dermatologia, S. Orsola-Malpighi, 40138 Bologna, Italy. Tel:+390516364198; Fax: +390516363091; E-mail: vera.tengattini@hotmail.com

Funding Information

No sources of funding were declared for this study.

Received: 28 November 2016; Revised: 18 April 2017; Accepted: 6 July 2017

Clinical Case Reports 2017; 5(11): 1901-1902

doi: 10.1002/ccr3.1115

An 8-month-old girl with a 2-week history of increasing swelling of her right fourth toe (Fig. 1) associated with irritability. The clinical modification had appeared suddenly, and no foot trauma was reported. The X-ray was normal.

- What would you do next?
- A Remove the crust lesion

The presence of history of redness and swelling of toe in an infant without

history of trauma is typical of hair threat tourniquet syndrome. The

treatment simply involves incision and removal of hair fibers. Physicians should

be aware of this syndrome because early diagnosis and treatment avoid serious

- B Oral amoxicillin/clavulanic acid
- C Topical fusidic acid
- D Program a biopsy

Discussion and Outcomes

The key clinical feature of this case is the presence of history of redness and swelling of toe in an infant without



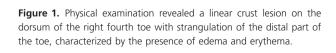

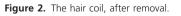

© 2017 The Authors. Clinical Case Reports published by John Wiley & Sons Ltd. This is an open access article under the terms of the Creative Commons Attribution License, which permits use, distribution and reproduction in any medium, provided the original work is properly cited.



Keywords Edema, erythema, fingers, ischemia, toes.



Figure 3. Physical examination after crust removal.

history of trauma. Hair threat tourniquet syndrome is a clinical condition first described by Quinn in 1971 [1]. It is rare and potentially severe acquired surgical emergency usually observed in children due to hair [2]. The circumferential strangulation impairs lymphatic and venous drainage causing edema, arterial occlusion till ischemy, necrosis, and finally autoamputation. In our case, the

crust was gently removed (Fig. 2) and revealed the hair coil (Fig. 3).

Hyperemia and edema regressed after 1 day.

Authorship

VT, MM, AP, IN: all authors, have participated in the work; (1) substantial contributions to conception and design, acquisition of data, or analysis and interpretation of data; (2) drafting the article or revising it critically for important intellectual content; and (3) final approval of the version to be published.

Conflict of Interest

The authors have no conflict of interest to disclose.

References

- 1. Quinn, N. J. Jr. 1971. Toe tourniquet syndrome. Pediatrics 48:145–146.
- El-Kehdy, J., J. Nasr, C. Bitar, C. El-Habr, H. Abi-Rached Megarbane, R. Sammour, et al. 2015. Don't miss this blue toe: hair tourniquet syndrome. J. Eur. Acad. Dermatol. Venereol. 29:191–192.