

# Curcuma longa Extract Exerts a Myorelaxant Effect on the Ileum and Colon in a Mouse Experimental Colitis Model, Independent of the Anti-Inflammatory Effect

Rita Aldini<sup>1</sup>\*, Roberta Budriesi<sup>2</sup>\*, Giulia Roda<sup>3</sup>\*, Matteo Micucci<sup>2</sup>, Pierfranco Ioan<sup>2</sup>, Antonia D'Errico-Grigioni<sup>4</sup>, Alessandro Sartini<sup>3</sup>, Elena Guidetti<sup>3</sup>, Margherita Marocchi<sup>3</sup>, Monica Cevenini<sup>3</sup>, Francesca Rosini<sup>4</sup>, Marco Montagnani<sup>3</sup>, Alberto Chiarini<sup>2</sup>, Giuseppe Mazzella<sup>3</sup>

1 Ospedale Policlinico S.Orsola and Dipartimento di Scienza dei Metalli, Elettrochimica e Tecniche Chimiche, Università degli Studi di Bologna, Bologna, Italy,
2 Dipartimento di Scienze Farmaceutiche, Università degli Studi di Bologna, Bologna, Italy, 3 Dipartimento di Medicina Clinica, Università degli Studi di Bologna,
Ospedale Policlinico S. Orsola, Bologna, Italy, 4 Dipartimento di Medicina Interna, dell'Invecchiamento e Malattie Nefrologiche, Università degli Studi di Bologna;
Ospedale Policlinico S. Orsola, Bologna, Italy

#### **Abstract**

**Background:** Curcuma has long been used as an anti-inflammatory agent in inflammatory bowel disease. Since gastrointestinal motility is impaired in inflammatory states, the aim of this work was to evaluate if *Curcuma Longa* had any effect on intestinal motility.

*Methods:* The biological activity of Curcuma extract was evaluated against Carbachol induced contraction in isolated mice intestine. Acute and chronic colitis were induced in Balb/c mice by Dextran Sulphate Sodium administration (5% and 2.5% respectively) and either Curcuma extract (200 mg/kg/day) or placebo was thereafter administered for 7 and 21 days respectively. Spontaneous contractions and the response to Carbachol and Atropine of ileum and colon were studied after colitis induction and Curcuma administration.

Results: Curcuma extract reduced the spontaneous contractions in the ileum and colon; the maximal response to Carbachol was inhibited in a non-competitive and reversible manner. Similar results were obtained in ileum and colon from Curcuma fed mice. DSS administration decreased the motility, mainly in the colon and Curcuma almost restored both the spontaneous contractions and the response to Carbachol after 14 days assumption, compared to standard diet, but a prolonged assumption of Curcuma decreased the spontaneous and Carbachol-induced contractions.

**Conclusions:** Curcuma extract has a direct and indirect myorelaxant effect on mouse ileum and colon, independent of the anti-inflammatory effect. The indirect effect is reversible and non-competitive with the cholinergic agent. These results suggest the use of curcuma extract as a spasmolytic agent.

Citation: Aldini R, Budriesi R, Roda G, Micucci M, Ioan P, et al. (2012) Curcuma longa Extract Exerts a Myorelaxant Effect on the lleum and Colon in a Mouse Experimental Colitis Model, Independent of the Anti-Inflammatory Effect. PLoS ONE 7(9): e44650. doi:10.1371/journal.pone.0044650

Editor: Daniel S. Sem, Concordia University Wisconsin, United States of America

Received May 17, 2012; Accepted August 6, 2012; Published September 12, 2012

**Copyright:** © 2012 Aldini et al. This is an open-access article distributed under the terms of the Creative Commons Attribution License, which permits unrestricted use, distribution, and reproduction in any medium, provided the original author and source are credited.

Funding: This work was supported by grants from Fondazione del Monte di Bologna e Ravenna and from Alisal (Mazz100136- 2010). ALISAL is a project supported by the MINISTERO DELLE POLITICHE AGRICOLE, ALIMENTARI E FORESTALI, with D.M. 11008/7303/10, dated 17/05/2010. The title of the project is: Miglioramento delle proprietà igienico-sanitarie, salutistiche e funzionali di commodity per l'alimentazione dell'uomo e/o degli animali (Improvement of sanitary properties, healthy and functional food commodities for human and/or animals). Prof. Mazzella was supported with materials, reagents, animals. The funders had no role in study design, data collection and analysis, decision to publish, or preparation of the manuscript.

Competing Interests: The authors have declared that no competing interests exist.

- \* E-mail: rita.aldini@unibo.it (RA); roberta.budriesi@unibo.it (RB)
- 9 These authors contributed equally to this work.
- ¤ Current address: Mount Sinai Hospital, New York, New York, United States of America

# Introduction

Ulcerative colitis (UC) and Crohn's disease (CD) are chronic inflammatory conditions of the intestinal tract: they are the consequence of environmental influences, genetic disorders, intestinal microbiota alterations, leading to an abnormal immune response with inflammation [1,2]. A combination of all these factors is probably necessary for clinical expression of the disease [3]. Although the inflammation may remain limited to certain

gastrointestinal segments, the function of the whole tract is altered [4,5,6]. Intestinal motility has been reported to be impaired in patients with Inflammatory Bowel Disease (IBD) [7,8]. Inflammation is associated with decreased colonic mixing and haustra formation, but increased propulsive motility, leading to diarrhea [9]. The physiopathology of dysmotility in IBD has not been completely elucidated: a selective hyperactivity 10] of the non-adrenergic, non-cholinergic inhibition has been documented in

human colon. Disruption in intracellular Ca2+ mobilization and signaling [11], defective norepinephrine release [12], impairment of the protease-activated receptor 2 [13], defective inhibitory neuron dependent relaxation in the colon [14] have been reported in the experimental animal. Conventional therapy for IBD is hampered by toxicity, intolerance or slow onset of action [15]. Recently, anti-tumour necrosis factor alpha and other biologic agents have been introduced [3,16–18], but their safety in long term treatment has not been proved jet. Therefore, the use of natural substances with no side effects, though not so powerful effective as drugs so far employed, is encouraged, at least in the prevention and in the maintenance of remissions of IBD. Unfractionated or low-molecular-weight heparin, omega-3 polyunsaturated fatty acids, microbes and microbial products are currently under investigation [3].

Curcuma longa (turmeric) is a perennial herb, cultivated in the Southeast Asia [19]. In traditional medicine it has been used for centuries due to its antitumor, antimicrobial, anti-inflammatory, antioxidant properties and it presents acethylcholinesterase inhibitory activity [20–25].

Turmeric chemicals include curcumin (the primary constituent responsible for its yellow color), demethoxycurcumin, and bisdemethoxycurcumin, as well as volatile oils, sugars, proteins, and resins, curcumin (1,7-bis[4-hydroxy-3-methoxyphenyl]-1,6heptadiene-3,5-dione) being the most studied compound [26]. The anti-inflammatory activity of curcumin has been investigated in various in vitro and in vivo studies [27–30]. In the experimental animal a turmeric extract has been shown to prevent the development of Trinitrobenzene Sulfonic Acid (TNBS)-induced colitis [28,31-33] through the inhibition of signal transduction pathways critical to inflammatory responses, such as AP-1, protein kinase C, and NF- $\kappa$ B [34,35–37]. Moreover, it has been shown to prevent inflammation through blockage of NF-κB in the mucosa in Dextran Sodium Sulphate (DSS) induced chronic colitis [38] and to inhibit immunostimulatory functions of dendritic cells by blocking MAPKs and NF-κB activation [39]. In addition, Curcuma, in a randomized, double-blind, placebo-controlled trial, has been shown to be effective and safe in maintaining ulcerative colitis remission, and to decrease active oxygen species production [30]. So far, many data are available about Curcuma longa antiinflammatory properties, but little and conflicting information is available about the effect of Curcuma longa on intestinal motility [40-42]. The wide clinical use of Curcuma longa as an antiinflammatory agent in IBD and its empiric use in diarrhea in eastern countries prompted the present investigation in order to evaluate whether Curcuma exerts some myorelaxant effect on intestinal ileal and colonic motility in healthy intestinal segments, whether this effect, if any, is also observed in DSS induced acute and chronic experimental colitis, and, finally, whether this effect is independent of the anti-inflammatory effect.

#### **Methods**

## **Animals**

One hundred thirty male Balb/c mice (8 weeks old, 25–30 g b.w.) (Charles Rivers Laboratories, Calco, LC, Italy) were enrolled: a higher number of animals than required were recruited in order to compensate for the drops out in the course of the experiments, due to the severity of colitis compelling to stop the experiments, according to the Recommendations of the Ethical Committee of the University of Bologna for Animal Experiments. The animals were kept at constant light/dark cycling and constant room temperature of 22°C. They were fed the usual commercial diet and were allowed water *ad libitum*.

Mice were divided into 5 groups: a first group of healthy animals (n 15) was used as donors of intestinal segments in order to evaluate the in vitro effect of Curcuma extracton intestinal motility parameters by antagonism of Carbachol-induced contraction in isolated ileum and distal colon. In a second and a third group of animals Dextran Sodium Sulphate (DSS) (MP Biomedicals, Solon; OH, USA; m.w. 36.000-50.000) chronic (n 50) and acute(n 25) colitis (see below) respectively were induced and the effect of DSS on the Disease Activity parameters and intestinal motility were evaluated. After colitis induction, Curcuma extract was orally administered (200 mg/kg b.w./day) and, at fixed time intervals, (see below), the Disease Activity parameters and intestinal motility were evaluated. A fourth group of animals (n 14) was used as controls and a fifth group of mice (n 6) were used as Curcuma fed control, after oral administration of Curcuma over seven days. For all groups of animals, intestinal histology, spontaneously and Carbachol-induced motility were assessed. The effect of Atropine in Carbachol-induced contraction was also studied in order to get more insights into the mechanism of action of Curcuma extract on the ileal and colonic contraction.

**Study protocol.** *In vitro studies.* The in vitro effect of curcuma was evaluated on isolated mice ileum and distal colon segments.

In vivo studies. Chronic colitis: chronic colitis was induced in mice by oral administration of DSS (2.5%, w/v) in drinking water (see Text S1). Throughout the period, the animals were fed the usual commercial diet. After 52 days colitis induction, mice were divided into two groups: one group was switched to a Curcuma (200 mg/Kg b.w.) (Indena, Milan, Italy) added diet, the other continued the usual diet. Throughout the experiment, the Disease Activity Index (DAI) was evaluated. After colitis induction and after 7, 14, 21 days of either Curcuma extract added diet (200 mg/kg/b.w.) or standard diet administration, 6 mice of each group were sacrificed and the following parameters were evaluated: colon length, intestinal histology and motility. Acute colitis: acute colitis was induced in mice, by addition of DSS (5% w/v) in the drinking water for 7 days. After this period, the mice were randomly allotted to two groups, one group continued the standard usual diet, the other was switched to a diet similar to the previous but added with Curcuma (200 mg/kg b.w.); after 7 days, the animals were sacrificed. The same parameters as in the previous group were recorded. Control animals. 14 mice were studied as controls and the same parameters as above reported were evaluated.

**Curcuma fed controls.** 6 mice were fed Curcuma added diet over 7 days and thereafter sacrified and similarly studied. A schematic representation of the study is reported in Figure 1.

## **DSS Colitis Induction**

Acute and chronic colitis were induced by DSS administration according to Wirtz [43] (see Text S1). The chronic colitis model has been shown to induce a long lasting colonic inflammation in mice [43].

## Assessment of Colitis

**Evaluation of disease activity index (DAI )and colon length.** Disease Activity Index (DAI) was calculated for each animal as described by Fitzpatrick et al. [44]. The colon was individuated as the segment between the ileo-cecal valve and the rectum and the length was measured (see Text S1 and Table S1).

## Curcuma Extract Administration

Mice were on a 4RF21diet (Mucedola S.r.l., Milan, Italy). The 4RF21 complete food was added with Curcuma (Indena Spa, Milan, Italy) extract at a final concentration of 1 g/kg. The

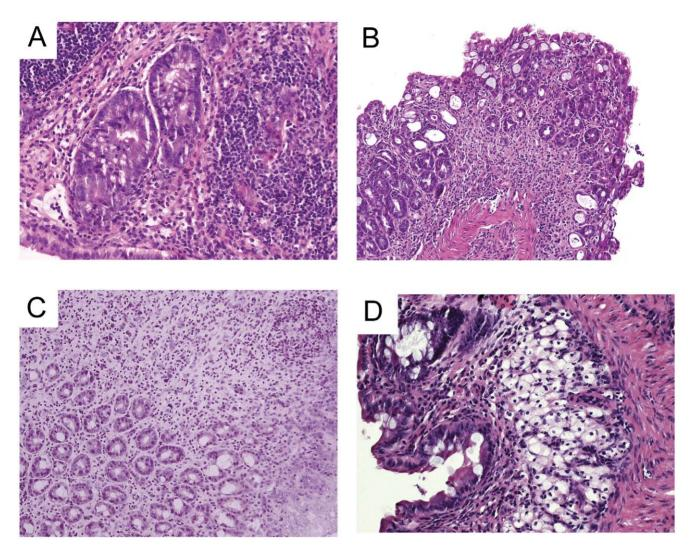

Figure 1. Photomicrographs of hematoxylin and eosin staining of Colon sections from DSS (5%w/v over 7 days) treated mice, before(a) and after 7 days Curcuma extract administration (b) and from DSS (2.5%,w/v, three cycles over 52 days) (c) and after 21 days Curcuma extract administration (d). (a) Intestinal mucosal with edema and marked/moderate acute inflammation composed by neutrophils, lymphocites and plasmacells. The intestinal glands show moderate regenerative hyperplasia.(H&E 10×). (b) Moderate mucosal inflammation composed by lymphocytes and some neutrophils; the intestinal glands show mild regenerative hyperplasia. (H&E 5×). (c) Chronic colitis. The mucosa shows a chronic infiltrate composed by lymphocytes and plasmacells. The glands show mild regenerative hyperplasia. (H&E 5×). (d) Intestinal mucosal with mild inflammation composed by lymphocytes, plasmacells and rare neutrophils. The submucosa shows many foam macrophages (H&E 20×). doi:10.1371/journal.pone.0044650.g001

delivery form of Curcuma used in the present study is a patented formulation of Curcumin (Free Curcumin; Curcuminglucuronide; Curcuminsulphate), a dietary phenolic, with soylecithin. The two compounds form a non-covalent adduct in a 1:2 weight ratio, and

two parts of microcrystalline cellulose are then added to improve formulation (www.phytosomes.info).

The chemical preparation was proved to be 18–22% pure by HPLC total curcuminoids content. Each mouse received 200 mg/

Table 1. Histological score.

Grade	Morphological features	
0	No inflammatory infiltration of neutrophyls and eosinophils in the lamina propria.	
1	Mild and focal infiltrate of neutrophils and eosinophils in the lamina propria with mild crypt aggression.	
2	Moderate infiltrate of neutrophils and eosinophils in the lamina propria with moderate crypt aggression.	
3	Marked and diffuse infiltrate of neutrophils and eosinophils in the lamina propria with marked crypt aggression.	

doi:10.1371/journal.pone.0044650.t001

**Table 2.** Histological score of inflammatory damage of the colon in mice after acute and chronic DSS induced colitis and after curcuma extract (200 mg/kg/day) or standard diet administration: range of 6 animals.

		Histological Grading				
		After colitis induction	After 7 days	After 14 days	After 21 days	
Controls		0	0	0	0	
Acute colitis	followed by standard diet	3–3	2–3			
	followed by curcuma extract	3–3	1–2			
Chronic colitis	followed by standard diet	3–3	2–3	2–3	2–2	
	followed by curcuma extract	2–3	2–2	1–2	0–1	

The histological score was performed by blind pathology to the study design. doi:10.1371/journal.pone.0044650.t002

kg per day, i.e. the human equivalent dose for mice [45] (see Text S1).

Ethics statement. The work has been conducted according to relevant National and International Guidelines. All experiments were conducted in conformity with the Public Health Service Policy on Humane Care and use of Laboratory Animals and approved by the Ethical Committee of the University of Bologna(PR 22.03.10). The animals were kept at constant temperature, light/dark cycle. Whenever a mouse gave signs of discomfort, the experiment was interrupted and the animal was switched to plain water and the usual commercial diet and excluded from the study.

# **Experimental Procedure**

Twenty four hours before the experiments, food was withdrawn and water was maintained *ad libitum*. The animals were sacrificed by cervical dislocation. The abdomen was opened by median laparotomy and exposed. A portion of jejunum, immediately after the Treitz was removed (1.5 cm) and retained for histological examination. A 1.5 cm length segment of the terminal ileum, immediately proximal to the ileo-cecal valve and a 2.5 cm region of the distal colon were identified, slightly cleaned with Krebs solution to remove fecal residues and dissected into two parts: one part was placed in 10% formalin for subsequent histological analysis, a second was retained for immediate in vitro motility

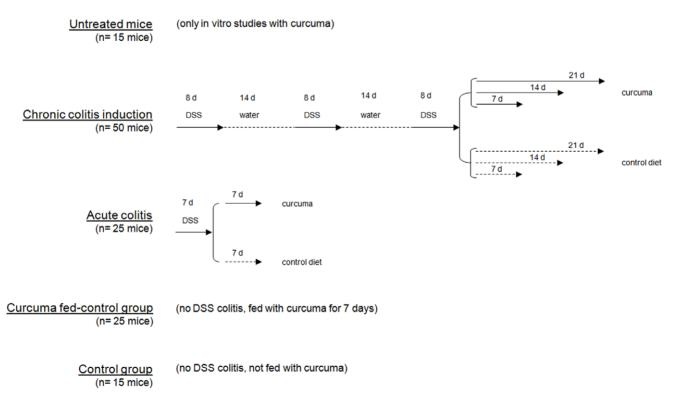

Figure 2. A schematic representation of the experimental design. doi:10.1371/journal.pone.0044650.g002

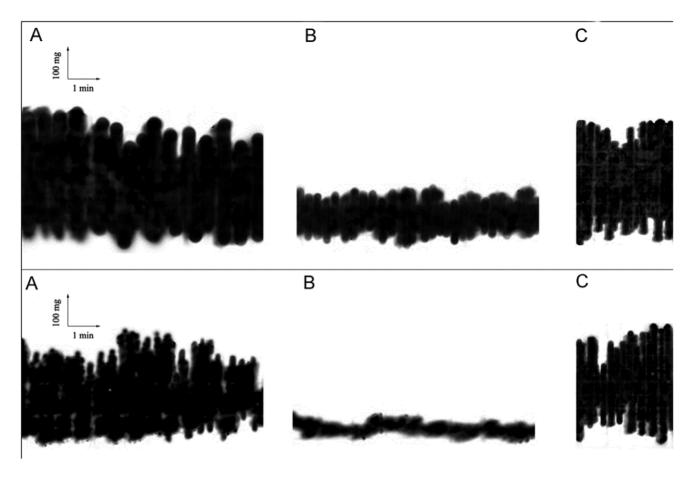

**Figure 3. Inhibition of spontaneous motility of ileum (upper panel) and colon (lower panel) by curcuma extract.** The segments were suspended in organ baths containing gassed warm Krebs solution under a load of 1 g maintained at 37°C. Tension changes in longitudinal muscle length were recorded. In control conditions (a), after curcuma extract additioned medium (b) and after washing (c). For details see Methods section. doi:10.1371/journal.pone.0044650.g003

studies (see below). Stools were analyzed for consistency and blood traces.

# Histology

The sections of ileum and colon specimens were preserved in 10% neutral buffered formalin for about 48 hours and routinely processed. Five micron sections were cut and stained with Haematoxylin and Eosin (H&E). The histological preparations were examined histologically on a blinded basis.

**Histological grading.** Acute colitis is characterised by intense inflammatory cell infiltrate, crypt abscesses, mucin depletion, and surface ulceration, that are the main histological features of acute activity. The hallmark is the presence of neutrophils and eosinophils infiltrating lamina propria and crypt epithelium.

Chronic colitis is characterized chronic inflammatory cells, plasma cells and lymphocytes in the lamina propria, distortion of the normal architecture of colonic mucosa, including crypts branching and regeneration. These morphological features induce a variety of altered shapes and sizes of crypts and changes in surface contours. Basal accumulation of lymphocytes and plasma cells with hyperplasia of lymphoid tissue probably represents an early immunologic manifestation of the underlying disease.

Therefore, according to the amount of acute and chronic inflammatory cell infiltrate in colon and in small bowel slides colitis was classified in four grades as reported in Table 1.

#### **Functional Studies**

The animals were sacrificed by cervical dislocation, and the organ (ileum and distal colon) required was set up rapidly under a suitable resting tension in 15 mL organ bath containing appropriate physiological salt solution (PSS) consistent warmed (see below) and buffered to pH 7.4 by saturation with 95%  $\rm O_2$ –5%  $\rm CO_2$  gas.

**Mouse ileum.** The terminal portion of ileum (immediately proximal to the ileo-caecal junction) was cleaned, and segments 1 cm long of ileum were set up under 1 g tension at 37°C in organ baths containing Tyrode solution of the following composition (mM): NaCl, 145; KCl, 2.6; CaCl<sub>2</sub>·2H<sub>2</sub>O, 1.5;  $MgCl_2 \cdot 6H_2O$ , 0.73;  $NaH_2PO_4 \cdot 2H_2O$ , 0.33;  $NaHCO_3$ , 4.8; glucose, 11.1 [46]. Each segments was set up under 1 g tension in the longitudinal direction along the intestinal wall. Tissue were allowed to equilibrate for at list 30 min during which time the bathing solution was changed every 10 min. Concentrationresponse curves were constructed by cumulative addition of the agonist Carbachol (CCh). The concentration of agonist in the organ bath was added only after the response to the previous addition had attained a maximal level and remained steady. Contractions were recorded by means of displacement transducer (FT. 03, Grass Instruments, Quincy, MA) using Power Lab software (ADInstruments Pty Ltd, Castle Hill, Australia). In all cases, parallel experiments in which tissues did not receive any antagonist were run in order to check any variation in

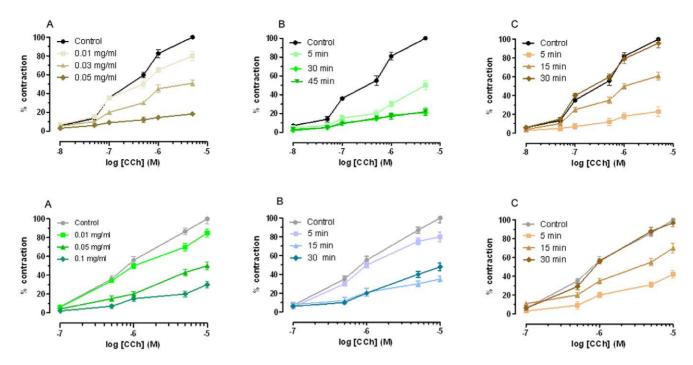

Figure 4. Effect of curcuma extract on carbachol-induced contraction in isolated mouse ileum (A) and distal colon (B). a) Cumulative concentration-response curves were obtained before and after exposure to curcuma extract for 30 min. Each point is the mean  $\pm$  SEM (n=3-5). b) Time course of curcuma extract effect on Carbachol-induced contraction in isolated mouse ileum (A) or distal colon (B) (100%). Cumulative concentration-response curves were obtained before and after exposure to curcuma extract (0.05 mg/mL) for 5, 30 and 45 min. Each point is the mean  $\pm$  SEM (n=3-5). c) Time course of curcuma extract (0.05 mg/mL) on carbachol-induced contraction in isolated mouse ileum (A) and distal colon (B). Cumulative concentration-response curves were obtained before and after exposure to curcuma extract (0.05 mg/mL) and following 5, 30 and 60 min washing. Data are the mean  $\pm$  SEM (n=3-5). Where error bars are not shown, these are covered with the point itself. doi:10.1371/journal.pone.0044650.g004

sensitivity. Concentration—response curves to agonist were obtained at 30 min intervals, the first one being discarded and the second one used as control. A new concentration-response curve to agonist was obtained following incubation with the antagonist (Atropine or Curcuma extract). Tension changes were recorded isotonically.

Mouse distal colon. A segment of about 2 cm of the distal colon was transected, rinsed with Krebs solution of the following composition (mM): NaCl, 119; KCl, 4.5; CaCl<sub>2</sub>, 2.5; MgSO<sub>4</sub>·7H<sub>2</sub>O, 2.5; KH<sub>2</sub>PO<sub>4</sub>·2H<sub>2</sub>O, 1.2; NaHCO<sub>3</sub>, 25; glucose, 11.1; the mesenteric tissue was removed. The segments were suspended in organ baths containing gassed warm Krebs solution under a load of 1 g maintained at 37°C. Tension changes in longitudinal muscle length were recorded. Tissues were allowed to equilibrate for at least 30 min during which time the bathing solution was changed every 10 min. Concentration-response curves to agonist Carbachol (CCh) were recorded isotonically and obtained at 30 min intervals, the first one being discarded and the second one taken as control. Following incubation with the antagonists (Atropine or Curcuma extract), a new concentrationresponse curve to agonist was obtained. Longitudinal muscle contractions were recorded isotonically by the mean of force displacement transducer (FT 03, Grass Instruments, Quincy, MA) using Power Lab software (ADInstruments Pty Ltd, Castle Hill, Australia). In all cases, parallel experiments in which tissues did not receive any antagonist were run in order to check any variation in sensitivity.

## Statistical Analysis

**Determination of Dissociation Constants.** Functional activity of CCh and antagonism of Atropine and Curcuma

extract vs CCh induced contraction, was determined in gut segments. The biological results of agonist CCh was expressed as pEC<sub>50</sub> values. pEC<sub>50</sub> values represent the  $-logEC_{50}$ . EC<sub>50</sub> values are the means  $\pm$  SE of at least four independent experiments and were calculated by a non-linear regression curve-fitting computer program [47].

In functional experiments, dose ratios at the EC<sub>50</sub> values of the agonist were calculated at three to five antagonist concentrations, and each concentration was tested from two to four times. The results are expressed as  $pA_2$  values [48,49]. Data are presented as means  $\pm$  SE of n experiments. Differences between mean values were tested for significance by Student's t-test. P value less than 0.05 was considered significant.

The antagonism activity to CCh of curcuma extract was estimated by determining the concentration of the noncompetitive antagonist that inhibited 50% of the maximum response to the agonist. Three different antagonist concentrations were used and each concentration was tested at least three times. A pharmacological computer program was used to analyze data [49]. It was always verified that  $EC_{50}$  values for the agonist in tissues receiving only the solvent were not significantly different (P>0.05) from control values. In other cases experiments were discarded. Figures were created using GraphPad software [50].

#### Materials

Carbachol, Atropine and all chemicals were obtained from Sigma (St. Louis, MO, USA). Curcuma was gently supplied by Indena (Indena Spa, Milan, Italy).

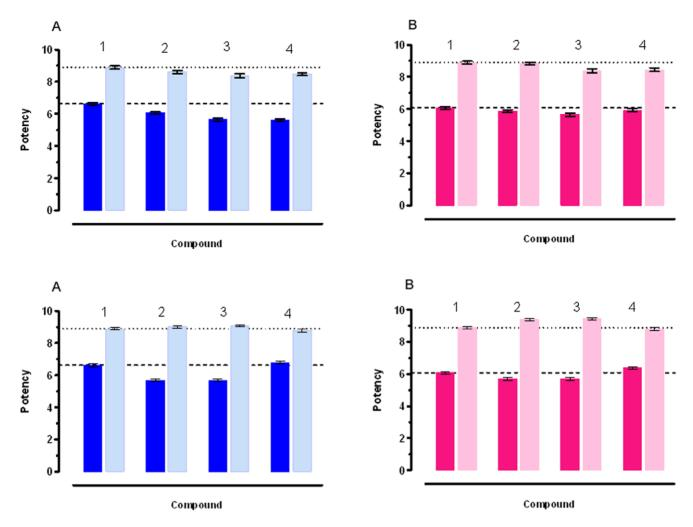

Figure 5. Potency of CCh (pEC<sub>50</sub>) (dark blu) and atropine (pA<sub>2</sub>) (light blu) on ileum (a) and on distal colon (red) and (pink) respectively. (1): control mice. (2): mice with acute DSS induced colitis; (3): acute colitis mice fed the usual diet over 7 days after stopping DSS; (4): acute colitis mice fed curcuma over 7 days after stopping DSS. The dashed line shows the control values for CCh pEC<sub>50</sub>. The dotted line shows the control values for Atropine pA<sub>2</sub>. When error bar are not shown these are covered by the point itself. The contraction induced by Carbachol and the antagonistic effects of Atropine were used as reference. In healthy animals Carbachol is by 3.55 times more potent on the ileum than on the colon. Atropine presents similar antagonistic activity on both tissues: these data have been used as a comparison with the effect of Carbachol and Atropine on tissues from acute colitis animals. Carbachol pEC<sub>50</sub> decreased by 3.80 times in the ileum and 1.58 times in the colon and Atropine pA<sub>2</sub> was reduced by 1.86 and 1.12 times respectively in the ileum and the colon, compared with the corresponding intestinal segments of control mice. Curcuma administration improved the response to Carbachol in the colon, but not in the ileum, also if it did not completely restore the normal values. doi:10.1371/journal.pone.0044650.g005

# Results

Induction of Acute and Chronic colitis Assessment of Acute and Chronic Colitis and Evaluation of the Response to Curcuma Extract (see Text S1)

**Histological parameters.** the histological score is reported in Table 2. Both the ileum and the distal colon of the control mice demonstrated a very mild lymphocytic infiltration, typical for the "physiological inflammation" observed in murine intestine under normal conditions [51].

Acute DSS-induced colitis is characterized by histological findings such as severe edema, infiltration of inflammatory cells with granulocytes into both the mucosa and the submucosa, with destruction of the epithelial cells: seven days after withdrawal of DSS, the histological analysis indicated that the severity of colitis was higher in DSS-treated mice assuming standard diet compared to Curcuma treated mice. In chronic DSS induced colitis, chronic

inflammatory cells sometimes with mild neutrophil infiltrate were present in the mucosa and submucos; in some cases we observed a mild epithelial aggression. Twenty days after suspension of DSS, Curcuma extract administration improved the histological findings compared to the standard diet control group (Figure 2). Not any pathological alterations were found in the duodenum and jejunum.

**Colon length and Disease Activity Index (DAI).** the results are reported respectively in Figure S1, S2 and S3.

#### **Functional Studies**

**Spontaneous motility in ileum and colon.** In control mice, spontaneous contractions in the ileum and colon were constant in amplitude and frequency. The ileal and colonic contractions in basal conditions were considered as 100% and the contractions in pathological conditions were compared with the control motility. In vitro curcuma extract inhibited the spontaneous

**Table 3.** Agonist (carbachol) and antagonist (atropine) affinities expressed as pEC<sub>50</sub> or pA<sub>2</sub> respectively on the isolated mice ileum and distal colon of control mice and mice fed Curcuma extract over seven days.

			Standard Diet <sup>a</sup>	CurcumaExt <sup>b</sup>
ileum	CCh	pEC <sub>50</sub> <sup>c</sup>	6.63±0.04	6.40±0.03
	Atropine	$pA_2^d$	8.89±0.03	9.16±0.02
colon	CCh	pEC <sub>50</sub> <sup>c</sup>	6.08±0.01	6.00±0.01
	Atropine	$pA_2^d$	8.89±0.01	9.47±0.02

<sup>a</sup>Tissues from healthy mice fed standard diet over seven days. <sup>b</sup>tissues from healthy mice fed Curcuma extract over seven days. <sup>c</sup>pEC<sub>50</sub> =  $-\log$  EC<sub>50</sub>. EC<sub>50</sub> values are the means  $\pm$  SE of at least four independent experiments and were calculated by a non linear regression curve-fitting

computer program (47).  $^{\rm d}pA_2$  values  $\pm$  SE were calculated from Schild plots [48] constrained to slope – 1.0 [49]).  $pA_2$  is the positive value of the intercept of the line derived by plotting log (DR –1) vs log [antagonist]. The log (DR –1) was calculated from three different antagonist concentrations, and each concentration was tested from four to six times. Dose-ratio (DR) values represent the ratio of the potency of the agonist carbachol (EC<sub>50</sub>) in the presence of the antagonist and in its absence. Parallelism of concentration–response curves was checked by linear regression, and slopes were tested for significance (p<0.05).

doi:10.1371/journal.pone.0044650.t003

intestinal contraction by 100% both in ileum and colon (Figure 3). In vivo, when orally administered over one week to healthy mice, the spontaneous motility in the ileum and colon was reduced by 30%; the contractions were constant in frequency and amplitude. In acute colitis, intestinal motility was increased by 230% in the ileum; the contractions were highly irregular in amplitude and frequency; they were reduced by 100% in the colon; Curcuma extract administration over one week to mice reduced the by 50% the spontaneous contraction in ileum without any significant effect on the colon, while standard diet administration did not modify significantly ileal and colonic contractions. In chronic DSS colitis, spontaneous contractions increased by 400% and 300% respectively in the ileum and colon. They were of irregular amplitude and frequency. Seven days after curcuma administration, a partial normalization was observed in both the ileum and the colon; 14 days after Curcuma administration the basal ileal and colonic motility were normalized and were of constant amplitude and frequency. A longer administration (21 days) inhibited the basal spontaneous activity of the ileum and colon. Standard diet administration did not substantially modify the intestinal basal motility since only a partial recovery was observed with time.

**Response to Carbachol and Atropine.** Curcuma extract effect on isolated ileum and colon. Initially we have evaluated the antispasmodic activity of Curcuma longa Linn Extract from rhizomes on ileum and distal colon. Experiments performed in mice ileum and colon showed that Curcuma extract inhibited the maximum response to Carbachol in a non-competitive manner. These results show that the extract produce a smooth muscle relaxation effect on mice ileum and colon, as previously described for Guinea Pig [42]. Furthermore, this blockade was reversed after 30 min tissue washing (Figure 3). The IC<sub>50</sub> value for Curcuma extract was 0.03 mg/ml in ileum and 0.04 mg/min distal colon respectively (Table S2). In both cases, the agonist activity was comparable.

Effect of Carbachol and Atropine on ileum and colon from control mice. In order to evaluate the effects of Curcuma extract on the intestinal muscular layers of ileum and colon, we have used as reference the contraction induced by Carbachol and the antagonistic effects of

Atropine. Figure 4 reports Carbachol pEC $_{50}$  and Atropine p $A_2$  on ileum and colon respectively.

As it can be observed (for data see Table S3), Carbachol is by 3.55 times more potent on the ileum than on the colon. Atropine presents similar antagonistic activity on both tissues: these data have been used as a comparison with the effect of Carbachol and Atropine on tissues from DSS treated animals (acute and chronic colitis) and after Curcuma extract or placebo administration.

## Functional Study in DSS Mice Smooth Muscle

**Acute colitis.** Acute colitis was induced with DSS (5%, w/v) over 7 days in the drinking water, after which one group went on assuming the usual commercial diet, the other was switched to curcuma (200 mg/kg/day) added diet for 7 days.

Carbachol induced contraction was reduced: in fact Charbacol pEC<sub>50</sub> decreased by 3.80 times in the ileum and 1.58 times in the colon compared to the respective control intestinal segments (Figure 5; for data see Table S4). Similarly, the effect of Atropine was decreased:  $pA_2$  was reduced by 1.86 and 1.12 times respectively in the ileum and the colon, compared with the corresponding intestinal segments of control mice. Both the effects were stronger in the ileum than in the colon: This finding is at variance with the histological damage, which is limited to the colon, resembling the histopathological features of UC. Seven days Curcuma extract administration improved the response to Carbachol in the colon, but not in the ileum, both in comparison with the response of colon from mice with acute disease and mice assuming control diet, also if it did not completely restore the normal values. The response to Atropine was decreased both in the Curcuma added diet group and in the controls. In the ileum, Curcuma extract administration did not even partially restore the response to Carbachol and Atropine.

In order to evaluate whether Curcuma extract had any effect on normal intestine and compare it, if any, with the effect of Curcuma on the intestine from mice with DSS induced acute colitis, we have administered Curcuma extract over 7 days to control mice. As shown in Table 3, Curcuma extract, when added to diet decreased the response to Carbachol in the ileum, by 1.69 and in the colon, by 1.20, while it increased in both the response to Atropine. As it can be observed, the effect was greater in the ileum.

**Chronic colitis.** Chronic colitis was induced in mice with DSS (2.5%w/v), three "8 days" cycles, with plain water between, for a total of 52 days, after which one group continued the control diet for 7 days, the other was switched to curcuma (200 mg/kg/day) over 7 days. After colitis induction, animals were either switched to curcuma extract administration or continued the usual diet. They were then sacrificed after 7, 14, 21 days and the two groups of animals were compared (Figure 6; for data see Table S5).

#### Discussion

Scanty data are available in literature about the effect of Curcuma on intestinal motility. In healthy humans, an indirect evidence that Curcuma activates bowel motility has been produced by hydrogen breath [40]. On the contrary, Curcuma increases intestinal transit time in albino rats and ileal motility in Guinea Pig, consistently with the traditional use of curcumin in disorders of altered intestinal motility [41–42]. The use of turmeric as an anti-inflammatory agent in IBD and the traditional empiric use of Curcuma as an antidiarrheal symptomatic drug in functional disorders of the gastrointestinal tract suggested an effect on intestinal motility.

The GI tract function is under neural control, extrinsic autonomic nerves influencing the activity of enteric neurons

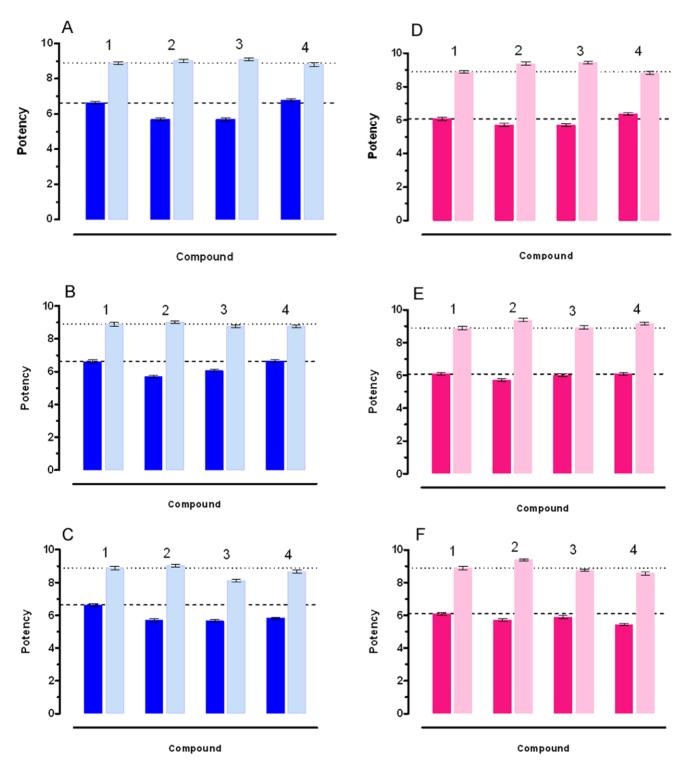

Figure 6. Potency of CCh (pD<sub>2</sub>) and Atropine (pA<sub>2</sub>) on the ileum (a, b, c) and on the colon (d, e, f) from mice with chronic colitis. 1: control mice, 2: chronic DSS induced colitis, 3: DSS chronic colitis mice assuming standard diet over 7 (a) 14 (b) and 21 (c) days after stopping DSS; 4: DSS chronic colitis mice assuming curcuma extract over 7 (a), 14 (b) and 21 (c) days after stopping DSS. The dashed line shows the control values for CCh pEC<sub>50</sub>. The dotted line shows the control values for Atropine pA<sub>2</sub>. When error bar are not shown these are covered with the point itself Carbachol. The contraction induced by Carbachol and the antagonistic effects of Atropine were used as reference. In healthy animals Carbachol is by 3.55 times more potent on the ileum than on the colon. Atropine presents similar antagonistic activity on both tissues: these data have been used as a comparison with the effect of Carbachol and Atropine on tissues from chronic colitis animals. After induction of chronic colitis, Charbacol pEC<sub>50</sub> decreased by 8.71 times in the ileum and 2.34 times in the colon and Atropine pA<sub>2</sub> was increased by 1.35 and 3.09 times in the ileum and the colon respectively, compared with the corresponding intestinal segments of control mice. Curcuma administration improved the response to Carbachol in the ileum by 9.12 times and by 2.45 times in the colon after 14 days administration; Atropine pA<sub>2</sub> was decreased by 1.78 and 1.66 respectively in the two intestinal segments.

doi:10.1371/journal.pone.0044650.g006

located within the wall of the gut [52,53]. Although the inflammation in IBD occurs in discrete regions of the gastrointestinal tract, the ensuing functional alterations, among which altered motility, are not limited to the inflamed segments [54,55] and a reduced sympathetic regulation in uninflamed intestinal tracts has been demonstrated [12]. The development of intestinal dysmotility may in turn result in abnormal growth of intestinal microflora, subsequently inducing a translocation of bacteria or bacterial products through the impaired mucosal barrier [56].

In humans, it is under debate whether IBD is associated with hyper or hypomotility [7,8,57]. Reduced haustra formation, but increased colonic propulsive motility and diarrhea seem to be present [58,59]. DSS colitis shares clinical and histopathological features of UC and reproduces a model of chemically driven colitis, where the damage of the epithelium is related to inflammation without an immune component. In our system, this model represents a good way to induce inflammation in the colon and to study its effect on motility. Conflicting data exist about the effect of DSS on intestinal motility in the experimental animal. Spontaneous phasic contractions and Carbachol-evoked contractions of distal colon smooth muscles have been found diminished by DSS [11,60–62]. Conversely, increased Carbachol-evoked contractions and colonic smooth muscle hypercontractility were reported [63]. These findings may correlate with differences in experimental conditions, strain and gender differences in the susceptibility of DSS-colitis. In view of the possible gene differences, we have used male Balb/c mice: Balb/c mice are a strain commonly used for all-purpose laboratory investigations. Moreover males have been preferred over females due to the phasic influences of sexual hormones on gastrointestinal motility. In the present investigation, DSS induces deep disturbances in basal motor activity of ileum and colon: it is worthwhile noting that in acute colitis a hyperexcitability of the ileum is observed associated with a depressed motor activity in the colon, while a severe hyperexcitability is present both in ileum and in colon in the chronic colitis model. The abolition of any motor activity of the colon in acute experimental colitis is in agreement with the clinical condition of the toxic megacolon. We have chosen as reference of disturbed motility the ileal and colonic response to Carbachol and the inhibitory effect of Atropine on the Carbachol induced contraction. Carbachol and Atropine are respective agonist and antagonist at cholinergic muscarinic receptors. Both agonist and antagonist bind to the cholinergic receptors M(2) and M(3), present in mice small intestine and colon cellular membrane. In the present investigation, we have induced both chronic and acute colitis in mice, since the chronic model is more suitable for Curcuma treatment. The muscarinic receptor agonist Carbachol generated a smaller contractile force in the DSS-treated mice than in normal mice: this was the case both in the inflamed colonic strips and in the normal ileal segments. The altered response to the antagonist is a further confirmation that the cellular membrane, where not anatomically altered, as is the case with the ileum, is functionally altered. In this study we show that, in control conditions, Carbachol effect is more potent in the ileum than in the colon, while the antagonistic effect of Atropine is similar. In vitro, Curcuma exerts an inhibition of intestinal basal and Carbachol induced contraction both in the ileum and the colon: this effect is non-competitive and reversible. The inhibition of basal intestinal motility demonstrates a direct effect on the intestinal muscular cells. The inhibition of Carbachol response is stronger in the ileum while the antagonistic effect of Atropine is increased in both. When orally administered to healthy animals, Curcuma has similarly shown a direct myorelaxant activity and an inhibition of Carbachol response on the ileum and colon, stronger

on the former than on the latter. The effect of Atropine is conversely increased on both the intestinal tracts. To our knowledge, this is the first report of a myorelaxant effect of Curcuma longa both in the normal ileum and colon and in an experimental colitis model. The present experiments, in agreement with most of the authors, confirm that Carbachol-induced contractions are reduced in the colon in the DSS-mouse colitis model: in addition, in the present investigation, defective Carbachol evoked contractions have been documented also in the ileum. In acute and chronic colitis, Curcuma extract added diet improves the ileal and colonic motility: in the chronic colitis model, 14 days Curcuma administration restores the motility pattern in the colon and in the ileum, but after a longer Curcuma extract oral administration, once the mucosal repair is achieved, the myorelaxant effect of Curcuma is prevalent in both the intestinal segments and the inhibitory effect of Curcuma on the colonic muscular layers is predominant, showing that the inhibition on the muscular layers is independent of the antiinflammatory effect. The potency of the inhibitory effect of Curcuma Longa on the intestinal motility is not powerful: this is not surprising since Curcuma is a natural substance and this should be considered in the translation from the animal model to human pathology.

In conclusion, Curcuma extract exerts a myorelaxant effect on the ileum and colon independent of the anti-inflammatory effect. The mechanism of action is due both to a direct myorelaxant effect on the intestinal muscle layers and to a non-competitive and reversible inhibition of the cholinergic agent. It was beyond the aim of the present paper to investigate the mechanism underlying this effect. The present study provides the rationale for the use of Curcuma Longa in motility disorders of IBD and suggests a possible application to functional motor disturbances of the gastrointestinal tract, due to the myorelaxant effect on the normal intestine, independent of the anti-inflammatory activity.

#### **Supporting Information**

Figure S1 Effect of acute (a) and chronic (b) DSS administration on colon length, followed by curcuma extract (200 mg/kg) or standard diet. In the acute colitis model mice received DSS (5%) in drinking water over 7 days followed by seven days water; in the chronic colitis model, they received DSS (2.5%) over 7 days followed by 14 days water per cycle, for a total of three cycles. After colitis induction they were fed either curcuma extract or standard diet respectively over 7 and 21 days. a1) control. a2) acute colitis.a3) acute colitis followed.by curcuma over 7 days. a4) acute colitis followed by standard diet over 7 days. b1) control. b2) chronic colitis. b3) chronic colitis followed by curcuma extract over 21 days. b4) chronic colitis followed by standard diet over 21 days. Each point is the mean  $\pm$ SD (6 determinations). Significance: (a) 1vs 2: p<0.005; 1vs 3: p<0.005; 1vs 4: p<0.001; 2 vs 3: p<0.05; 2 vs 4: p<0.05; 3vs 4: p ns. (**b**) 1vs 2: p<0.0001; 1vs 3: p<0.005; 1vs 4: p<0.0005; 2 vs 3: p<0.01; 2 vs 4: p<0.05; 3 vs 4: p ns.

Figure S2 The Disease Activity Index in the acute (a) and chronic colitis (b) model. The DAIs were calculated as described in the Materials and Method section. Each point is the mean  $\pm$  SD (6 determinations). Where error bars are not shown, these are covered by the point itself. Significance: (a) From day 4 on: DSS vs control tap water: p<0.0001. (b) From day 6 on: DSS vs control tap water: p<0.0001.

Figure S3 The DAI in mice fed curcuma (red) or standard diet (black) after acute (a) and chronic (b) colitis induction. The DAIs were calculated as described in the Materials and Method section. Each point is the mean  $\pm$  SD (6 determinations). Significance: (a) 7 days after stopping DSS, Curcuma extract vs control diet, p<0.0001. (b) 14 days after stopping DSS, Curcuma extract vs standard diet: p<0.05; 21 days: p<0.005.

(TIF)

Table S1 Parameters investigated for the evaluation of the Disease Activity Index.

(DOC

Table S2 Antagonist affinities, expressed as  $IC_{50}$  Values, in the different mouse gut smooth muscle segments.

(DOC)

Table S3 Potency of Chrabacol and Atropine on isolated mice tissues.

(DOC)

#### References

- Strober W, Fuss I, Mannon P (2007) The fundamental basis of inflammatory bowel disease. J Clin Invest 117: 514–521.
- 2. Xavier RJ, Podolsky DK (2007) Unravelling the pathogenesis of inflammatory bowel disease. Nature 448: 427–34.
- Triantafillidis JK, Merikas E, Georgopoulos F (2011) Current and emerging drugs for the treatment of inflammatory bowel disease. Drug Des Devel Ther 5: 185–210.
- Jacobson K, McHugh K, Collins SM (1995) Experimental colitis alters myenteric nerve function at inflamed and non-inflamed sites in the rat. Gastroenterology 109: 718–22.
- Aube AC, Cherbut C, Barbier M, Xing JH, Roze C, et al. (1999) Altered myoelectrical activity in non-inflamed ileum of rats with colitis induced by trinitrobenzenesulphonic acid. Neurogastroenterol Motil 11: 55–62.
- Blandizzi C, Fornai M, Colucci R, Antonioli L, Bernardini N, et al. (2003)
   Altered prejunctional modulation of intestinal cholinergic and noradrenergic pathways by alpha2-adrenoceptors in the presence of experimental colitis.
   Br J Pharmacol 139: 309–20.
- Kohno N, Nomura M, Okamoto H, Kaji M, Ito S (2006) The use of electrogastrography and external ultrasonography to evaluate gastric motility in Crohn's disease. J Med Invest 53(3-4): 277-84.
- Vrees MD, Pricolo VE, Potenti FM, Cao W (2002) Abnormal motility in patients with ulcerative colitis: the role of inflammatory cytokines. Arch Surg 137: 439–445; discussion 445–436.
- Tomita R, Munakata K, Tanjoh K (1998) Role of non-adrenergic noncholinergic inhibitory nerves in the colon of patients with ulcerative colitis. J Gastroenterol 33: 48–52.
- Vasina V, Barbara G, Talamonti L, Stanghellini V, Tonini M, et al. (2006) Enteric neuroplasticity evoked by inflammation. Auton Neurosci 126–127: 264–72.
- Qureshi S, Song J, Lee HT, Koh SD, Hennig GW, Perrino BA (2010) CaM kinase II in colonic smooth muscle contributes to dysmotility in murine DSScolitis. Neurogastroenterol Motil 22: 186–186–95, e64.
- Motagally MA, Neshat S, Lomax AE (2009) Inhibition of sympathetic N-type voltage-gated Ca2+ current underlies the reduction in norepinephrine release during colitis. Am J Physiol Gastrointest Liver Physiol 296: G1077–84.
- Sato K, Ninomiya H, Ohkura S, Ozaki H, Nasu T (2006) Impairment of PAR-2-mediated relaxation system in colonic smooth muscle after intestinal inflammation. Br J Pharmacol1 48: 200–7.
- Mizuta Y, Isomoto H, Takahashi T (2000) Impaired nitrergic innervation in rat colitis induced by dextran sulfate sodium. Gastroenterology 118: 714–23.
- Mattar MC, Lough D, Pishvaian MJ, Charabaty A (2011) Current management of inflammatory bowel disease and colorectal cancer. Gastrointest Cancer Res 4: 53–61
- 16. Lim AW, Panaccione R, Seow CH (2011) Exploring the role of monitoring anti-TNF $\alpha$  drug and antibody levels in the management of inflammatory bowel disease. Therap Adv Gastroenterol 4: 145–51.
- Papadakis KA, Targan SR (2000) The role of chemokines and chemokine receptors in mucosal inflammation. Inflamm Bowel Dis 6: 303–13.
- Rutgeerts P, Sandborn WJ, Feagan BG, Reinisch W, Olson A, et al. (2005)Infliximab for induction and maintenance therapy for ulcerative colitis. N Engl J Med 335: 2462–76.

Table S4 Agonist (Carbachol) and antagonist (Atropine) affinities expressed as  $pEC_{50}$  or  $pA_2$  respectively in the isolated mice ileum and distal colon.

Table S5 Agonist (Carbachol) and antagonist (Atropine) affinities expressed as  $pEC_{50}$  or  $pA_2$  respectively in the isolated mice ileum and distal colon.

(DOC

(DOC)

**Text S1** Supporting information. (DOCX)

## **Acknowledgments**

The authors thank Prof. Aldo Roda and Prof. Roberto De Giorgio for critical revision of the manuscript.

#### **Author Contributions**

Conceived and designed the experiments: RA RB GR GM AC. Performed the experiments: RA RB M. Montagnani PI AD AS EG MC FR M. Marocchi. Analyzed the data: M. Montagnani M. Marocchi RB. Contributed reagents/materials/analysis tools: GM AC M. Montagnani. Wrote the paper: RA RB GR. Critically revised the manuscript: RA RB.

- Ammon HP, Wahl MA (1991) Pharmacology of Curcuma longa. Planta Med 57: 1–7
- Singh AK, Sidhu GS, Deepa T, Maheshwari RK (1996) Curcumin inhibits the proliferation and cell cycle progression of human umbilical vein endothelial cell. Cancer Lett 107: 109–15.
- Negi PS, Jayaprakasha GK, Jagan Mohan Rao L, Sakariah KK (1999) Antibacterial activity of turmeric oil: a byproduct from curcumin manufacture. J Agric Food Chem 47: 4297–4300.
- Jain SK (1994) Ethnobotany and research on medicinal plants in India. Ciba Found Symp 185: 153–64.
- Huang TS, Lee SC, Lin JK (1991) Suppression of c-Jun/AP-1 activation by an inhibitor of tumor promotion in mouse fibroblast cells. Proc Natl Acad Sci USA 88: 5292–5296.
- Xu YX, Pindolia KR, Janakiraman N (1997) Curcumin, a compound with antiinflammatory and anti-oxidant properties, down-regulates chemokine expression in bone marrow stromal cells. Exp Hematol 25: 413

  –422.
- Ahmed T, Gilani AH (2008) Inhibitory effect of curcuminoids on acetylcholinesterase activity and attenuation of scopolamine-induced amnesia may explain medicinal use of turmeric in Alzheimer's disease. Pharmacol Biochem Behav 91: 554-9.
- Singh G, Kapoor IP, Singh P, de Heluani CS, de Lampasona MP, et al. (2010) Comparative study of chemical composition and antioxidant activity of fresh and dry rhizomes of turmeric (Curcuma longa Linn.). Food Chem Toxicol 48: 1026– 31
- Camacho-Barquero L, Villegas I, Sánchez-Calvo JM, Talero E, Sanches-Fidalgo S, et al. (2007) Curcumin, a Curcuma longa constituent, acts on MAPK p38 pathway modulating COX-2 and iNOS expression in chronic experimental colitis. Int Immunopharmacol 3: 333–42.
- Sugimoto K, Hanai H, Tozawa K, Aoshi T, Uchijima M, et al. (2002) Curcumin prevents and ameliorates trinitrobenzenesulfonic acid-induced colitis in mice. Gastroenterology 123: 1912–22.
- Claramunt RM, Bouissane L, Cabildo MP, Cornago MP, Elguero J, et al. (2009) Synthesis and biological evaluation of curcuminoid pyrazoles as new therapeutic agents in inflammatory bowel disease: effect on matrix metalloproteinases. Bioorg Med Chem 171: 290–6.
- Hanai H, Iida T, Takeuchi K, Watanabe F, Maruyama Y, et al. (2006) Curcumin maintenance therapy for ulcerative colitis: randomized, multicenter, double-blind, placebo-controlled trial,. Clin Gastroenterol Hepatol 12: 1502–6.
- Jian YT, Mai GF, Wang JD, Zhang YL, Luo RC, Fang YX (2005) Preventive and therapeutic effects of NF-kappaB inhibitor curcumin in rats colitis induced by trinitrobenzene sulfonic acid. World J Gastroenterol 11: 1747–52.
- Salh B, Assi K, Templeman V, Parhar K, Owen D, et al. (2003) Curcumin attenuates DNB-induced murine colitis. Am J Physiol, Gastrointest Liver Physiol 285; G235–43.
- Ukil A, Maity S, Karmakar S, Datta N, Vedasiromoni JR, et al. (2003) Curcumin, the major component of food flavorturmeric, reduces mucosal injury in trinitrobenzenesulphonic acid induced colitis. Br J Pharmacol 139: 209–18.
- 34. Bharti AC, Donato N, Singh S, Aggarwal BB (2003) Curcumin (diferuloyl-methane) down-regulates the constitutive activation of nuclear factor-kappa B and IkappaBalpha kinase in human multiple myeloma cells, leading to suppression of proliferation and induction of apoptosis. Blood 101: 1053–62.

- Han SS, Keum YS, Seo HJ, Surh YJ (2002) Curcumin suppresses activation of NF-kappaB and AP-1 induced by phorbol ester in cultured human promyelocytic leukemia cells. J Biochem Mol Biol 35: 337–42.
- Singh S, Aggarwal BB (1995) Activation of transcription factor NF-kappa B is suppressed by curcumin (diferuloylmethane)[corrected]. J Biol Chem 270: 24995–25000.
- Xu YX, Pindolia KR, Janakiraman N, Chapman RA, Gautam SC (1977) Curcumin inhibits IL1 alpha and TNF-alpha induction of AP-1 and NF-kB DNA-binding activity in bone marrow stromal cells. Hematopathol Mol Hematol 11: 49–62.
- Deguchi Y, Andoh A, Inatomi O, Yagi I, Bamaba S, et al. (2007) Curcumin prevents the development of Dextran Sulfate Sodium (DSS)-induced experimental colitis. Dig Dis Sci 52: 2993–8.
- Kim GY, Kim KH, Lee SH, Yoon MS, Lee HJ, et al. (2005) Curcumin inhibits immunostimulatory function of dendritic cells: MAPKs and translocation of NFkappa B as potential targets. J Immunol 174: 8116–24.
- Shimouchi A, Nose K, Takaoka M, Hayashi H, Kondo T (2009) Effect of dietary turmericon breath hydrogen. Dig Dis Sci 54: 1725–9.
- Kumar A, Purwar B, Shrivastava A, Pandey S (2010) Effects of curcumin on the intestinal motility of albino rats. Indian J Physiol Pharmacol 54: 284

  –8.
- Itthipanichpong C, Ruangrungsi N, Kemsri W, Sawasdipanich A (2006) Antispasmodic effects of curcuminoids on isolated guinea-pig ileum and rat uterus. J Med Assoc Thai 86,Suppl 2: S2999–309.
- 43. Wirtz S, Neufert C, Weigmann B, Neurath MF (2007) Chemically induced mouse models of intestinal inflammation. Nat Protoc 2: 541–6.
- Fitzpatrick LR, Wang J, Le M (2000) In vitro and in vivo effects of gliotoxin, a fungal metabolite: Efficacy against dextran sodium sulfate-induced colitis in rats. Dig Dis Sci 45: 2327–36.
- Reagan-Shaw S, Nihal M, Ahmad N (2008) Dose translation from animal to human studies revisited. FASEB J 22: 659–61.
- Takemasa K (1957) On the inorganic salts in the artificial nourishing fluid for isolated intestine. J Physiol Soc Japan 19: 1217–27.
- Motulsky H, Christopoulos A (2003) Fitting Models to Biological Data Using Linear and Non Linear Regression, GrafhPad, La Jolla, CA, 2003. Available: www. graphpad.com/manual/Prism4/RegressionBook.pdf. Accessed 2010 May 10.
- Arunlakshana D, Schild HO (1959) Some Quantitative Uses of Drug Antagonists. Br J Pharmacol 14: 48–58.
- Tallarida RJ, Murray RB (1987) Manual of Pharmacologic Calculations with Computer Programs, 2nd ed.; Springer-Verlag: New York.

- 50. Version 3.0; GraphPad Software, Inc., San Diego, CA, USA.
- Larmonier CB, Midura-Kiela MT, Ramalingam R, Laubitz D, Janikashvili N, et al. (2011) Modulation of neutrophil motility by curcumin: implications for inflammatory bowel disease. Inflamm Bowel Dis 17 (2): 503–15.
- 52. Furness JB (2008) The enteric nervous system: normal functions and enteric neuropathies. Neurogastroenterol Motil 20 (Suppl 1): 32–8.
- Grundy D, Schemann M (2005) Enteric nervous system. Curr Opin Gastroenterol 21: 176–8.
- Linden DR (2003) Colitis: it is not just for the colon anymore. Br J Pharmacol 139: 185–6.
- Linden DR, Sharkey KA, Ho W, Mawe GM (2004) Cyclooxygenase-2 contributes to dysmotility and enhanced excitability of myenteric AH neurones in the inflamed guinea pig distal colon. J Physiol 557: 191–205.
- Lomax AE, Fernandez E, Sharkey KA (2005) Plasticity of the entericnervous system during intestinal inflammation. Neurogastroenterol Motil 17: 4–15.
- Akiho H, Ihara E, Motomura Y, Nakamura K (2011) Cytokine-induced alterations of gastrointestinal motility in gastrointestinal disorders. World J Gastrointest Pathophysiol 15; 2(5): 72–81.
- Reddy SN, Bazzocchi G, Chan S, Akashi K, Villanueva-Meyer J, et al. (1991)Colonic motility and transit in health and ulcerative colitis. Gastroenterology 101: 1289–97.
- Kinoshita K, Sato K, Hori M, Ozaki H, Karaki H (2003) Decrease in activity of smooth muscle L-type Ca2+ channels and its reversal by NF-kappaB inhibitors in Crohn's colitis model. Am J Physiol - Gastrointestinal and Liver Physiology 285: G483–G493.
- Myers BS, Martin JS, Dempsey DT, Parkman HP, Thomas RM, et al. (1997)
   Acute experimental colitis decreases colonic circular smooth muscle contractility in rats. Am J Physiol - Gastrointestinal and Liver Physiology 273: G928–G936.
- Pazdrak K, Shi XZ, Sarna SK (2004) TNFα suppresses human colonic circular smooth muscle cell contractility by SP1- and NF-κB-mediated induction of ICAM1.Gastroenterology 127: 1096–109.
- Ihara E, Beck PL, Chappellaz M, Wong J, Medlicott SA, et al. (2009) Mitogenactivated protein kinase pathways contribute to hypercontractility and increased Ca2+ sensitization in murine experimental colitis. Mol Pharmacol 75(5): 1031– 41.
- Kondo T, Nakajima M, Teraoka H, Unno T, Komori S, et al. (2011) Muscarinic receptor subtypes involved in regulation of colonic motility in mice: functional studies using muscarinic receptor-deficient mice. Eur J Pharmacol 670: 236–43.