



## OPEN ACCESS

## EDITED BY

Antonio Balsamo,  
University Hospital S.Orsola Malpighi, Italy

## REVIEWED BY

Giovanni Ceccarini,  
University of Pisa, Italy  
Marco Cappa,  
Bambino Gesù Children's Hospital (IRCCS),  
Italy

## \*CORRESPONDENCE

Carolina Cecchetti

✉ carolina.cecchetti@studio.unibo.it

Alessandra Gambineri

✉ alessandra.gambineri3@unibo.it

RECEIVED 20 March 2023

ACCEPTED 19 May 2023

PUBLISHED 06 June 2023

## CITATION

Cecchetti C, Belardinelli E, Dionese P, Teglia R, Fazzeri R, D' Apice MR, Vestito A, Pagotto U and Gambineri A (2023) Is it possible to achieve an acceptable disease control by dietary therapy alone in Berardinelli Seip type 1? Experience from a case report.  
*Front. Endocrinol.* 14:1190363.  
doi: 10.3389/fendo.2023.1190363

## COPYRIGHT

© 2023 Cecchetti, Belardinelli, Dionese, Teglia, Fazzeri, D' Apice, Vestito, Pagotto and Gambineri. This is an open-access article distributed under the terms of the [Creative Commons Attribution License \(CC BY\)](https://creativecommons.org/licenses/by/4.0/). The use, distribution or reproduction in other forums is permitted, provided the original author(s) and the copyright owner(s) are credited and that the original publication in this journal is cited, in accordance with accepted academic practice. No use, distribution or reproduction is permitted which does not comply with these terms.

# Is it possible to achieve an acceptable disease control by dietary therapy alone in Berardinelli Seip type 1? Experience from a case report

Carolina Cecchetti<sup>1,2\*</sup>, Elisabetta Belardinelli<sup>1,2</sup>, Paola Dionese<sup>1,2</sup>, Rita Teglia<sup>1,2</sup>, Roberta Fazzeri<sup>1,2</sup>, M. Rosaria D' Apice<sup>3</sup>, Amanda Vestito<sup>4</sup>, Uberto Pagotto<sup>1,2</sup> and Alessandra Gambineri<sup>1,2\*</sup>

<sup>1</sup>Division of Endocrinology and Diabetes Prevention and Care, Istituto di Ricovero e Cura a Carattere Scientifico (IRCCS), University Hospital of Bologna, Bologna, Italy, <sup>2</sup>Department of Medical and Surgical Sciences (DIMEC), Alma Mater Studiorum University of Bologna, Bologna, Italy, <sup>3</sup>Laboratory of Medical Genetics, Tor Vergata Hospital, Rome, Italy, <sup>4</sup>Gastroenterology Unit, Department of Digestive Diseases, S. Orsola-Malpighi Hospital, Bologna, Italy

**Background and objective:** Severe metabolic complications generally manifest at an early age in Berardinelli – Seip congenital lipodystrophy (BSCL) and their management is especially challenging. Nutritional intervention with low lipid diets is considered by experts to be fundamental in treating the disease when associated with medical therapy, however little is known about the beneficial effects of dietary interventions alone.

**Aim:** To underline the importance of a well-structured low-fat diet in BSCL patients.

**Methods and results:** A BSCL male patient strictly followed a hypocaloric hypolipemic diet (60% carbohydrates, 22% fats and 18% proteins) since clinical diagnosis at the age of one year. Interestingly, pharmacological interventions were not required at any point during the follow-up. Aged 16 years the patient was referred to our center. Biochemistry, hormonal evaluation, 75 mg oral glucose tolerance test, cardiac evaluation and abdominal ultrasound were performed, revealing no abnormalities. Genetic analysis and leptin dosage were carried out, confirming the diagnosis of BSCL type 1 (homozygosity for c.493-1G>C pathogenic variant in *AGPAT2* gene) and showing undetectable circulating levels of leptin (< 0.2 mcg/L). Diet therapy alone was therefore maintained, scheduling follow-up visits every six months, with acceptable disease control ever since.

**Conclusions:** This report proves how a low-fat diet is of great help in the management of BSCL and its complications. In addition, a specific hypolipemic diet could be used alone as an effective treatment in selected cases with high compliance and, probably, a milder phenotype.

#### KEYWORDS

lipodystrophy, congenital generalized, hypolipemic diet, AGPAT2 gene, metabolic complications

## Introduction

Congenital generalized lipodystrophy (CGL), also known as Berardinelli – Seip syndrome (BSCL), is an extremely rare genetic disorder (1–3).

The disease is suspected when a particular phenotype is present, characterized by near total loss of subcutaneous adipose tissue (SAT), which is responsible for lipid accumulation in ectopic sites, such as the liver and muscles. Consequently, severe metabolic complications are frequently present from a young age, with progressive development. Severe insulin resistance, type 2 diabetes, hypertriglyceridemia possibly causing acute pancreatitis, hepatic steatosis and hepatomegaly are the most common complications.

The prevalence of the disease varies among different ethnic groups; however it is estimated to be 0.96 in one million people in Europe (4), and approximately one in 10–12 million people worldwide (5).

CGL is an autosomal recessive disease, and its pathogenic mutations are known to affect adipogenesis and storage of triglycerides in adipocytes (6–9). The disease is classified into four different sub-types depending on the mutated gene: more specifically, CGL type 1 is caused by alterations located on 1 – acylglycerol-3-phosphate-O-acyltransferase (*AGPAT2*) gene, encoding for the homonymous enzyme.

The phenotypical features are often present at birth, and the onset of metabolic abnormalities usually happens during infancy or adolescence (10, 11). Few cases of late diagnosis have been described. This is probably because CGL is an exceptionally rare disease and may go unrecognized in common clinical practice, but also because of its heterogeneity, sometimes presenting with milder phenotypes (12, 13).

We present the case of a 16-year-old male patient, who was referred to our center to confirm the diagnosis of BSCL clinically suspected at one year of age, and who had been treated with a hypocaloric hypolipidic diet since the clinical suspicion.

This report is particularly interesting because of the absence of metabolic complications and non-use of pharmacological treatment, thus highlighting the importance of nutritional intervention, especially in selected cases.

## Materials and methods

### Physical examination and biochemical assays

Physical examination included anthropometry (height, weight), blood pressure measurement, evaluation of pubertal stage and acanthosis nigricans. Height was measured without shoes and rounded to the nearest 0.5 cm; weight was measured without clothes. Body Mass Index (BMI) was calculated as weight (kg) divided by the square of height (m). Blood pressure was measured twice in the supine position, in the morning, after at least 3 min of rest before each measurement, taking the average of two. Pubertal stage was evaluated according to the Tanner staging system.

Blood sample measurements included hematology, metabolic parameters and hormones. Oral glucose tolerance test (OGTT) was performed with 75 g of glucose (Curvosio, Sclavo, Cinisello Balsamo, Italy).

Blood samples and tests were conducted in the morning after 12-h overnight fasting. Glucose, insulin, triglycerides, total and high-density lipoprotein (HDL) cholesterol, LH, FSH, oestradiol and testosterone were measured by Modular Analytics E170 (Roche Diagnostics, Mannheim, Germany) (14, 15). Low-density lipoprotein (LDL) cholesterol was calculated using the Friedewald formula (16). Insulin resistance was calculated using the homeostatic model assessment of insulin resistance (HOMA-IR) index (17).

Leptin was measured by ELISA from Mediagnost, Reutlingen, Germany.

MètaDieta<sup>®</sup> software was used to calculate daily calorie consumption and percentages of fats, proteins, carbohydrates, fibers and micronutrients, with reference to the Italian food composition database.

### Dual-energy x-ray absorptiometry

Total body dual-energy x-ray absorptiometry (DEXA) was performed using a Lunar iDXA densitometer (DXA; GE Lunar iDXA, GE Healthcare, Bucks, UK).

## Liver elastography

Liver stiffness measurement (LSM) values were obtained using a FibroScan (Echosens, Paris, France) after an overnight fast, with prior complete abdominal ultrasound examination. LSM values were assessed as described in previous studies (18).

## Genetic analysis

Written consent was obtained from the patient and his parents.

NGS analysis was performed on genomic DNA extracted from peripheral whole blood sample using a Biorobot EZ1 automated system and the EZ1 DNA Blood Kit (Qiagen, Hilden, Germany). A custom-built NGS panel including the known genes causing congenital generalized or familial partial lipodystrophy (*AGPAT2* NM\_006412, *BSCL2* NM\_001122955, *CAV1* NM\_001753, *PTRF* NM\_012232, *LMNA* NM\_170707, *PPARG* NM\_015869, *PLIN1* NM\_001145311, *CIDEA* NM\_001199551, *LIPE* NM\_005357, *AKT2* NM\_001626) was used as described in Cecchetti et al. (19).

Sequencing data were processed with Torrent Suite Software (Thermo Fisher Scientific, Waltham, Massachusetts, USA). All the sequences were aligned with the Human Reference Genome assembly (GRCh37/hg19).

The calculated coverage of the coding sequence with a minimum depth of coverage of 50× was approximately 90.2%, with an exon padding of 25 bp. Regions not completely covered by NGS design, or which covered less than 50× were then analyzed by the Sanger sequencing method (primers available on request).

The variants were identified using Integrative Genomics Viewer software (IGV, Broad Institute, <http://www.broadinstitute.org/igv/>), and were annotated using the online Ion Reporter software (<https://ionreporter.lifetechnologies.com/ir/secure/home.html>).

All detected variants were classified based on database interpretation and literature data.

Sanger sequencing, using ABI 3500 Genetic Analyzer (Life Technologies), was used to confirm the candidate variants and for the subsequent segregation analyses.

## Case report

A 16-year-old male patient was referred to our endocrinology unit to genetically confirm the diagnosis of BSCL, which was clinically suspected at one year of age.

The patient was born at 34 weeks with a low birthweight (1610 gr) through elective caesarean section, due to intrauterine growth retardation.

Neonatal intensive care unit admission was required for 26 days. The patient was artificially breast-fed with weaning at 5-6 months of age; persistent growth difficulties were described.

Due to suspected muscular dystrophy, the patient was re-evaluated at one year of age.

He was described as having a triangular face with prominent forehead, antimongoloid palpebral fissures and hollow cheeks (Figure 1). A pseudoathletic phenotype was also depicted, with muscular pseudohypertrophy and phlebomegaly, due to sub-total absence of SAT. Large hands and feet were also described. His mother stated that he had a voracious appetite, but an inability to achieve appropriate weight gain. Blood sample measurements were performed, revealing hypercholesterolemia (232 mg/dL; reference range 94–190 mg/dL) hypertriglyceridemia (129 mg/dL; RR 30–86 mg/dL) and hypertransaminasemia (Serum aspartate transaminase-AST 63 UI/L; RR 8–33 mg/dL). Consanguinity or similar phenotypes had not been reported in the family.

Based on the phenotypical abnormalities and metabolic alterations, a clinical diagnosis of BSCL was suspected. Genetic



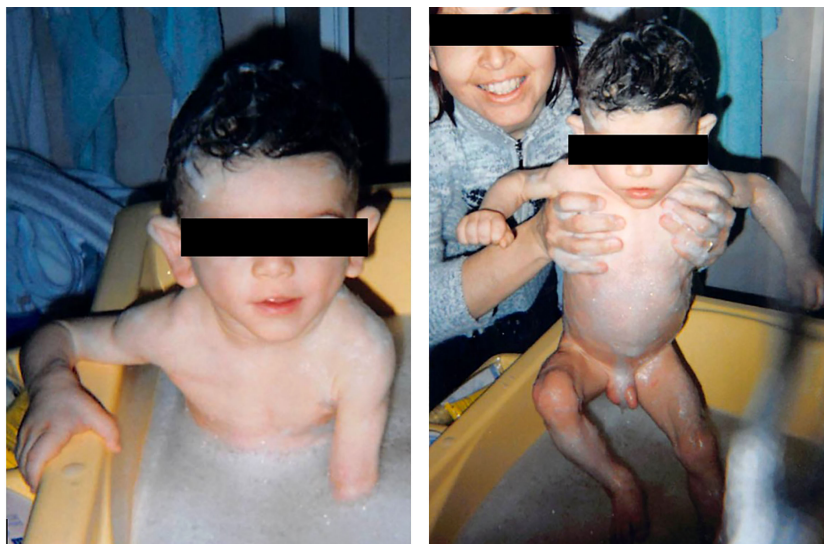

FIGURE 1  
The patient at 1 year of age, showing a generalized lipodystrophic phenotype.

confirmation was not performed due to the unavailability of genetic screening.

Upon completion, a cardiac evaluation (electrocardiogram plus echocardiogram) and abdominal ultrasound were performed at the time of diagnosis, without detection of abnormalities. At one year of age, the patient was put on a hypolipidic diet, which was strictly followed over the years.

The patient was monitored yearly through blood analysis, cardiac evaluation, and abdominal ultrasound. No significant events were registered during follow-up, except for the detection of mild-moderate scoliosis and bilateral hydrocele (treated through ligation of patent processes vaginalis).

At our first physical evaluation, the patient presented a severe and generalized lack of SAT; phlebomegaly was also evident, particularly on the upper limbs (Figure 2). Acanthosis nigricans was not visible in any site examined. Pubertal stage was appropriate for the age. No organomegaly was detected.

Anthropometric data are described in Table 1. The patient's BMI was 15.2 kg/m<sup>2</sup>.

Plicometry confirmed a diffuse lipodystrophy and total body DEXA results further proved the generalized absence of SAT, as shown in Table 2.

Interestingly, hyperphagia was not reported by the patient or his parents.

Regarding the patient's family history, his father showed a lean phenotype (BMI 20.2 kg/m<sup>2</sup>) and was affected by mild dyslipidemia

and autoimmune hypothyroidism. The patient's mother was obese (BMI 30.4 kg/m<sup>2</sup>) and suffered from petit mal epilepsy.

Laboratory tests are presented in Table 1.

The overall metabolic profile was within the normal range, except for a slight elevation in triglycerides and alanine aminotransferase (ALT). Testosterone levels were in the lower limits of the reference range.

Lastly, standard 75 mg OGTT showed normal glucose tolerance, but mild hyperinsulinemia was present following stimulation.

At the time of evaluation, the patient was not taking any medication and was only following dietary suggestions.

Information regarding dietary habits was obtained through a self-reported 14 – day food diary. The average daily calorie intake was 1750 Kcal, represented by 60% carbohydrates, 22% fats and 18% proteins. Interestingly, the percentage of calories provided by lipids was within the lower limits of the reference range (20 to 35%). Specifically, 5.9% of the total daily calorie requirement was provided by saturated fat, in accordance with the Suggested Dietary Target (SDT: <10%). Polyunsaturated fatty acid (PUFA) consumption was within the reference daily intake (5.1% RDI: 5-10% of total daily kcal). Simple carbohydrates represented 18.9% of the total daily kcal intake, slightly above the SDT defined limit (< 15%). Protein intake was 1.93 g/kg, twice the RDI (0.93 g/kg). Daily consumption of fiber was 7.57 gr/1000 kcal (adequate intake (AI): 8.4 g/1000 kcal).

Serum leptin showed undetectable levels (Table 1), as expected for BSCL (1). NGS analysis was conducted, and the patient was



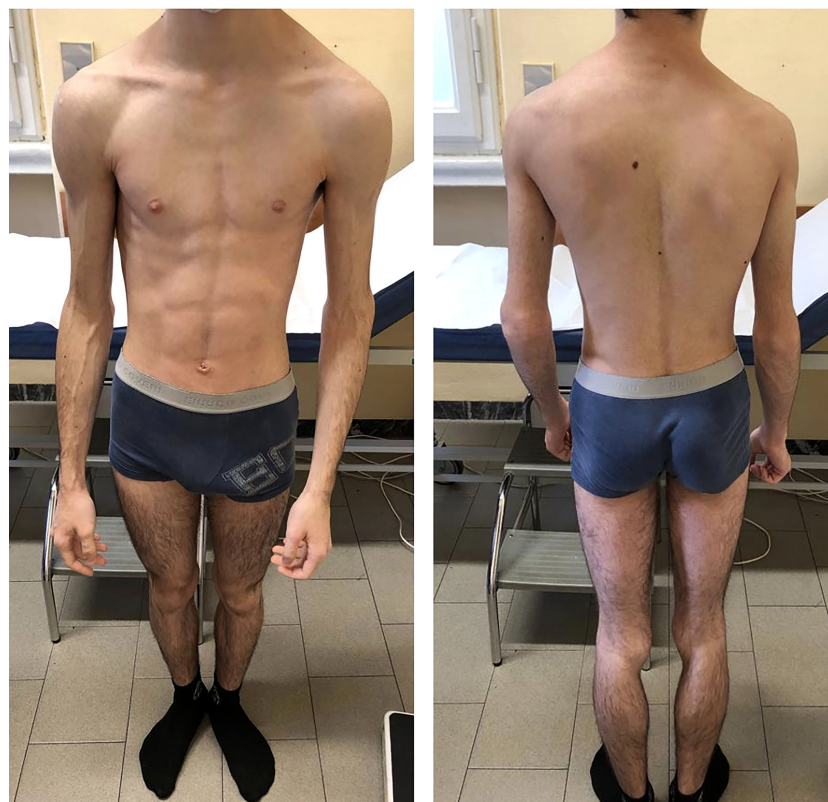

FIGURE 2

The patient at 16 years of age, at first evaluation at our Unit. Notable generalized lipodystrophy with upper limb phlebomegaly.

**TABLE 1** Patient general and anthropometric characteristics, biochemical and hormonal parameters at the referral time to our department (2021) and at last follow-up visit (2022).

	BSCL type 1 c.493-1G>C (2021)	BSCL type 1 c.493-1G>C (2022)	Reference Values
<b>General and anthropometric characteristics</b>			
Age, years	16	17	
Height, cm	162	162	
Body weight, kg	40	42.5	
Blood pressure, mmHg	135/75	120/70	< 130/80
Tanner Stage	P4/G4	P5/G4	
<b>Biochemical parameters</b>			
Serum creatinine, mg/dL	0.71	0.83	0.5 – 1.20
Basal glucose, mg/dL	95	71	60 – 110
Basal insulin, $\mu$ U/mL	7.0	6.2	1.9 – 23.0
Homa- IR	1.62	1.09	< 2.5
Glycated hemoglobin, mmol/mol	30	30	20-42
Total cholesterol, mg/dL	141	118	<200
HDL cholesterol, mg/dL	36	34	<35
LDL cholesterol, mg/dL	91	70	<150
Triglycerides, mg/dL	156	69	<150
AST, U/L	30	30	<50
ALT, U/L	48	47	<50
$\gamma$ GT, U/L	25	28	<42
CPK, U/L	129	116	<170
<b>Hormonal parameters</b>			
TSH, $\mu$ U/mL	2.01	1.66	0.25 – 4.50
FT4, pg/mL	9.1		5.5 -12.0
FT3, ng/mL	3.9		2.4 – 4.0
FSH, mU/L	4.2	4.7	1.3 – 19.3
LH, mU/L	1.6	2.1	1.2 – 8.6
Oestradiol, pg/mL	21	28	19 – 35
Testosterone, ng/mL	2.59	3.98	1.75 – 7.81
Leptin, $\mu$ g/L	0.2		0.25-3.20 (BMI <20kg/m <sup>2</sup> )
<b>OGTT (75 mg)</b>			
Glucose 0	87		60-110
Glucose 30	109		
Glucose 60	132		
Glucose 90	102		
Glucose 120	108		
Insulin 0	10		
Insulin 30	57.9		

(Continued)

TABLE 1 Continued

	BSCl type 1 c.493-1G>C (2021)	BSCl type 1 c.493-1G>C (2022)	Reference Values
Insulin 60	108.5		
Insulin 90	70.3		
Insulin 120	93.8		

HOMA-IR, Homeostasis Model Assessment – Insulin Resistance; HDL, high-density lipoprotein; LDL, low-density lipoprotein; AST, aspartate transaminase; ALT, alanine aminotransferase; γGT, gamma-glutamyl transferase; CPK, creatine phosphokinase; TSH, thyroid stimulating hormone; FT4, free thyroxine; FT3, free triiodothyronine; FSH, follicle stimulating hormone; LH, luteinizing hormone; OGTT, oral glucose tolerance test.

found to carry the pathogenic variant c.493-1G>C in *AGPAT2* gene in a homozygous state (20, 21). NGS analysis also detected a heterozygous variant located in *LIPE* gene c.666G>C, leading to amino acid substitution p.Trp222Cys. This variant has never been reported in the GnomAD database, but was defined as probably benign by Varsome software. Segregation analysis detected the same *AGPAT2* variant in both parents in a heterozygous state.

Abdominal ultrasound with liver elastography showed a normal-sized liver, with regular margins and homogeneous echotexture, without signs of hepatic steatosis. All other abdominal organs were described as devoid of any abnormalities. Liver stiffness was assessed with a result of 5.3 KPa, thus defining a F0-F1 Metavir fibrosis score.

Echocardiography and ECG were performed, resulting in normal cardiac morphology and function: more specifically, left ventricle was not hypertrophic, with normal ejection fraction and without segmental hypokinesia (end-diastolic septum width: 0.8 cm; end – diastolic posterior wall width: 0.8 cm, ejection fraction: 60%). Cardiac valvulopathy was absent. At ECG, normal sinus rhythm was present, without signs of conduction defect.

Lumbar DEXA results indicated normal bone mass density for age (Z score 0.6; BMD 1.009 g/cm<sup>2</sup>).

Considering the satisfying metabolic control of the disease, diet therapy was maintained without pharmacological intervention and a follow-up plan was scheduled with visits every six months. The patient is now 17 years old and is still following a hypolipemic diet plan without any metabolic complications. Diet specifics have not changed since the first evaluation.

Knowing that the *AGPAT2* mutation is associated with lytic lesions in long bones (1, 2), a bilateral X-ray of the tibia and fibula was recently carried out. As expected, asymptomatic polylobate lytic lesions were detected bilaterally in the tibia diaphysis and in the mid-distal 1/3 of the fibula. The patient was thus referred to a specialized orthopedist for a further evaluation and possible treatment.

## Discussion

This report presents the case of a young male patient with BSCl, who succeeded in achieving adequate control of the disease through strict adherence to a hypolipemic diet.

BSCl type 1 is caused by homozygous mutations affecting the *AGPAT2* gene, located on chromosome 9q34, encoding for the homonymous 1 – *AGPAT2* enzyme. The enzyme is a

TABLE 2 Total body dual-energy x-ray absorptiometry (DEXA) results.

Region	Area (cm <sup>2</sup> )	BMC (g)	BMD (g/cm <sup>2</sup> )	Fat (g)	FFM + BMC (g)	Total (g)	% Fat
Left arm	106.29	63.4	0.597	187.5	1489.6	1677.1	11.2
Right arm	123.28	78.84	0.640	176.9	1668.0	1844.9	9.6
Left leg	276.20	277.45	1.005	693.2	5866.6	6559.8	10.6
Right leg	257.63	263.25	1.022	625.8	5793.0	6418.8	9.7
Trunk		243.87		2474.4	17346.0	19820.4	12.5
Pelvis	219.30	243.87	1.112				
Cost. L	106.69	78.96	0.740				
Cost. R	110.64	86.9	0.778				
Spine T	146.60	130.36	0.889				
Spine L	51.37	56.09	1.092				
Subtotal	1397.99	1278.37	0.914	3157.7	32163.2	36320.9	11.4
Head	214.95	437.17	2.034	864.5	2957.4	3821.9	22.6
<b>Total</b>	<b>1612.94</b>	<b>1715.53</b>	<b>1.064</b>	<b>5022.2</b>	<b>35120.6</b>	<b>40142.8</b>	<b>12.5</b>

The bold values represent the total of each column.

lysophosphatidic acid acyltransferase isoform of 278 amino acids highly expressed in adipose tissue, and is responsible for the transformation of lysophosphatidic acid into phosphatidic acid (PA) through acylation. This process is fundamental in the biosynthetic pathways of triglycerides and glycerophospholipids, since PA is a precursor of both phospholipids and diacylglycerol.

In the case described, the patient presented the homozygous mutation c.493-1G>C in the *AGPAT2* gene, which has also been described in the literature (20, 21). The genetic alteration substitutes G for C at position-1 of intron 3, located in a highly conserved 3' splicing acceptor site. As a result, the mutation may be responsible for defective splicing with deletion of the entire exon 4. This alteration does not affect the *AGPAT2* mRNA reading frame, however the translated protein seems to be missing a pivotal segment for its correct functioning. More specifically, c.493-1G>C mutation could be responsible for PTEGR domain loss, which has been recognized as fundamental for acyltransferase activity.

However, how *AGPAT2* deficiency causes the syndrome is still unclear, but impaired triglyceride synthesis and storage, blocked differentiation of adipocytes from precursors and apoptosis/necrosis of adipocytes seem to be involved (22). As a result, patients affected by BSCL type 1 manifest almost a total absence of SAT associated with precocious metabolic complications and markedly low serum levels of adipose-derived hormones, namely leptin and adiponectin.

Akinci et al. (11) reported the median onset of hypertriglyceridemia and hepatic steatosis at 14 years and 16 years of age respectively, however cases of earlier development are fairly common (10, 23–28). Genotype – phenotype correlations have also been described: in BSCL type 1, females tend to develop diabetes and acanthosis nigricans more than males (29). The present case seems to be in accordance with this tendency, since the patient had no sign of acanthosis nigricans or any glycemic alteration.

BSCL patients commonly die prematurely and have a shorter life expectancy of 30+ years compared to healthy individuals (30). Experts thus suggest an intensive approach aimed at the prompt management of disease complications, including lifestyle changes and appropriate medical treatment (1, 2). Pharmacological therapy in CGL is aimed primarily at treating the severe metabolic alterations, following current guidelines for the specific complication. Recombinant human methionyl leptin (metreleptin) is currently the only treatment officially indicated for lipodystrophic patients. Metreleptin is approved as a replacement therapy in association with diet to prevent and manage the complications of leptin deficiency, such as hypertriglyceridemia, diabetes mellitus, and hepatic steatosis (31).

In CGL, studies have demonstrated the safety and effectiveness of metreleptin treatment, showing significant and sustained improvement in the overall metabolic profile (32). In addition, Cook and colleagues associated metreleptin therapy with a reduction in mortality risk in BSCL treated patients (33).

Despite its efficacy, metreleptin needs to be combined with an adequate diet plan for a satisfactory metabolic improvement.

Energy restriction and low-fat intake are pillars in the treatment of lipodystrophy. Some authors (1, 8) have indicated a restriction of

total fat intake of between 20-30% of total dietary energy as an efficient tool to lower serum triglycerides. In murine *AGPAT2*<sup>-/-</sup> models, a reduction in dietary fat led to a marked amelioration of the triglyceride liver concentration and hepatic steatosis, suggesting how a large proportion of hepatic triglycerides are derived from dietary fats (34).

Only a few studies have been aimed at showing the specific response to dietary treatment in BSCL.

In a retrospective study conducted on 8 BSCL children, Papendieck et al. analyzed how the metabolic profile responded to a diet adjusted to the reference daily intake (RDI) with a restriction of fast-acting sugars, without any pharmacological therapy (35). Interestingly, a marked improvement was observed, with a reduction in triglyceride serum levels, insulin resistance (HOMA-IR), liver enzymes and hepatomegaly, in less than one year of follow-up. When the patient did not consistently adhere to the diet, a simultaneous increase in serum triglycerides occurred, followed over time by other metabolic parameters, therefore making triglycerides levels the most sensitive variable to diet transgression.

Montenegro et al. (27) described a case of a 4-month-old BSCL female with severe metabolic complications: the patient was given a norm caloric modified milky diet, with 30% lipids (medium chain triglycerides), 15% proteins and 53% carbohydrates, together with insulin therapy. After one month of treatment, a successful reduction in serum fasting triglycerides was obtained, together with a marked improvement in glucometabolic control which eventually led to a discontinuation of insulin treatment. At 20 months of age, diet therapy alone was still effective in managing the metabolic complications.

Another study analyzed the effects of different dietary regimens in CGL (36). A 36-year-old female was administered intensive insulin therapy plus dL-fenfluramine and four diet plans with different fat and energy contents. Compared to the other regimens, the results showed that a low – fat diet was more effective in the overall glycemic control.

The metabolic effect of a nutritional intervention combined with zinc oral supplementation was studied by de Medeiros Rocha D et al. (37). The dietary plan consisted in 55% carbohydrates, 30% fats and 15% proteins, with the consumption of whole-grain and low glycemic index food. Zinc supplementation was provided according to RDI. After three months, the nutritional intervention lowered the energy consumption and glycated hemoglobin. The role of zinc was probably related to an enhancement in insulin and leptin effectiveness, although the precise mechanism still needs to be clarified.

Despite these promising data, long-term adherence to a strict diet can be challenging, especially during developmental ages, where food restriction should be balanced with requirements needed for adequate growth (2). A previous study (36) showed that caloric restriction was responsible for undesirable weight loss and persistent hunger in a CGL patient, however the diet was not characterized by a low lipid intake. However, Papendieck et al. (35) showed a decrease in hunger when BSCL patients were rigorous in diet adherence, which was also observed in our case study.

This report underlines the fundamental role of diet in managing BSCL. From our experience, further lowering lipids to 20–25% of daily caloric intake could ameliorate metabolic complications, making their management easier for the clinician. Current dietary recommendations rely on clinical experience and scarce literature. Further research is crucial to be able to define precise nutritional interventions in these ultra-rare cases.

It is possible that BSCL manifests itself in milder phenotypes more than is commonly believed, thus challenging physicians in making an already difficult diagnosis. Studies on genotype – phenotype correlation in BSCL type 1 are scanty. Further studies could improve the understanding of the disease and help in tailoring the diagnostic and therapeutic protocol.

## Data availability statement

The datasets for this article are not publicly available due to concerns regarding participant/patient anonymity. Requests to access the datasets should be directed to the corresponding author.

## Ethics statement

Written informed consent was obtained from the individual(s), and minor(s)' legal guardian/next of kin, for the publication of any potentially identifiable images or data included in this article.

## References

- Araújo-Vilar D, Santini F. Diagnosis and treatment of lipodystrophy: a step-by-step approach. *J Endocrinol Invest* (2019) 42:61–73. doi: 10.1007/s40618-018-0887-z
- Brown RJ, Araujo-Vilar D, Cheung PT, Dunger D, Garg A, Jack M, et al. The diagnosis and management of lipodystrophy syndromes: a multi-society practice guideline. *J Clin Endocrinol Metab* (2016) 101:4500–11. doi: 10.1210/jc.2016-246
- Quinn K, Chauhan, Purcell SM. Lipodystrophies. In: *StatPearls*. Treasure Island (FL: StatPearls Publishing (2022).
- Chiquette E, Oral E, Garg A, Araújo-Vilar D, Dhankhar P. Estimating the prevalence of generalized and partial lipodystrophy: findings and challenges. *DMSO* (2017) 10:375–83. doi: 10.2147/DMSO.S130810
- Purizaca-Rosillo ND, Benites-Cóndor YE, Abarca Barriga H, Del Águila Villar C, Chávez Pastor M, Franco Palacios L, et al. High prevalence of congenital generalized lipodystrophy in piura, Peru. *Intractable Rare Dis Res* (2020) 9:58–60. doi: 10.5582/irdr.2020.01004
- Patni N, Garg A. Congenital generalized lipodystrophies—new insights into metabolic dysfunction. *Nat Rev Endocrinol* (2015) 11:522–34. doi: 10.1038/nrendo.2015.123
- Agarwal AK. Lysophospholipid acyltransferases: 1-acylglycerol-3-phosphate O-acyltransferases. from discovery to disease. *Curr Opin Lipidol* (2012) 23:290–302. doi: 10.1097/MOL.0b013e328354fcf4
- Van Maldergem L. Berardinelli-seip congenital lipodystrophy. In: Adam MP, Mirzazade GM, Pagon RA, Wallace SE, Bean LJ, Gripp KW, Amemiya A, editors. *GeneReviews*. Seattle, Seattle (WA: University of Washington (1993).
- Craveiro Sarmento AS, Ferreira LC, Lima JG, de Azevedo Medeiros LB, Barbosa Cunha PT, Agnez-Lima LF, et al. The worldwide mutational landscape of berardinelli-seip congenital lipodystrophy. *Mutat Research/Reviews Mutat Res* (2019) 781:30–52. doi: 10.1016/j.mrrev.2019.03.005
- Güneş N, Kutlu T, Tekant GT, Eroğlu AG, Üstündağ NÇ, Öztürk B, et al. Congenital generalized lipodystrophy: the evaluation of clinical follow-up findings in a series of five patients with type 1 and two patients with type 4. *Eur J Med Genet* (2020) 63:103819. doi: 10.1016/j.ejmg.2019.10381
- Akinci B, Onay H, Demir T, Ozen S, Kayserili H, Akinci G, et al. Natural history of congenital generalized lipodystrophy: a nationwide study from Turkey. *J Clin Endocrinol Metab* (2016) 101:2759–67. doi: 10.1210/jc.2016-100
- Chakarova N, Balabanski L, Dimova R, Shinkov A, Tankova T. A novel *AGPAT2* mutation associated with a case of late-diagnosed congenital generalized lipodystrophy type 1. *Acta Diabetol* (2021) 58:505–11. doi: 10.1007/s00592-020-01639-w
- Ceccarini G, Magno S, Ferrari F, Sessa MR, Scabia G, Maffei M, et al. Congenital generalized lipodystrophy (Berardinelli-seip syndrome) type 1: description of novel *AGPAT2* homozygous variants showing the highly heterogeneous presentation of the disease. *Front Endocrinol* (2020) 11:39. doi: 10.3389/fendo.2020.00039
- Di Dalmazi G, Vicennati V, Garelli S, Casadio E, Rinaldi E, Giampalma E, et al. Cardiovascular events and mortality in patients with adrenal incidentalomas that are either non-secreting or associated with intermediate phenotype or subclinical cushing's syndrome: a 15-year retrospective study. *Lancet Diabetes Endocrinol* (2014) 2:396–405. doi: 10.1016/S2213-8587(13)70211-0
- Fanelli F, Gambineri A, Belluomo I, Repaci A, Di Lallo VD, Di Dalmazi G, et al. Androgen profiling by liquid chromatography–tandem mass spectrometry (LC-MS/MS) in healthy normal-weight ovulatory and anovulatory late adolescent and young women. *J Clin Endocrinol Metab* (2013) 98:3058–67. doi: 10.1210/jc.2013-1381
- Friedewald WT, Levy RI, Levy RI, Fredrickson DS. Estimation of the concentration of low-density lipoprotein cholesterol in plasma, without use of the preparative ultracentrifuge. *Clin Chem* (1972) 18:499–502. doi: 10.1093/clinchem/18.6.499
- Levy JC, Matthews DR, Hermans MP. Correct homeostasis model assessment (HOMA) evaluation uses the computer program. *Diabetes Care* (1998) 21:2191–2. doi: 10.2337/diacare.21.12.2191
- Colecchia A, Marasco G, Taddia M, Montrone L, Eusebi LH, Mandolesi D, et al. Liver and spleen stiffness and other noninvasive methods to assess portal hypertension in cirrhotic patients: a review of the literature. *Eur J Gastroenterol Hepatol* (2015) 27:992–1001. doi: 10.1097/MEG.0000000000000393
- Cecchetti C, D'Apice MR, Morini E, Novelli G, Pizzi C, Pagotto U, et al. Case report: an atypical form of familial partial lipodystrophy type 2 due to mutation in the

## Author contributions

CC, PD, EB and AG collected clinical data and wrote the manuscript. RT and RF collected dietary data and contributed in writing the manuscript; MD performed the genetical analysis and revised the manuscript. AG and UP revised the manuscript. AV contributed efficiently in adding necessary information for manuscript correction and revision. She performed abdominal ultrasound and liver elastography in the described case. All authors contributed to the article and approved the submitted version.

## Conflict of interest

The authors declare that the research was conducted in the absence of any commercial or financial relationships that could be construed as a potential conflict of interest.

## Publisher's note

All claims expressed in this article are solely those of the authors and do not necessarily represent those of their affiliated organizations, or those of the publisher, the editors and the reviewers. Any product that may be evaluated in this article, or claim that may be made by its manufacturer, is not guaranteed or endorsed by the publisher.



- rod domain of lamin A/C. *Front Endocrinol* (2021) 12:675096. doi: 10.3389/fendo.2021.675096
20. Cortés VA, Smalley SV, Goldenberg D, Lagos CF, Hodgson MI, Santos JL. Divergent metabolic phenotype between two sisters with congenital generalized lipodystrophy due to double *AGPAT2* homozygous mutations. a clinical, genetic and in silico study. *PLoS One* (2014) 9:e87173. doi: 10.1371/journal.pone.0087173
21. Costa S, Sampaio L, Berta Sousa A, Xing C, Agarwal AK, Garg A. Face-sparing congenital generalized lipodystrophy type 1 associated with nonclassical congenital adrenal hyperplasia. *J Clin Endocrinol Metab* (2022) 107:2433–8. doi: 10.1210/clinem/dgac406
22. Mann JP, Savage DB. What lipodystrophies teach us about the metabolic syndrome. *J Clin Invest* (2019) 129:4009–21. doi: 10.1172/JCI129190
23. Montenegro Junior RM, Lima GEdP, Fernandes VO, Montenegro APDR, Ponte CMM, Martins LV, et al. Leu124Serfs\*26, a novel *AGPAT2* mutation in congenital generalized lipodystrophy with early cardiovascular complications. *Diabetol Metab Syndr* (2020) 12:28. doi: 10.1186/s13098-020-00538-y
24. Maeda M, Maeda T, Ebihara K, Ihara K. The long-term management of congenital generalized lipodystrophy (Berardinelli-seip syndrome): the clinical manifestations of Japanese siblings for approximately 20 years. *Clin Pediatr Endocrinol* (2019) 28:139–45. doi: 10.1297/cpe.28.139
25. Oswiecimska J, Dawidziuk M, Gambin T, Ziora K, Marek M, Rzonca S, et al. A patient with berardinelli-seip syndrome, novel *AGPAT2* splice site mutation and concomitant development of non-diabetic polyneuropathy. *Jcrpe* (2019) 11:319–26. doi: 10.4274/jcrpe.galenos.2018.2018.0227
26. Joshi R, Sharma S. Berardinelli seip congenital lipodystrophy syndrome: 10 year follow-up. *Indian Pediatr* (2019) 56:877–8. doi: 10.1007/s13312-019-1617-0
27. Montenegro RM Jr., Montenegro APDR, Fernandes MIM, Moraes RR, Gouveia LMFB, Elias J Jr, et al. Triglyceride-induced diabetes mellitus in congenital generalized lipodystrophy. *J Pediatr Endocrinol Metab* (2002) 15. doi: 10.1515/JPEM.2002.15.4.441
28. Liu Y, Li D, Ding Y, Kang L, Jin Y, Song J. Further delineation of *AGPAT2* and *BSCL2* related congenital generalized lipodystrophy in young infants. *Eur J Med Genet* (2019) 62:103542. doi: 10.1016/j.ejmg.2018.09.009
29. Ren M, Shi J, Jia J, Guo Y, Ni X, Shi T. Genotype-phenotype correlations of berardinelli-seip congenital lipodystrophy and novel candidate genes prediction. *Orphanet J Rare Dis* (2020) 15:108. doi: 10.1186/s13023-020-01383-y
30. Lima JG, Nobrega LHC, Lima NN, dos Santos MCF, Silva PHD, Baracho MFP, et al. Causes of death in patients with berardinelli-seip congenital generalized lipodystrophy. *PLoS One* (2018) 13:e0199052. doi: 10.1371/journal.pone.0199052
31. Chevalier B, Lemaitre M, Leguier L, Mapihan KL, Douillard C, Jannin A, et al. Metreleptin treatment of non-HIV lipodystrophy syndromes. *La Presse Médicale* (2021) 50:104070. doi: 10.1016/j.lpm.2021.104070
32. Oral EA, Gorden P, Cochran E, Araújo-Vilar D, Savage DB, Long A, et al. Long-term effectiveness and safety of metreleptin in the treatment of patients with partial lipodystrophy. *Endocrine* (2019) 64:500–11. doi: 10.1007/s12020-019-01862-8
33. Cook K, Ali O, Akinci B, Foss de Freitas MC, Montenegro RM, Fernandes VO, et al. Effect of leptin therapy on survival in generalized and partial lipodystrophy: a matched cohort analysis. *J Clin Endocrinol Metab* (2021) 106:e2953–67. doi: 10.1210/clinem/dgab216
34. Cortés VA, Curtis DE, Sukumaran S, Shao X, Parameswara V, Rashid S, et al. Molecular mechanisms of hepatic steatosis and insulin resistance in the *AGPAT2*-deficient mouse model of congenital generalized lipodystrophy. *Cell Metab* (2009) 9:165–76. doi: 10.1016/j.cmet.2009.01.002
35. Papendieck L, Araujo MB. Clinical outcome in a series of pediatric patients with congenital generalized lipodystrophies treated with dietary therapy. *J Pediatr Endocrinol Metab* (2018) 31:77–83. doi: 10.1515/jpem-2017-0355
36. Kazlauskaitė R, Santomauro AT, Goldman J, Silver K, Snitker S, Beamer BA, et al. A case of congenital generalized lipodystrophy: metabolic effects of four dietary regimens. lack of association of CGL with polymorphism in the lamin A/C gene: letters to the editors. *Clin Endocrinol* (2001) 54:412–4. doi: 10.1046/j.1365-2265.2001.1216c.x
37. Dantas de Medeiros Rocha É, Dantas Leite L, de Fátima Paiva Baracho M, Goretti do Nascimento Santos M, de Araújo DM, Cavalcante França M, et al. Effect of diet intervention and oral zinc supplementation on metabolic control in berardinelli-seip syndrome. *Ann Nutr Metab* (2010) 57:9–17. doi: 10.1159/000313932