



Proximal sealing in the aortic arch for inner curve disease using the custom Relay scalloped and fenestrated stent graft

Simona Sica, MD,^{a,b} Giovanni Pratesi, MD,^{c,d} Giovanni Rossi, MD,^e Marco Ferraresi, MD,^f Luigi Lovato, MD,^g Pietro Volpe, MD,^h Gian Franco Fadda, MD,ⁱ Michelangelo Ferri, MD,^j Antonio Rizza, MD,^k Mario D'Oria, MD,^l Raimondo Micheli, MD,^m Yamume Tshomba, MD,^{a,b} and Giovanni Tinelli, MD, PhD,^{a,b} on behalf of the OSCAR (prOximal Sealing aortic ARch) Collaborative Study Group, Rome, Genoa, Lecco, Milan, Bologna, Reggio Calabria, Sassari, Turin, Pisa, Trieste, and Terni, Italy

ABSTRACT

Objective: This study aimed to analyze early and midterm results of custom-made proximal scallop and fenestrated stent grafts for thoracic endovascular aortic repair (TEVAR) with a proximal landing zone (PLZ) in the aortic arch.

Methods: All consecutive patients treated with the custom made proximal scalloped and fenestrated Relay stent grafts (Terumo Aortic Bolton Medical Inc.) in 10 Italian centers between January 2014 and December 2022 were included. The primary end points were technical success, incidence of intraoperative major adverse events, deployment accuracy, and rate of early neurological complications, endoleaks (ELs) and retrograde aortic dissection.

Results: During the study period, 49 patients received TEVAR with Relay custom-made endograft in Italy were enrolled. The median patient age was 70.1 years (interquartile range, 23-86 years) and 65.3% were male. The indication for treatment was atherosclerotic aneurysms in 59.2% of cases and penetrating aortic ulcer in 22.4%. The endograft configuration was proximal fenestration in 55.1% and scallop in 44.9%. The proximal landing zone was zone 0 in 25 cases (51%), zone 1 in 14 cases (28.6%), and zone 2 in 10 cases (20.4%). The supra-aortic debranching procedures were 38 (77.5%). Technical success was 97.9% (48/49) owing to one case (2.0%) of inaccurate deployment. Intraoperatively, one (2.0%) type Ia and one (2.0%) type III EL were detected. There were no cases of in-hospital mortality, major adverse events, or retrograde dissection. Three minor strokes (6.1%) (National Institutes of Health Stroke Scale score of ≤ 4) were observed. At a mean follow-up time of 36.3 ± 21.3 months the rate of types I to III ELs and reintervention was 4.1%, respectively. Four patients (8.2%) died during the follow-up period, one (2.1%) from abdominal aortic rupture and three (6.1%) from nonaortic causes.

Conclusions: Our early and midterm outcomes suggest that scalloped and fenestrated TEVAR may provide an acceptable alternative treatment option for aortic arch pathologies. Large-scale studies are needed to assess the long-term durability of this technique. (J Vasc Surg 2024;80:1317-25.)

Keywords: Aortic arch; TEVAR; Custom-made; Scallop; Fenestrated; Stent graft; Multicenter study

Thoracic endovascular aortic repair (TEVAR) is now considered the gold standard for the treatment of pathologies of the distal aortic arch and descending thoracic aorta.¹ However, the feasibility of TEVAR is

determined by several anatomic factors, in particular the availability of a proximal landing zone (PLZ) length of ≥ 2 cm according to the aortic arch type.² In case of inadequate PLZ, it is necessary to extend the coverage

From the Università Cattolica del Sacro Cuore,^a the Unit of Vascular Surgery, Fondazione Policlinico Universitario A. Gemelli - IRCCS,^b Rome; the Department of Integrated Surgical and Diagnostic Sciences, University of Genoa,^c the Clinic of Vascular and Endovascular Surgery, IRCCS Ospedale Policlinico San Martino,^d the Vascular Surgery Unit, Manzoni Hospital, Lecco^e; the School of Vascular Surgery, University of Milan, Milan^f; the IRCCS Azienda Ospedaliero-Universitaria di Bologna, Pediatric and Adult CardioThoracic and Vascular, Oncohematologic and Emergency Radiology Unit, Bologna^g; the Unit of Vascular and Endovascular Surgery, Grande Ospedale Metropolitano "Bianchi-Melacrino-Morelli", Reggio Calabria^h; the Unit of Vascular and Endovascular Surgery, "Cliniche San Pietro" Hospital, AOU Sassari, Sassariⁱ; the Vascular and Endovascular Surgery Unit, Mauriziano Umberto I Hospital, Turin^j; the Division of Cardiology and Cardiovascular Medicine, Fondazione Toscana "C. Monasterio", Pisa^k; the Division of Vascular and Endovascular Surgery, Cardiovascular Department, University Hospital of Trieste, Trieste^l; and the Unit of Vascular Surgery, Azienda Ospedaliera Santa Maria, Terni.^m

Additional material for this article may be found online at www.jvascsurg.org. Correspondence: Giovanni Tinelli, MD, PhD, Unit of Vascular Surgery, Fondazione Policlinico Universitario A. Gemelli - IRCCS, Università Cattolica del Sacro Cuore, Largo Agostino Gemelli, 8, 00168 Rome, Italy (e-mail: giovanni.tinelli@policlinicogemelli.it).

The editors and reviewers of this article have no relevant financial relationships to disclose per the JVS policy that requires reviewers to decline review of any manuscript for which they may have a conflict of interest.

0741-5214

Copyright © 2024 The Authors. Published by Elsevier Inc. on behalf of the Society for Vascular Surgery. This is an open access article under the CC BY license (<http://creativecommons.org/licenses/by/4.0/>).

<https://doi.org/10.1016/j.jvs.2024.07.086>

to the aortic arch in Ishimaru PLZs 0 to 2.¹ In the literature, it is reported that 38.8% to 59.5% of thoracic aortic diseases find a proximal sealing in zones 0, 1, and 2.³

During the previous decade, hybrid aortic repair combining TEVAR with surgical cervical debranching has been increasing.⁴ It allows for the proximal extension of the landing zone, with preservation of blood flow to the supra-aortic trunks (SATs), avoiding the need for aortic arch replacement and cardiopulmonary bypass.

Moreover, the recent development of arch endografts with specific delivery systems, fenestration, and inner branches has allowed the treatment of thoracic aortic disease with a total endovascular solution.¹ Several devices for endovascular treatment of the aortic arch are available, using both branched and fenestrated TEVAR. However, in these cases the rate of stroke remains a major concern owing to the devices manipulation in the arch and SATs, air emboli released from the delivery system, and coverage of the target vessels.⁵

In case of a short PLZ during TEVAR in patients unfit for open surgery, the custom-made stent grafts with a proximal scallop or fenestration for the origin of a supra-aortic vessel represent an effective strategy to increase the PLZ in the inner curvature.⁶⁻⁸

The aim of this study was to analyze the early and midterm results of custom-made proximal scallop and fenestrated stent grafts for TEVAR with PLZ in the aortic arch.

METHODS

Study design. This single-arm, nonrandomized, retrospective multicenter study included all consecutive patients treated with the custom made proximal scalloped and fenestrated Relay stent grafts (Terumo Aortic Bolton Medical Inc., Sunrise, FL) in 10 Italian centers (Supplementary Table, online only) between January 2014 and December 2022. The study was performed in accordance with the Institutional Ethics Committee rules, and individual consent for intervention and retrospective analysis was obtained from all patients. Study data were prospectively collected using REDCap electronic data capture tools.⁹ Institutional Review Board ID: 2992; International Clinical Trials: NCT05777460. The database included preoperative demographics, risk factors, anatomical features, procedural details, and follow-up outcomes (postoperative clinical events and imaging examinations).

Patient selection. The authors considered fenestrated and/or scallop grafts in cases of aortic pathologies along the inner curve of the arch distal to the origin of the brachiocephalic trunk and descending thoracic aorta requiring a PLZ into the aortic arch. A broad spectrum of aortic arch pathologies was treated, including degenerative aneurysmal disease, penetrating aortic ulcer, postdissection aneurysm, and type Ia endoleak (EL) on

ARTICLE HIGHLIGHTS

- **Type of Research:** Retrospective study of prospectively collected multicenter registry data
- **Key Findings:** In 49 patients undergoing endovascular thoracic aortic repair with custom scallop and fenestrated stent graft, the rate of in-hospital mortality, major stroke, and retrograde dissection was 0%. The indication for treatment was atherosclerotic aneurysms in 59.2% of cases. During a follow-up of 36 months, no patient died of stent graft-related causes and 8.1% required reintervention.
- **Take Home Message:** Thoracic endovascular aortic repair with a proximal landing zone in the aortic arch with custom-made proximal scallop and fenestrated stent grafts is feasible, and the results are acceptable.

previous TEVAR. All patients were considered at high risk for open repair based on their anatomy, age, and comorbidities. The treatment strategy was decided for each case after multidisciplinary discussion.

Evaluation of the preoperative computed tomography angiography (CTA) images was performed for all patients with a dedicated workstation. Each case was analyzed and planned by an experienced operator. The Terumo Aortic Custom Solutions planning center also assessed aortic anatomical characteristics and feasibilities.

In case of PLZ 1-2 with adequate sealing length (≥ 15 mm for arch type I-II and ≥ 20 mm for arch type III), the decision was for a scalloped device with the possible association of SATs debranching (scallop TEVAR in PLZ 2, scallop TEVAR and carotid-subclavian bypass in PLZ 1). In case of inadequate sealing length in zones 1 and 2, it was necessarily a more proximal TEVAR with a fenestration configuration requiring a PLZ length of ≥ 25 mm in zones 0 and 1.

Patients who presented with a shaggy aorta, significant atheroma and thrombus (ulcer-like thrombus, thrombus thickness > 5 mm, and mural thrombus occupying more than two-thirds of the circumference of the aortic diameter) in the aortic arch, were considered ineligible for endovascular repair because of the high cerebral embolic potential complication risk.¹⁰ In case of fenestration, patients with prior mechanical aortic valve replacement and PLZ length of < 15 mm distal to the coronaries were excluded. The maximum PLZ aortic diameter was 42 mm.

All patients receiving the custom-made proximal scalloped/fenestrated Relay stent graft at a participating center during the study period were included. Exclusion criteria were ineligibility for endovascular aortic repair and inability to provide consent.

Fig 1. Appearance of the device with customized scallop (A), fenestration (B), or a fenestration and a scallop (C).

Stent graft characteristics and procedural details.

Custom-made fenestrated or scallop stent grafts are manufactured using the standard stent graft platform Relay Plus (2014-2019) and Relay Pro (2019-2023) Terumo Aortic (Bolton Medical Inc). The device may feature a customized scallop, fenestration, or a fenestration and a scallop (Fig 1). Although there is no limitation for scallop length, the width can be 13 to 22 mm and cannot be more than the distance between the two apices. Fenestration width can be between 20 and 50 mm and can be tapered along the length of the graft.⁶ Fenestration position, shape, and dimensions can be customized on both the bare stent and nonbare stent configurations (scallop can only be bare stent). The stent graft diameter ranges from 22 to 48 mm. The delivery system consists of a precurved nitinol inner catheter and dual (inner and outer) 22F to 26F (Relay Plus) and 19F to 23F (Relay Pro) sheaths, with a proximal capture mechanism.

All procedures were performed under general anesthesia, with common femoral artery percutaneous or surgical access. Angiographic runs were performed through a pigtail catheter, introduced percutaneously through the contralateral femoral or left brachial access and placed into the arch. The stent graft delivery system was inserted up to the mid descending thoracic aorta where the secondary sheath was further advanced into the arch. During the fenestrated device deployment, the distal apex clasp is rotated 30° posteriorly to help with the alignment of the fenestration. Owing to the dual sheath system and spiral support strut, the stent graft has the characteristic to self-align to the outer curvature of the aortic arch. The marker of the scallop and fenestration were aligned to the targeted SAT

(Supplementary Fig, online only). Deployment was performed after angiogram control in anteroposterior and right anterior oblique projection, to confirm stable positioning of the markers. Prior to deployment, the systolic blood pressure was decreased to approximately 80 mm Hg to optimize deployment accuracy. The steps of stent graft deployment were followed according to manufacturer instructions, as already described.^{7,11,12} Completion angiography were performed in anteroposterior and right anterior oblique projection in all cases (Fig 2).

In case of scallop and big fenestration, stenting of SATs was not performed. All SATs not perfused with a scallop/fenestration were revascularized with a cervical debranching procedure before the concomitant TEVAR (carotid-subclavian or carotid-carotid subclavian) bypass or subclavian transposition. All operations were performed in a hybrid operating room with a fixed imaging system.

Follow-up protocols. Patients were observed at regular postoperative appointments. CTA was performed 1 month and 6 months postoperatively, and yearly thereafter.

End points and definitions. Outcomes are defined according to the current TEVAR reporting standards.¹³ The primary end points were technical success, intraoperative major adverse event (MAE) rate, deployment accuracy, and incidence of early neurological complications, ELs, and retrograde aortic dissection. Technical success was defined as successful deployment of the endovascular device at the intended location, with

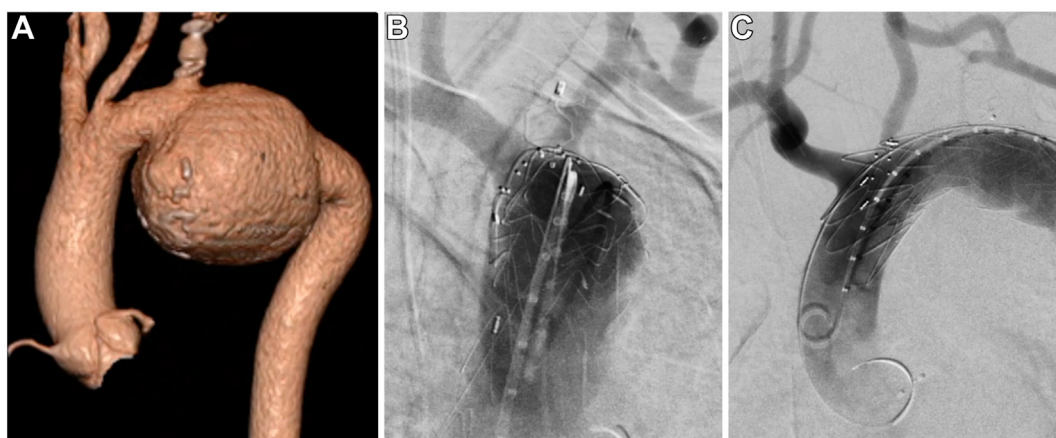

Fig 2. Preoperative three-dimensional volume rendering of post-traumatic chronic aortic isthmus pseudoaneurysm (A) treated with debranching and scallop thoracic endovascular aortic repair (TEVAR) in proximal landing zone (PLZ) 1 with final angiography showing the correct position of the stent graft and the patency of the supra-aortic trunks (SATs) without endoleaks (ELs) (B and C).

evidence of no type I or III ELs and patency of the graft and all SATs at the intraoperative digital subtraction angiography. Intraoperative MAEs is a composite end point including any intraoperative mortality, conversion to open surgery, or aortic rupture. Deployment accuracy was defined as a proximal distance to the intended implantation site of ≤ 5 mm. Neurological complications included ischemic stroke and transient ischemic attack, defined as any new neurological deficits lasting >24 or <24 hours, respectively. Stroke is defined using the National Institutes of Health Stroke Scale (NIHSS) score: minor (NIHSS score ≤ 4), moderate to severe (NIHSS score 5-20), or major (NIHSS score ≥ 21). Early events were defined as within the first 30 days or in hospital. The secondary end points were overall mortality, aortic-related mortality, aortic-related reintervention rate, ELs rate, and endograft-related complications at 30 days and during follow-up.

Statistical analysis. Continuous data are reported as the mean $\pm$ standard deviation, or, in the case of Gaussian distribution, as the median with interquartile range. Categorical data are reported as the number and its accompanying percentage of the whole. Data analysis was performed using STATA 15.1 (StataCorp, College Station, TX).

RESULTS

Study population. Between January 2014 and December 2022, 49 patients with different thoracic aortic diseases who underwent TEVAR with scallop or fenestrated Terumo Relay stent graft were included in the analysis. The mean patient age was 70.1 ± 11.8 years, with 32 male patients (65.3%). Comorbidities were cardiovascular risk factors, including hypertension (77.5%), dyslipidemia (63.2%), smoking (22.4%), and coronary

artery disease (18.4%). Twenty-one (42.8%) had undergone previous aortic surgery.

The indication for custom TEVAR was thoracic aortic aneurysm in 29 patients (59.2%) and penetrating aortic ulcer in 11 cases (22.4%). The type of arch was I in 23 patients (47%), II in 18 patients (36.7%), and III in 8 cases (16.3%). The baseline characteristics and aortic pathology of the patients are reported in [Table I](#).

Procedural details. All procedural details and intraoperative results are described in [Table II](#). The endograft configuration was proximal scallop in 22 cases (44.9%), and fenestration in 27 cases (55.1%). One case of proximal scallop for the left common carotid artery included a small fenestration for the left subclavian artery with PLZ 1 without any SAT debranching. Proximal deployment was zone 0 in 25 cases (51.0%), zone 1 in 14 cases (28.6%), and zone 2 in 10 cases (20.4%). Twenty-five cases (92.6%) of proximal fenestration were in zone 0 and two cases (7.4%) in zone 1. Twelve cases (54.5%) of proximal scallop were in zone 1 and 10 (45.5%) in zone 2. Associated SAT debranching procedure was performed in 38 cases (77.5%). Left brachial access was used in 39 cases (79.6%).

The systolic pressure during proximal graft release was <60 mm Hg in 15 patients (30.6%). The cardiac pacing was used in 26 cases (53.1%), in all PLZ 0 and one PLZ 1. No hemodynamic pressure control was used in five cases (10.25%) of PLZ 2.

The technical success rate was 97.9%, with one case of inaccurate PLZ 0 deployment of a fenestrated stent graft, requiring left common carotid artery stenting owing to the partial coverage of the left carotid artery ostium. The proximal deployment accuracy rate was 97.9%. Two other cases required an intraoperative adjunctive procedure, consisting of deployment of an adjunctive distal graft for a type IB EL in one case and deployment of a balloon-expandable stent graft (BeGraft Bentley,

Table I. Baseline characteristics and indication for treatment (n = 49)

	Number or mean $\pm$ standard deviation	Percent or range
Baseline characteristics		
Male gender	32	65.3
Age, years	70.1 $\pm$ 11.8	range 23-86
Smoking	11	22.4
Hypertension	38	77.5
Diabetes mellitus	8	16.3
Dyslipidemia	31	63.2
CKD	6	12.2
Stage 1-3a (eGFR >44)	3	6.1
Stage 3b-4 (eGFR 15-44)	3	6.1
Stage 5 (eGFR <15)	0	0
COPD	10	20.4
Cerebral vessels disease	3	6.1
AMI	9	18.4
Previous CABG	1	2.0
Previous PCI	8	16.3
ASA score		
ASA II	12	24.5
ASA III	31	63.2
ASA IV	6	12.2
Previous aortic surgery	21	42.8
Open	16	32.6
Endovascular	5	10.2
Antiplatelet therapy	34	69.4
Anticoagulation therapy	5	10.2
Aortic pathology		
Thoracic aortic aneurysm	29	59.2
PAU	11	22.4
Aortic dissection	3	6.1
Relining of previous TEVAR	3	6.1
Pseudoaneurysm	2	4.1
Brachiocephalic trunk dissecting aneurysm	1	2.0

AMI, Acute myocardial infarction; ASA score, American Society of Anesthesiologists score; CABG, coronary aortic bypass graft; CKD, chronic kidney disease; COPD, chronic obstructive pulmonary disease; eGFR, estimated glomerular filtration rate calculated CKD-EPI Creatinine Equation (2009) and measured in ml/min/1.73 m²; PAU, penetrating aortic ulcer; PCI, percutaneous coronary intervention; TEVAR, thoracic endovascular aortic repair.

Bentley Innomed GmbH, Hechingen, Germany) in left subclavian artery fenestration for a type III EL in one case. Intraoperatively, were detected one type Ia (2.0%)

and two type Ib (4.1%) ELs. Proximal ballooning in the case of type Ia EL was performed. There were no intraoperative MAEs, including stroke and deaths.

Early outcomes. Three cerebrovascular complications (6.1%) were registered: all cases were embolic minor strokes, in two cases of fenestrated PLZ 0 and one case of a scallop zone 2 procedure. In these cases, complete resolution of the symptoms was observed. No cases of spinal cord ischemia occurred. There were two (4.1%) access-related complications of wound dehiscence in two patients with cutdown femoral access owing to lymphatic leaks. There were no cases of in-hospital mortality or retrograde dissection.

At the 1-month CTA, there was evidence of one case (2.0%) of type Ia ELs after zone 2 scallop TEVAR treated after 3 months with carotid-subclavian bypass and proximal relining in PLZ 1. The intraoperatively treated type III EL was present also at the first CTA, the patient refused any treatment and was followed in the time with no evidence of sac increase. Another type III EL was detected, and early reintervention was performed with the positioning of balloon expandable stent graft (BeGraft Bentley, Bentley Innomed GmbH, Hechingen, Germany) in the left common carotid artery. The two cases of type II intraoperative ELs were confirmed at the first postoperative CTA with stability of the aneurysm sac. Early results are summarized in [Table III](#).

Midterm outcomes and overall follow-up. The mean follow-up time was 36.3 $\pm$ 21.3 months (range, 2-58 months). One type Ia EL (4.2%) requiring reintervention after 3 months from the procedure was observed. Four type II (8.2%) and one type III (2.1%) ELs were noted in late CTAs without sac growth and were followed in the time. The patency rate of supra-aortic debranching bypasses was 97.4% (37/38), with one case (2.1%) of carotid-subclavian asymptomatic occlusion observed during follow-up. Two reinterventions (4.1%) were performed: one case of proximal relining for a type Ia EL after left subclavian artery scalloped TEVAR and one case of acute left upper limb ischemia (brachial embolization with patent carotid-subclavian graft). Four patients (8.2%) died during the follow-up period, all for nonaortic reasons except for one case (2.1%) of abdominal aorta rupture. Estimated freedom from death and reintervention was 95.6% $\pm$ 3% and 96.6% $\pm$ 3% at postoperative at 1 year, 95.6% $\pm$ 3% and 92.2% $\pm$ 5% at 2 years, and 88.2% $\pm$ 2% and 87.8% $\pm$ 6% at 5 years, respectively ([Fig 3](#)).

DISCUSSION

The use of proximal scallop or fenestration for TEVAR represents a valid solution for aortic pathologies of the descending thoracic aortic diseases in zone 3 and for lesions of the aortic arch located at the inner curve. In patients with inadequate proximal seal zones, this

Table II. Procedural details and intraoperative results (n = 49)

	Number	Percent
Procedural details		
Endograft configuration		
Proximal scallop	22	44.9
Proximal fenestration	27	55.1
Ishimaru PLZ		
Zone 0	25	51.0
Zone 1	14	28.6
Zone 2	10	20.4
Supra-aortic debranching		
Carotid-subclavian bypass	33	67.3
Carotid-carotid-subclavian bypass	3	6.1
Carotid-subclavian transposition	2	4.1
Left subclavian artery plug	36	73.4
Type of anesthesia		
General	46	93.9
Local	3	6.1
Femoral access approach		
Cut-down	29	59.2
Percutaneous	20	40.8
Systolic pressure during proximal graft release		
100-80 mm Hg	15	30.6
79-60 mm Hg	19	38.8
<60 mm Hg	15	30.6
Hemodynamic adjuncts during proximal deployment		
None	5	10.2
Pharmacological hypotension	18	36.7
Rapid cardiac pacing	26	53.1
Operating time, minutes	215.1 ± 140.9	33-660
Intraoperative results		
Technical success	48	97.9
Access failure	0	0
Deployment failure	0	0
Deployment accuracy in proximal target landing zone	48	97.9
Intraoperative EL		
Type Ia	1	2.0
Type Ib	2	4.1
Type II	2	4.1
Type III	1	2.0
Intraoperative adjunctive graft-related procedures		
MAEs	0	0
Intraoperative stroke	0	0
Intraoperative death	0	0

EL, Endoleak; MAE, major adverse event; PLZ, proximal landing zone.

approach is a feasible alternative to extra-anatomic debranching such as carotid-subclavian bypass, and allows to gain a PLZ in the inner curve, while preserving the patency of the SATs on the outer curvature with possible less invasive maneuvers. Most of the lesions in our patients and in the published series¹⁴ were aneurysms and penetrating aortic ulcers (81.6%) located along the inner curve of the arch, where the device showed the major applicability. Moreover, fenestrated devices were more frequently used in the proximal arch (92.6% in zone 0) compared with scalloped devices that were typically used for distal arch disease (54.5% in zone 1 and 45.45% in zone 2).

In TEVAR in the aortic arch, different anatomical challenges are posed by the aortic angulation and nonuniform caliber, the pulsatility of the ascending aorta and aortic arch, and the location and variation of the supra-aortic branch vessels.¹⁵ Endovascular solutions for TEVAR in PLZs 0 to 2 are expanding rapidly. A recent review and meta-analysis on 571 patients requiring elective endovascular aortic treatment with a PLZ in the aortic arch showed that fenestrated and branched TEVAR are the most common used technique (38.4% and 54.1% cases, respectively).¹⁶ In this review, 47 cases of scalloped graft and only 5 cases of fenestrated Terumo Relay stent graft are reported.^{6,8} To our knowledge, the current paper, including a total of 49 patients (27 fenestration and 22 scallop), is the largest series in the literature on this graft outcomes.

In the endovascular treatment of the aortic arch, precise deployment of devices is crucial for the correct alignment of fenestration or scallop with supra-aortic branches. In our experience, technical success was 97.9%, with only one case of inaccurate PLZ 0 deployment of a fenestrated stent graft. The Terumo platform ensures self-alignment of the device on the natural curvature of the aortic arch thanks to a precurved internal introducer with a nitinol core. Additionally, it allows for preloading of the prosthesis with a specific offset in case of supra-aortic branches with an ostium angled >15° from 12 o'clock.

Minimizing the need for manipulation of the device once it is delivered into position is a key factor to decrease the potential risk of embolization. Avoiding the need to manipulate the SATs limits the risk of stroke compared to the more invasive branched device. The total rate of major or disabling strokes reported in the literature is 6.2% for fenestrated and branched TEVAR.¹⁶ However, cerebrovascular events remain an open issue for the branched devices, with high perioperative rates of stroke ranging from 5% to 25%.¹⁷⁻²⁰ Isernia et al²¹ reported rates of 1.31% for major stroke and 3.9% for cerebrovascular event after fenestrated Najuta endograft implantation. In a large series of Cook fenestrated stent

Table III. Early outcomes (n = 49)

Early results	Number or mean $\pm$ standard deviation	Percent or range
Cerebrovascular complications	3	6.1
Major stroke	0	0
Minor stroke	3	6.1
SCI	0	0
AMI	0	0
Acute renal failure	0	0
ARI	1	2.0
Access-related complications	2	4.1
EL		
Type Ia	1	2.0
Type Ib	1	2.0
Type II	2	4.1
Type III	2	4.1
Retrograde dissection	0	0
Early reintervention	1	2.1
In-hospital mortality	0	0
30-day mortality	0	0
Mean hospitalization time, days	12.2 $\pm$ 10.2	3-53
Mean ICU stay, days	2.4 $\pm$ 1.7	1-8
AMI, Acute myocardial infarction; ARI, acute respiratory infection; EL, endoleak; ICU, intensive care unit; SCI, spinal cord ischemia.		

grafts for treatment of diseases involving the aortic arch, Tsilimparis et al²² found that the technique was feasible, with a high technical success rate. However, rates of stroke in the perioperative period amounted to 9%.²² Our series demonstrates excellent safety, with no cases of major strokes and a 6.1% rate of minor strokes with three neurological events occurring in two cases of

fenestrated PLZ 0 and one case of scallop zone 2 procedure. These findings would in fact indicate that more proximal TEVAR interventions, which are potentially associated with more complex instrumentation within the aortic arch, may bear an increased risk for neurological complications. The technical features of the Terumo Relay that contribute to reducing the risk of stroke include the presence of a dual introducer system. The external introducer, which is more rigid, is not advanced into the arch, preventing the release of air bubbles during deployment. Meanwhile, the internal introducer, coated with Dacron and less rigid, is advanced into the arch, ensuring minimal trauma to the aortic wall.

One of the advantages of the fenestrated and scalloped endografts is to minimize the surgical insult and the complications of debranching procedures required to perfuse the SATs. Total arch debranching is described as an important independent predictor of 30-day mortality (odds ratio, 9.6; 95% confidence interval, 1.54-59.90; $P = .015$).²³ The major complication directly related to the carotid-carotid-subclavian bypass includes the transient unilateral recurrent laryngeal nerve deficit (7.7%).¹² Carotid-subclavian bypass seemed to be safe, with a reported 4.3% stroke incidence and 98.1% primary patency rate at 15 months follow-up. However, 11.4% rates of local bleeding, 10.4% rates of reinterventions, and 9.5% rates local peripheral neurological damage postoperatively are reported.^{24,25} According to Madenci et al,²⁶ analyzing the largest series on cervical debranching procedures on 918 patients, the incidence of major stroke and mortality was 3.3% and 3.5%, respectively. In our experience, there were no complications related to the debranching procedure and 97.4% patency rate at 36 months follow-up with only one case of asymptomatic carotid-subclavian bypass occlusion.

Type Ia EL is a possible complication of TEVAR and is due to an inadequate seal at the proximal end of the endograft.²⁷ The mean reported incidence of type Ia EL after fenestrated TEVAR is 5% (range, 0%-21.4%).²⁸ Spath

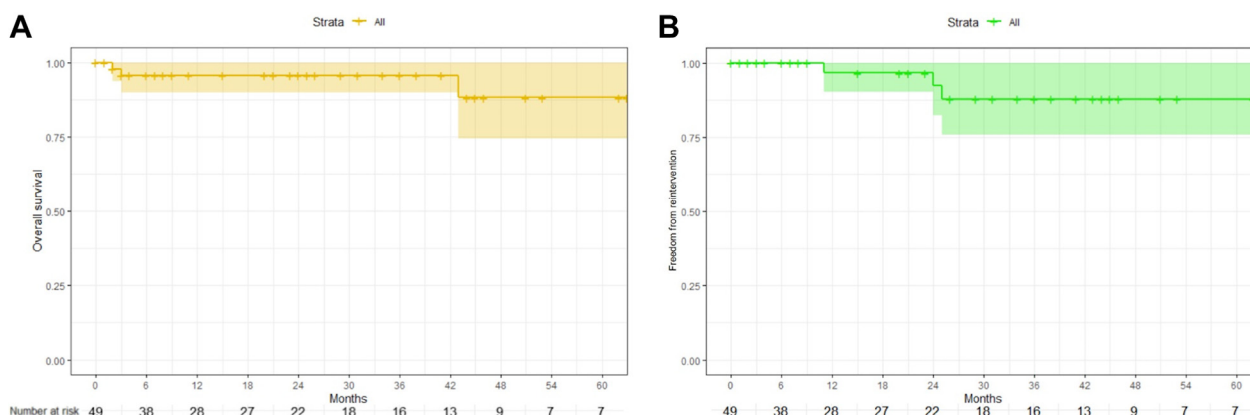

Fig 3. Kaplan-Meier curves for freedom from death (A) and reintervention (B).

et al¹⁶ compared fenestrated with branched TEVAR showed a significant higher rate of type I e III ELs in fenestrated endografts (9.8% vs 2.6%; $P = .034$). Isernia et al²¹ reported 2.6% rate of type I EL after TEVAR with the fenestrated Najuta device. Our results are in line with the current literature, with 2.0% rate of type Ia ELs after scallop TEVAR in zone 2.

The implementation of endovascular approaches, associated or not with partial debranching, might be useful in avoiding arch manipulations and thereby decreasing the risk of perioperative MAEs, especially in patients requiring stent graft landing in zone 0.²³ Reported data suggest that the complications of arch interventions are most likely related to wire manipulation of the arch and the curvature of the landing zone, which are pertinent to disease extension into the proximal arch.²⁹ On the other hand, lesions involving the proximal descending aorta are associated with lower EL occurrence compared with the distal aorta (11.1% vs 51.9%; $P < .001$).³⁰ Even if a strict correlation cannot be demonstrated, our paper showed that neurological complications were more common in fenestrated zone 0 procedures because of the more proximal arch extent of the device, whereas type Ia ELs were more common in scallop zone 2 procedures, probably for the inadequate proximal sealing.

Study limitations. This study has some limitations. First, although it is one of the largest series regarding fenestrated and scalloped procedure with the Terumo device, the sample size is too small for drawing strong conclusions. In addition, the accuracy of our findings might be affected by the multicenter design of the study although this may also increase the generalizability. Last, all outcomes were self-reported by participating institutions and core laboratory adjudication of imaging data was not available.

CONCLUSIONS

Our early and midterm outcomes suggest that scalloped and fenestrated TEVAR may provide an acceptable alternative treatment option for aortic arch pathologies. Further studies, in particular long-term outcome data, are needed to establish the advantages and durability of custom-made scalloped and fenestrated thoracic endografts.

AUTHOR CONTRIBUTIONS

Conception and design: SS, GP, GR, MF, LL, PV, GF, MF, AR, MO, RM, YT, GT

Analysis and interpretation: SS, MF

Data collection: SS, GP, GR, MF, LL, PV, GF, MF, AR, MO, RM, YT, GT

Writing the article: SS, MF

Critical revision of the article: SS, GP, GR, MF, LL, PV, GF, MF, AR, MO, RM, YT, GT

Final approval of the article: SS, GP, GR, MF, LL, PV, GF, MF, AR, MO, RM, YT, GT

Statistical analysis: SS, MF

Obtained funding: Not applicable

Overall responsibility: GT

DISCLOSURES

None.

REFERENCES

1. Czerny M, Schmidli J, Adler S, et al. Editor's choice - Current options and recommendations for the treatment of thoracic aortic pathologies involving the aortic arch: an expert consensus document of the European Association for Cardio-thoracic Surgery (EACTS) & the European Society for Vascular surgery (ESVS). *Eur J Vasc Endovasc Surg*. 2019;57:165–198.
2. Piazza M, Squizzato F, Xodo A, et al. Determination of optimal and safest proximal sealing length during thoracic endovascular aortic repair. *Eur J Vasc Endovasc Surg*. 2021;62:423–430.
3. Zipfel B, Zaefferer P, Rimbau V, et al. Worldwide results from the RESTORE II on elective endografting of thoracic aneurysms and dissections. *J Vasc Surg*. 2016;63:1466–1475.
4. Bellamkonda KS, Yousef S, Nassiri N, et al. Trends and outcomes of thoracic endovascular aortic repair with open concomitant cervical debranching. *J Vasc Surg*. 2021;73:1205–1212.e3.
5. Maurel B, Mastracci TM, Spear R, et al. Branched and fenestrated options to treat aortic arch aneurysms. *J Cardiovasc Surg*. 2016;57:686–697.
6. Fernández-Alonso L, Fernández Alonso S, Martínez Aguilar E, et al. Fenestrated and scalloped endovascular grafts in zone 0 and zone 1 for aortic arch disease. *Ann Vasc Surg*. 2020;69:360–365.
7. Ben Ali, El Batti S, Sapoval M, et al. Proximal scallop in thoracic endovascular aortic aneurysm repair to overcome neck issues in the arch. *Eur J Vasc Endovasc Surg*. 2016;51:343–349.
8. Hanna L, Abdullah A, Kashef E, et al. Four-year results of the Bolton relay proximal scallop endograft in the management of thoracic and thoracoabdominal aortic pathology with unfavorable proximal landing zone. *J Vasc Surg*. 2021;74:1447–1455.
9. Harris PA, Taylor R, Minor BL, et al. The REDCap consortium: building an international community of software platform partners. *J Biomed Inform*. 2019;95:103208.
10. Maeda K, Ohki T, Kanaoka Y, Shukuzawa K, Baba T, Momose M. A Novel shaggy aorta scoring system to predict embolic complications following thoracic endovascular aneurysm repair. *Eur J Vasc Endovasc Surg*. 2020;60:57–66.
11. Alsafi A, Bicknell CD, Rudarakanchana N, et al. Endovascular treatment of thoracic aortic aneurysms with a short proximal landing zone using scalloped endografts. *J Vasc Surg*. 2014;60:1499–1506.
12. Kashef E, Aldin Z, Jenkins MP, et al. Scalloped thoracic stent-graft for treatment of aortic arch aneurysms with unfavourable landing zones. *Cardiovasc Intervent Radiol*. 2011;34:845–851.
13. Fillinger MF, Greenberg RK, McKinsey JF, Chaikof EL, Society FVSAHCOTEVARRS. Reporting standards for thoracic endovascular aortic repair (TEVAR). *J Vasc Surg*. 2010;52:1022–1033, 1033.e15.
14. Fernández-Alonso L, Fernández Alonso S, Martínez Aguilar E, et al. Endovascular treatment of aortic arch lesions using scalloped endografts. *Vasc Endovascular Surg*. 2018;52:22–26.
15. Rohlfes F, Grandi A, Panuccio G, Detter C, von Kodolitsch Y, Kölbel T. Endovascular options for the ascending aorta and aortic arch: a scoping review. *Ann Vasc Surg*. 2023;94:102–118.
16. Spath P, Campana F, Tsilimparis N, et al. Outcomes of fenestrated and branched endografts for partial and total endovascular repair of the aortic arch - a systematic review and meta-analysis. *Eur J Vasc Endovasc Surg*. 2024;67:106–116.
17. Ferrer C, Cao P, Coscarella C, et al. Italian Registry of doUble inner branch stent graft for arch PatHology (the TRIUmPH Registry). *J Vasc Surg*. 2019;70:672–682.e1.
18. Tenorio ER, Oderich GS, Kölbel T, et al. Multicenter global early feasibility study to evaluate total endovascular arch repair using three-vessel inner branch stent-grafts for aneurysms and dissections. *J Vasc Surg*. 2021;74:1055–1065.e4.

19. Spear R, Haulon S, Ohki T, et al. Editor's choice - Subsequent results for arch aneurysm repair with inner branched endografts. *Eur J Vasc Endovasc Surg.* 2016;51:380–385.
20. Tsilimparis N, Debus ES, von Kodolitsch Y, et al. Branched versus fenestrated endografts for endovascular repair of aortic arch lesions. *J Vasc Surg.* 2016;64:592–599.
21. Isernia G, Simonte G, Orrico M, et al. Preliminary results from an Italian National Registry on the outcomes of the Najuta fenestrated aortic arch endograft. *J Vasc Surg.* 2023;77:1330–1338.e2.
22. Tsilimparis N, Law Y, Rohlfes F, Spanos K, Debus ES, Kölbel T. Fenestrated endovascular repair for diseases involving the aortic arch. *J Vasc Surg.* 2020;71:1464–1471.
23. De Rango P, Cao P, Ferrer C, et al. Aortic arch debranching and thoracic endovascular repair. *J Vasc Surg.* 2014;59:107–114.
24. Konstantinou N, Debus ES, Vermeulen CFW, et al. Cervical debranching in the endovascular era: a single Centre experience. *Eur J Vasc Endovasc Surg.* 2019;58:34–40.
25. D'Oria M, Kärkkäinen JM, Tenorio ER, et al. Perioperative outcomes of carotid-subclavian bypass or transposition versus endovascular techniques for left subclavian artery revascularization during non-traumatic zone 2 thoracic endovascular aortic repair in the Vascular Quality Initiative. *Ann Vasc Surg.* 2020 Nov;69:17–26.
26. Madenci AL, Ozaki CK, Belkin M, McPhee JT. Carotid-subclavian bypass and subclavian-carotid transposition in the thoracic endovascular aortic repair era. *J Vasc Surg.* 2013;57:1275–1282.e2.
27. Millen AM, Osman K, Antoniou GA, McWilliams RG, Brennan JA, Fisher RK. Outcomes of persistent intraoperative type Ia endoleak after standard endovascular aneurysm repair. *J Vasc Surg.* 2015;61:1185–1191.
28. Scurto L, Peluso N, Pascucci F, et al. Type 1A endoleak after TEVAR in the aortic arch: a review of the literature. *J Pers Med.* 2022;12:1279.
29. Murphy EH, Stanley GA, Ilves M, et al. Thoracic endovascular repair (TEVAR) in the management of aortic arch pathology. *Ann Vasc Surg.* 2012;26:55–66.
30. Piffaretti G, Mariscalco G, Lomazzi C, et al. Predictive factors for endoleaks after thoracic aortic aneurysm endograft repair. *J Thorac Cardiovasc Surg.* 2009;138:880–885.

Submitted Apr 7, 2024; accepted Jul 21, 2024.

Additional material for this article may be found online at www.jvascsurg.org.

OSCAR (prOximal Sealing aortiC ARch) Collaborative Study Group

Antonino Alberti, MD (Unit of Vascular and Endovascular Surgery, Grande Ospedale Metropolitano "Bianchi-Melacrino-Morelli", Reggio Calabria, Italy); Francesco Buia, MD (IRCCS Azienda Ospedaliero-Universitaria di Bologna, Pediatric and Adult CardioThoracic and Vascular, Oncohematologic and Emergency Radiology Unit, Italy); Luca Di Marco, MD (IRCCS Azienda Ospedaliero-Universitaria di Bologna, Pediatric and Adult CardioThoracic and Vascular, Oncohematologic

and Emergency Radiology Unit, Italy); Mafalda Massara, MD (Unit of Vascular and Endovascular Surgery, Grande Ospedale Metropolitano "Bianchi-Melacrino-Morelli", Reggio Calabria, Italy); Paolo Bonanno, MD (Unit of Vascular Surgery, Azienda Ospedaliera Santa Maria, Terni, Italy); Sandro Lepidi, MD, FEBVS (Division of Vascular and Endovascular Surgery, Cardiovascular Department, University Hospital of Trieste, Trieste, Italy); Sergio Berti, MD (Division of Cardiology and Cardiovascular Medicine, Fondazione Toscana "G. Monasterio", Pisa, Italy).

Supplementary Table (online only). Participating centers with number of performed cases

Center	No. of cases
Fondazione Policlinico Universitario A. Gemelli IRCCS (Rome)	8
San Martino Hospital (Genova)	8
Manzoni Hospital (Lecco)	7
S. Orsola Malpighi Hospital (Bologna)	7
Bianchi Melacrino Morelli Hospital (Reggio Calabria)	6
Ospedale San Francesco (Nuoro)	5
Mauriziano Umberto Hospital (Turin)	4
Fondazione Toscana G. Monasterio (Massa)	2
University Hospital of Trieste (Trieste)	1
Santa Maria Hospital (Terni)	1



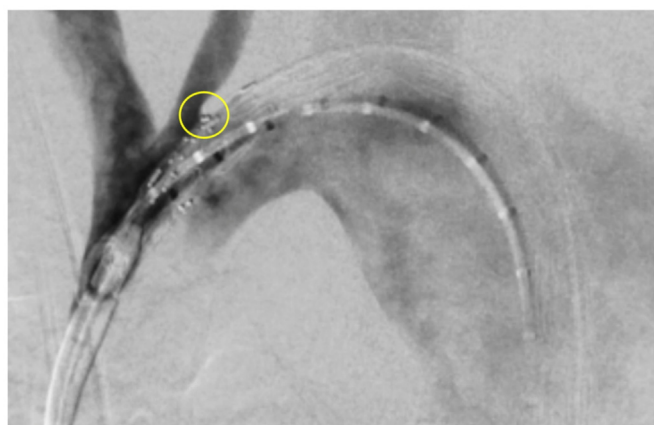

Supplementary Fig (online only). Alignment of the scallop marker at the end of the left common carotid artery before stent graft deployment.